

Available online at http://www.journalcra.com

International Journal of Current Research Vol. 5, Issue, 10, pp. 3248-3250, October, 2013 INTERNATIONAL JOURNAL OF CURRENT RESEARCH

RESEARCH ARTICLE

HISTOPATHOLOGY OF KIDNEY OF THE FRESHWATER FISH Mystus vittatus EXPOSED TO CADMIUM

¹Manikandan, S. R., ¹Sukumaran, M., ²Nathiya, N. and ^{*2}Muthukumaravel, K.

¹Department of Zoology, Rajah Serfoji Government College, Thanjavur 613 005, Tamilnadu ²Department of Zoology, Khadir Mohideen College, Adirampattinam - 614 701, Tamilnadu

ABSTRACT

ARTICLE INFO

Article History: Received 18th August, 2013 Received in revised form 12th September, 2013 Accepted 29th September, 2013 Published online 23rd October, 2013

Mystus vittatus was exposed (10% sublethal concentration of 96 hr LC_{50}) for a period of 10, 20 and 30 days under laboratory conditions. The kidney of the treated fishes were examined under microscope and noticed significant changes such as enlargement renal tubules hyperplasia, vaculation of the epithelial cells of renal tubules, necrosis and shrinkage of glomeruli. Results suggests that a comparatively low concentration cadmium is enough to elicit pathological changes in *Mystus vittatus*.

Key words:

Mystus vittatus cadmium toxicity, Histopathology.

Copyright © Manikandan et al., This is an open access article distributed under the Creative Commons Attribution License, which permits unrestricted use, distribution, and reproduction in any medium, provided the original work is properly cited.

INTRODUCTION

Industrialization, intensification of agriculture and rapid growth of human population have led to the increased discharge of pollutants which are harmful to the above biotopes. Four principal categories of pollutants which jeopardize the marine environmental resources are viz., petroleum hydrocarbons, pesticides and heavy metals. Among these, heavy metals are most dangerous because of their stability in the biological system. Metallic contamination in a stream may constitute a danger to public health if the water is to be used subsequently for drinking and other purposes. Increasing concern has been voiced in recent years on the effects of the different heavy metals on the freshwater ecosystems by surface run of either from rain or other sources

Cadmium (Cd) is one of the most toxic heavy metals (Jones, 1964; Hellwell, 1989). It tends to accumulate in fish tissues showing particular affinity to kidney (Bentley, 1991; Kock *et al.*, 1996; Dallinger *et al.*, 1997) and causes various physiological disturbances (Jezierska and Witeska, 2001). The presence of Cd in natural waters is largely due to use of chemical fertilizers in agriculture. Super phosphate is an important fertilizer used at the time of plantation of paddy seedlings. It was estimated to contain 3 mg Cd in 1 kg of super phosphate (Pillai, 1985). The present communication records the renal lesions induced by sublethal exposure of Cd in a freshwater fish *Mystus vittatus*.

MATERIALS AND METHODS

Fish Mystus vittatus weighing approximately 10 g were collected from ponds in around Thanjavur. They were maintained in the laboratory for 15 days in large cement tanks of 250 L capacity. The water was renewed every 24 hrs. During the period of experiment the fishes were not feed. Stock solution of cadmium was prepared by diluting cadmium sulphate and the toxicity tests were conducted following the methods of Finney (1964). Based on the acute toxicity studies the LC₅₀ value for the test fish was found to be 2.5 mg/l. For histological studies Mystus vittatus were reared in sublethal concentration (10% of 96 hr LC_{50}) for a period of 10, 20 and 30 days.For histological studies the kidney was surgically removed and fixed in Bouin's solution for about 24 hrs. After tissues were washed thoroughly in running tap water dehydrated in ascending series of alcohol, cleared in xylene and embedded in paraffin wax at 6°C. Sections were cut at 6µ and stained with haematoxylin and eosin and mounted in DPX.

RESULTS AND DISCUSSION

Kidney of control fish had a normal size and structure of renal tubules, glomerulus and epithelial cells (Fig.1). The histological abnormalities in kidney of *Mystus vittatus* were time dependent. The kidney of fish treated with Cd in 10 days exposure enlargement of renal tubules and hyperplasia were observed (Fig.2). In 20 days treated fish, vacuolation of epithelial cells of renal tubules and karyolysis were noticed (Fig.3).

^{*}Corresponding author: Muthukumaravel, K.

Department of Zoology, Khadir Mohideen College, Adirampattinam - 614 701.

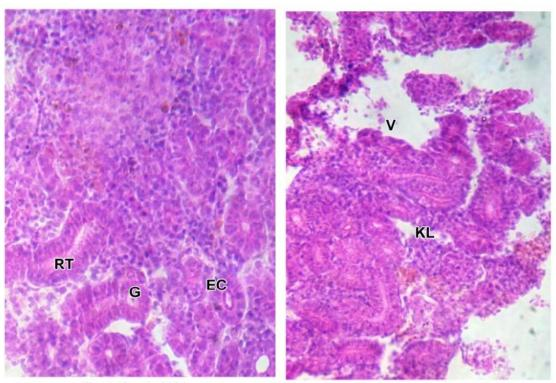

Fig. 1. Control kidney G - Glomeruli, RT - Renal tubules EC - Epithelial Cells

Fig. 2. 10 days treated kidney KL - Karyolysis, V-Vacuolization

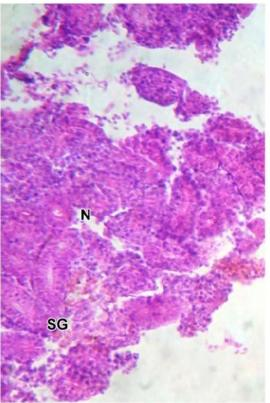

Fig.3. 20 days treated kidney N - Necrois SG - Shrinkage of glomeruli

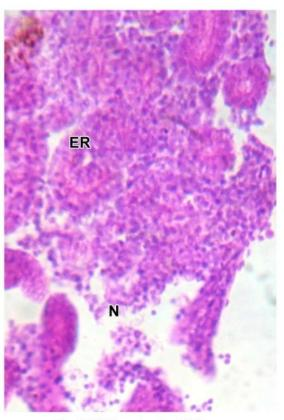

Fig.4. 30 days treated kidney N - Necrois ER - Enlargement of renal tubule

In fish treated upto 30 days the changes observed in the kidney were marked necrosis and shrinkage in glomeruli (Fig.4). Kidney of fishes receives much the largest proportion of post branchial blood and therefore renal lesions might be expected to be good indicators of environmental pollution (Juan et al., 2003) Pandey et al. (1997) reported cytolysis of epithelial cells of renal tubules, hypertrophy and necrosis of renal cells of the kidney of Liza parsia on exposure to lead. Tilak et al. (2005) reported the histopathological changes in kidney lead to cloudy swelling in renal tubules, severe necrosis and cellular hypertrophy in Cirrhinus mrigala acutely exposed to chlorpyrifos. The deformation of renal tubules was observed by Athikesavan et al. (2006) on Hypophthalmichthys molitrix chronically exposed to nickel. Thus even a low sublethal concentration of cadmium may result in severe histological disturbances in fishes.

Acknowledgments

The authors are thankful to the Principal and HOD of Zoology, Rajah Serfoji Government College, Thanjavur for providing necessary laboratory facilities.

REFERENCES

- Athikesavan, S., Vincent, S., Ambrose, T. and Velmurugan, B., 2006. Nickel induced histopathological changes in the different tissues of fresh water fish *Hypophthalmichthys molitrix* (Valenciennes). J. Environ. Biol. 27 (2): 391-395.
- Bentley, P.J., 1991. Accumulation of cadmium by channel cat fish (*Ictalurus punctatus*): influx from environmental solutions. *Comp. Biochem. Physiol.* 99: 527-529.

- Dallinger, R., Egg, M., Kock, G. and Hofer, R., 1997. The role of metallothioneine in cadmium accumulation of Artic Char (*Salvelinus alpinus*) from Alpine lakes. *Aquat. Toxicol.* 38: 47-66.
- Finney, D.J., 1964. Probit analysis. Cambridge University Press, Cambridge, London, P: 333.
- Hellwell, J. M., 1989. Biological indicators of fresh water pollution and environment management. *Elsevier Applied Science Publishers*, London, P.546.
- Jezierska, B. and Witeska, M., 2001. Metal toxicity to fish. Wydawnictwo Akademii Podlaskiej, Siedlce, P. 318.
- Jones, J.R. E., 1964. Fish and River Pollution. London Butterworths, P. 203.
- Juan, B., Ortiz, M., Luisa Gonzalez De Canales and Carmen Sarasquete, 2003. Histopathological changes induced lindane in various organs of fishes. *Sci. Mar.*67 (1): 53-61.
- Kock, G., Triendl, M. and Hofer, R., 1996. Seasonal patterns of metal accumulation in Artic Char (*Salvelinus alpines*) from an oligotropic Alpine lake related to temperature. *Can. J. Fish. Aquat. Sci.* 53: 780-786.
- Pandey, A.K., George, K.C. and Peer Mohamed, M., 1997. Histopathological alternations in the gill and kidney of an estuarine mullet, *Liza parsia* (Hamilton – Buchanan), caused by sublethal exposure to lead (Pb). *Indian J. Fish.* 44 (2): 171-180.
- Pillai, K.G., 1985. Heavy metals in aquatic environment. In : Water pollution and management. C.K.Vashney (Ed.). Wiley Eastern Limited, New Delhi, 74-93.
- Tilak, K.S., Veeriah, K and Koteswara Rao, D., 2005. Histopathological changes observed in the gill, liver, brain and kidney of the Indian major carp *Cirrhinus mrigala* (Hamilton) exposed to chloropyrifos. *Poll. Res.* 24 (1): 101-111.
