



International Journal of Current Research Vol. 7, Issue, 07, pp.17887-17890, July, 2015

## RESEARCH ARTICLE

# SURGICAL VS NONSURGICAL APPROACH IN THE MANAGEMENT OF LOCALIZED AGGRESSIVE PERIODONTITIS A CLINICAL STUDY

<sup>1\*</sup>Dr. Saranyan, R., <sup>2</sup>Dr. Balaji Babu, G., <sup>1</sup>Dr. Sayee Ganesh, N., <sup>1</sup>Dr. Jayachandran, D., <sup>1</sup>Dr. Rasila Sainu and <sup>1</sup>Dr. Surya Rajan Kurian

<sup>1</sup>Department of Periodontia, Vinayaka Mission's Sankarachariyar Dental College, Salem, Tamilnadu, India <sup>2</sup>Department of Periodontia, CSI Dental College, Madurai, Tamilnadu, India

#### **ARTICLE INFO**

#### Article History:

Received 05<sup>th</sup> April, 2015 Received in revised form 17<sup>th</sup> May, 2015 Accepted 07<sup>th</sup> June, 2015 Published online 28<sup>th</sup> July, 2015

#### Key words:

Localized, Aggressive, Periodintitis Attachment level probing pocket depth periodontal surgery.

#### **ABSTRACT**

**Background** Localized aggressive periodontitis (LAP) is a disease of the periodontium that is characterized by rapid loss of bone, absence of gingival inflammation and minimal amount of plaque and calculus. This study was conducted to evaluate the efficacy of surgical and nonsurgical approach along with systemic tetracycline in the management of LAP.

**Method**: A clinical study was done on 24 male and 16 female patients and their probing pocket depth and clinical attachment level were assessed at baseline and after periodontal surgery. RESULT. Pre and post operative mean reduction of pocket depth and gain of attachment level was significant at 1%. **Conclusion**: A reduction of pocket depth and gain of attachment was observed postoperatively.

Copyright © 2015 Dr. Saranyan et al. This is an open access article distributed under the Creative Commons Attribution License, which permits unrestricted use, distribution, and reproduction in any medium, provided the original work is properly cited.

**Citation:** Dr. Saranyan. R., Dr. Balaji Babu.G., Dr. Sayee Ganesh. N., Dr. Jayachandran. D., Dr. Rasila Sainu and Dr. Surya Rajan Kurian, 2015. "Surgical VS nonsurgical approach in the management of localized aggressive periodontitis a clinical study", *International Journal of Current Research*, 7, (7), 17887-17890.

## **INTRODUCTION**

Baer defined aggressive periodontitis as a disease of the periodontium occurring in an otherwise healthy adolescent which is characterized by a rapid loss of alveolar bone about more than one tooth of the permanent dentition (Baer et al., 1971). It is a distinctive periodontal disease as it has a familial background and there is a lack of relationship between local etiologic factors and presence of deep periodontal pockets. It has a distinctive radiographic pattern of alveolar bone loss and has a faster rate of progression (Baer et al., 1971). Immune defects such as defective polymorphonuclear leukocytes and/or monocytes have also been implicated in the pathogenesis of the disease (Ciancialo et al., 1977; Clark et al., 1977). Though the exact etiology of the disease is not known it is considered to have a strong microbial interaction with Aggregatibacter actinomycetemcomitans (Aa) (Birkedel et al., 1982). This organism has the capacity to penetrate into the epithelial tissues causing rapid periodontal destruction. Considering the complexity of the disease various treatment modalities have been suggested. Many studies have been done to find the effective method of managing the disease.

# \*Corresponding author: Dr. Saranyan, R.,

Department of Periodontia, Vinayaka Mission's Sankarachariyar Dental College, Salem, Tamilnadu, India.

## **MATERIALS AND METHODS**

This study was conducted at the division of Periodontia Rajah Muthiah Dental College and Hospital, Chidambaram, Annamalai University Tamilnadu India. Both sexes were included for the study. 16 females and 24 males who attended the dental op and diagnosed as aggressive periodontitis were selected for the study.

#### **Inclusion Criteria**

Patients chosen were free from any systemic disease, have not undergone oral prophylaxis or any other periodontal treatment and not taken antibiotics 6 months prior to the study.

## **Exclusion Criteria**

Pregnant and lactating women, smokers, patients with immunomodulatory therapy, systemic diseases were excluded from the study.

# Grouping

Patients were divided into 2 groups randomly each group comprising of 20 patients. Group 1 patients were treated with

periodontal flap and systemic tetracycline. Group 2 patients were treated with scaling and root planning and systemic tetracycline. The treatment was for a period of 3 months.

# **Experimental Parameters**

The clinical parameters that were employed for the study were probing pocket depth and clinical attachment level. The scores were recorded at baseline, 30 days and at 90 days.

# **RESULTS**

Table 1. Pre and postoperative measurements of probing pocket depth

	Group I		Group II		(one way analysis) F value	Significance
	Mean	Standard deviation	Mean	Standard deviation		
0 Day	5.65	0.59	5.80	0.62	0.62	NS
30 Days	3.65	0.59	5.15	0.67	56.6	P< 0.01
90 Days	3.25	0.64	4.55	0.51	50.6	P< 0.01
(Friedman Test) Chi square value	54.30	P< 0.01	35.65	P< 0.01		

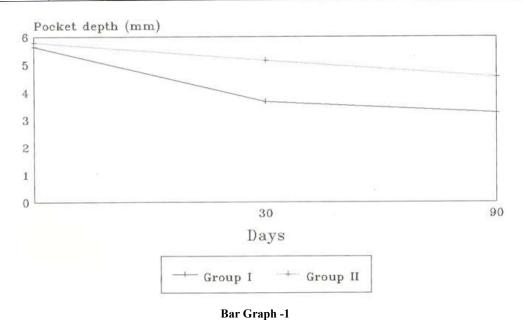

Table 2. Pre and post measurements of clinical attachment level

	Group I		Group II		(one way analysis) F value	Significance
	Mean	Standard deviation	Mean	Standard deviation		
0 Day	5.85	0.67	5.85	0.67		NS
30 Days	4.00	0.56	5.10	0.55	38.96	P< 0.01
90 Days	3.50	0.76	5.05	0.60	50.90	P< 0.01
(Friedman Test) Chi square value	51.14 P< 0.01		28.89 P< 0.01			

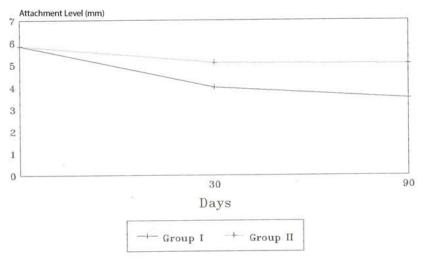

Bar Graph-2

#### DISCUSSION

The major role in the treatment of periodontal disease is to arrest deterioration of the supporting periodontal tissues and to allow establishment of new periodontal attachment. Since LAP is a multifactorial disease and has a specific bacterial etiology, treatment should be directed not only in reduction of pocket depth and gain of attachment level but also towards the elimination of specific periodontal pathogen Aa. The present study was undertaken to compare the efficacy of systemic tetracycline in conjunction with flap surgery in one group (group1) with the efficacy of systemic tetracycline in conjunction with scaling and root planing in the other group (group2). Various clinical data are available indicating periodontal surgery in combination with systemic tetracycline were effective in the management of the disease. Surgical procedures suppress Aa in clinically treated sites and systemic tetracycline therapy can remove the organism from both the infected sites and buccal mucosa, (Newman et al., 1976).

Lindhe and Lijenberg (1984) found that a treatment programme that included systemic tetracycline administration and surgical removal of granulation tissue. The results showed a resolution of the inflammatory lesion and a gain of clinical attachment. The findings of the present study is in concurrence with the above study. Kornman and Robertson (1985) and Mandell and Socransky (1985) showed a significant reduction in pocket depth and gain in attachment following periodontal surgery with systemic tetracycline. The results of the present study coincides with the above studies as shown in Table 1 and Table 2.

Christersson *et al.* (1985) reported that root instrumentation failed to eliminate the bacteria and reducing the probing pocket depth and also failed to improve the attachment levels. The results of the present study confirmed the findings of the above study. Slots and Rosling (1983) and Wennstrom (1987) showed that scaling and root planing removed most of the attached and unattached bacterial plaque but this mechanical debridement with systemic tetracycline did not completely eradicate the organism although they reported some reduction in pocket

depth and gain of attachment level. The findings of the present study correlates with the above study as shown in table 1 and table 2.

#### Conclusion

Within the limitations of the present study it can be concluded that periodontal flap surgery along with systemic administration of tetracycline is the most effective method in the management of the disease.

Conflict of interest: Nil

#### REFERENCES

Baer, P. N. 1971. The case for periodontosis as a clinical entity. *Journal of clinical periodontology* 42:516.

Birkedel and Hansen H: 1982. A sensitive screening assay for epithelotoxinproduced by oral microorganisms. *Journal of Dental Research* 61: 192.

Butler, J. H. 1969. A familial pattern of juvenile periodontitis (periodontosis). *Journal of periodontology* 40:115.

Christersson L. A. etal. 1985: Microbiological and clinical effects of surgical treatment of localized juvenile periodontitis. *Journal of clinical periodontology* 12:465

Ciancialo, R. J. *et al*: 1977. Defective polymorphonuclear leukocyte function in human periodntal disease.Nature 265:445

Clark, R. A, Page, R. C. 1977. Defective neutrophil chemotaxis in juvenile periodontitis. Infection and immunity 18:694,

Kornman, K. S and Robertson P. B. 1985: Clinical and microbiological evaluation of therapy of juvenile periodontitis. Journal of periodontology 56:443.

Lindhe, J. Liljenberg, 1984: Treatment of localized juvenile periodontitis. Results after 5 years. *Journal of clinical periodontology* 11:399,.

Lisgarten, M. A. 1976: Structure of microbial flora associated with periodontal disease and health in man. A light and electron microscope study. *Journal of periodontology* 47:1,

Mandell, R. L., Socransky S. S. 1933. Microbiological and clinical effects of surgery plus doxycycline on juvenile periodontitis. *Journal of Periodontology* 59:373

Newman, M. G. and Socransky, S. S. 1976: Studies of microbioligy of periodontosis. *Journal of periodontoligy* 47:373.

Wennstrom J.L. Dahklen, G. 1987. periodic subgingival antimicrobial irrigation of periodontal pockets. II Microbiological and radiographic observations. *Journal of clinical periodontology* 14:573

\*\*\*\*\*