



International Journal of Current Research Vol. 9, Issue, 10, pp.59332-59334, October, 2017

# **CASE STUDY**

#### ASSOCIATION OF ODONTOMES WITH IMPACTED CANINE

<sup>1</sup>Atul, A., <sup>2</sup>Ravi Kiran, B. S., <sup>3</sup>Sachdeva, A., <sup>4</sup>Kamra, S. and \*, <sup>5</sup>Mishra, A.

<sup>1</sup>Chief Oral and Maxillofacial Surgeon at Asarsi, Medica Hospital Limited, Dhanbad 
<sup>2</sup>Senior Lecturer, Sri Sai College of Dental Surgery, Vikarabad 
<sup>3</sup>Consultant Prosthodontist, Bangalore 
<sup>4</sup>Dental Radiologist, Star Imaging and Path Labs, New Delhi 
<sup>5</sup>Associate Professor, Sri Sai College of Dental Surgery, Vikarabad

#### **ARTICLE INFO**

#### Article History:

Received 16<sup>th</sup> July, 2017 Received in revised form 18<sup>th</sup> August, 2017 Accepted 25<sup>th</sup> September, 2017 Published online 31<sup>st</sup> October, 2017

### Key words:

Odontomes, Impacted canine, Surgical intervention.

#### **ABSTRACT**

In this paper a case of compound odontome is reported wherein it was associated with an impacted canine in the left anterior maxilla region. An 18 year old female came to the Department of Oral and Maxillofacial Surgery of K D Dental College, Mathura with a chief complaint of swelling and dull pain in the upper left front tooth region since one month. The compound odontome was surgically removed along with left impacted canine and the patient was followed up for 3 months.

Copyright©2017, Atul et al. This is an open access article distributed under the Creative Commons Attribution License, which permits unrestricted use, distribution, and reproduction in any medium, provided the original work is properly cited.

Citation: Atul, A., Ravi Kiran, B. S., Sachdeva, A., Kamra, S. and Mishra A. 2017. "Association of odontomes with impacted canine", *International Journal of Current Research*, 9, (10), 59332-59334.

# INTRODUCTION

Odontomas generally appear as small, solitary or multiple radio-opaque lesions found on routine radiographic examinations. Odontomas classified benign are odontogenictumors and are subdivided into complex or compound odontomas morphologically. Compound odontomas commonly occur in the incisor-canine region of the maxilla and complex odontomasare frequently located in the premolar and molar region of both jaws (Yildirimet al., 2007). Odontomas are developmental anomalies resulting from the growth of completely differentiated epithelial and mesenchymal cells which give rise to functional ameloblast and odontoblast (Kramaret al., 1992). Odontomas are classified as benign odontogenictumours and are subdivided into complex or compound odontomas morphologically (Staicic. 1988). Compound odontomas commonly occur in the incisorcanine region of the maxilla and complex odontomas are frequently located in the premolar and molar region of both jaws (Snawder, 1974). In general, odontomas occur more often in the permanent dentition and are very rarely associated with the primary teeth. (De Oliveiraet al., 2001; Litsas, 2011) Maxillary canines are the most commonly impacted teeth,

\*Corresponding author: Mishra A.,

Associate Professor, Sri Sai College of Dental Surgery, Vikarabad.

second only to third molars (Bishara, 1992). Maxillary canine impaction occurs in approximately 2% of the population and is twice common in females as compared to males. The incidence of canine impaction in the maxilla is more than twice than in the mandible. Among all patients who have impacted maxillary canines, 8% have bilateral impactions (Ericson and Kurol, 1988). Approximatelyone-third of impacted maxillary canines are located labially and two-thirds are located palatally (Mitchell, 2007).

# Case report

An 18 year old patient came to the Department of Oral and Maxillofacial Surgery of K D Dental College, Mathura with the chief complaint of swelling and dull pain at the upper left front tooth region since one month. Extraoral examination revealed a slight facial asymmetry with mild swelling in leftinfraorbital region (Fig.1). On palpation the swelling was hard in consistency with tender on palpation. On intraoral examination there was a mild obliteration of upper left labial sulcus with tenderness (Fig.2). Radiographic examination revealed an impacted canine with multiple radio-opaque lesions in premolar region (Fig. 3) (Fig. 4). A degloving incision (Fig. 5) was given at upper left labial sulcus extending from the central incisor to first molar region. Blunt dissection was done till thelesion and impacted canine was exposed with periosteal

elevator (Fig. 6). Bone guttering was done to detach the canine and lesion from the surrounding bone under copious saline irrigation (Fig. 7). Retrival of the impacted canine and odontome was done (Fig. 8) (Fig. 9).

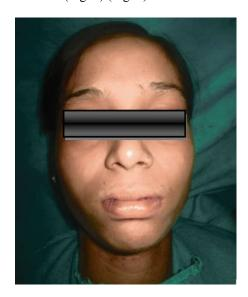

Fig.1. Facial profile

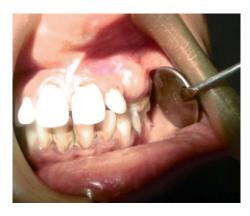

Fig.2. Intraoral view

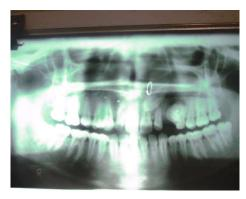

Fig.3. Orthopantomogram

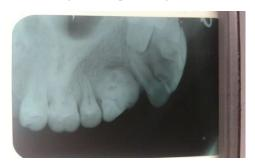

Fig.4. Occlusal View

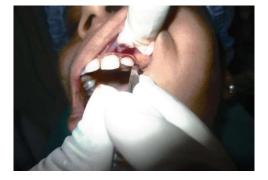

Fig.5. Incision given

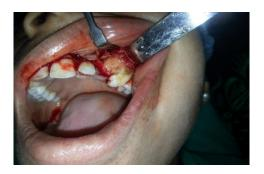

Fig.6. Dissection and exposure done

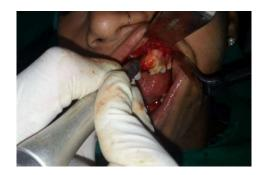

Fig.7. Bone guttering done under saline irrigation

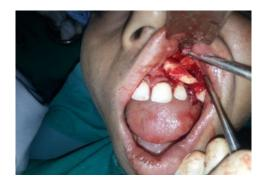

Fig.8. Retrieval of impacted canine

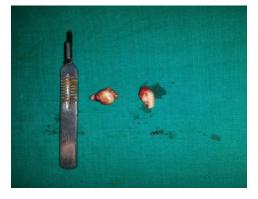

Fig.9. Harvested canine and odontome

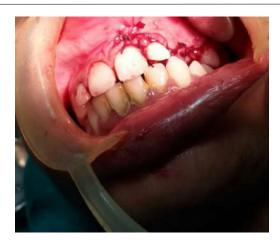

Fig.10. Suturing done

The surgical site was then sutured with the help of 3-0 mersilk sutures (Fig. 10). The patient was then followed up for the next 3 months for any surgical complications.

# **DISCUSSION**

The term "odontoma" was coined by Paul Broca in 1867 (Sreedharan and Krishnan, 2012). Odontomas are relatively common, asymptomatic odontogenic lesions, rarely diagnosed before the second decade of life. The most frequent clinical signs are delayed eruption, and the presence of a tumor (Hidalgo-Sánchezet al., 2008; Waldron, 2002). Odontomas are the most common odontogenic tumours. They are considered to be hamartomas rather than neoplasms and are composed of the tissues native to teeth: enamel, dentin, cementum and pulp tissue. They develop from epithelial and mesenchymal components of the dental apparatus, producing enamel and dentin. They can occur at any age, but are most common in the first two decades of life, with an average age of 14-18 years. Dentists often encounter the problem of impacted teeth. However, these are mainly permanent teeth and rarely primary teeth. "Tooth impaction" refers to situations where failure to erupt appears to be due to a mechanical blocking and the tooth remains unerupted beyond the normal time of eruption. The condition is caused by systemic or local etiologic factors (Otsukaet al., 2001). Factors contributing to impaction include developmental anomalies such as malposition, dilaceration, ankylosis, tumours, odontoma, dentigerous cysts, presence of supernumerary teeth and systemic-genetic inter-relation such as clediocranialdysostosis and hypopituitarism (Motokawaet al., 1990). Impaction of an anterior primary tooth is very rare. When it occurs it is most often associated with the presence of a supernumerary tooth or odontoma (Brunettoet al., 1991). Differential diagnosis must be established with ameloblastic ameloblasticfibroodontoma, fibroma, and odontoameloblastoma.

#### Conclusion

Variations in the normal eruption of teeth are a common finding. If deviations are seen in the eruption of teeth then established norms should alert the clinician to further investigate the patient's health and development. A radiographic examination should be performed

for any pediatric patient who presents with clinical evidence of delayed permanent tooth eruption or temporary tooth displacement or retained deciduous teeth with or without a history of previous dental trauma. Early diagnosis facilitates the clinician to adopt a simpler and less complex approach of treatment and ensures better prognosis for the condition. Low frequency of this lesion and most of the cases are surgically removed, so it requires a proper close follow-up.

# **REFERENCES**

Bishara SE. 1992. Impacted maxillary canines: A review. *Am J OrthodDentofacialOrthop.*,101:159–71

Brunetto AR, Turley PK, Brunetto AP, Regattieri LR, Nicolau GV. 1991. Impaction of a primary maxillary canine by an odontoma: surgical and orthodontic management. *Pediatr Dent.*, 13:301–302.

De Oliveira BH, Campos V, Marcal S. 2001. Compound odontoma-diagnosis and treatment: three case reports. *Pediatr Dent.*, 23:151–157.

Ericson S, Kurol J. 1988. Early treatment of palatally erupting maxillary canines by extraction of the primary canines. *Eur J Orthod.*, 10:283–95.

Hidalgo-Sánchez O, Leco-Berrocal MI, Martínez-González JM. 2008. Meta analysis of the epidemiology and clinical manifestations of odontomas. *Med OralPatol Oral Cir Bucal.*, 13:730-734.

Kramar IRH, Pindborg JJ, Shear M. 1992. World health organization international histological classification of tumours histological typing of odontogenic tumours. Berlin Heidelberg: Springer-Verlag, 11.

Litsas G. 2011. A review of early displaced maxillary canines: Etiology, diagnosis and interceptive treatment. *Open Dent J.*, 5:39–47.

Mitchell L. 2007. An Introduction to Orthodontics. 3rd ed. New York: Oxford University Press, 147–156.

Motokawa W, Braham RL, Morris ME, Tanaka M. 1990. Surgical exposure and orthodontic alignment of an unerupted primary maxillary second molar impacted by an odontoma and a dentigerous cyst: a case report. *Quintessence Int.*, 21:159–162.

Otsuka Y, Mitomi T, Tomizawa M, Noda T. 2001. A review of clinical features in 13 cases of impacted primary teeth. *Int J Paediatr Dent.*, 11:57–63

Snawder KD. 1974. Delayed eruption of the anterior primary teeth and their management: report of a case. *ASDC J Dent Child*, 41:382–384.

Sreedharan S, Krishnan IS.2012. Compound odontoma associated with impacted maxillary incisors. Department of Pedodontics, Government Dental College, Trivandrum, Kerala, India, 30: 275-278.

Stajcic ZZ. 1988. Odontoma associated with a primary tooth. *J Pedod.*, 12:415–420.

Waldron AC. 2002. Odontogenic cysts and tumours. Oral and Maxillofacial Pathology. 2 <sup>nd</sup> ed. Philadelphia: WB Saunders Company, 631-632.

Yildirim Oz G, Tosun G, Kiziloglu D, Durmuş E, andŞener Y. 2007. An Unusual Association of Odontomas with primary teeth. *Eur J Dent.*, 1(1): 45–49.