

Available online at http://www.journalcra.com

International Journal of Current Research Vol. 9, Issue, 08, pp.56577-56579, August, 2017 INTERNATIONAL JOURNAL OF CURRENT RESEARCH

## **CASE STUDY**

## FABRICATION OF COMPLETE DENTURE IN OSTEOARTHRITIC PATIENTS IN THREE APPOINTMENTS

### \*Dr. Pratul Kumar Agrawal, Dr. Surendra Kumar, G. P. and Dr. Shilpa Shetty

Department of Prosthodontics, Vokkaligara Sangha Dental College and Hospital, Bangalore, India

Diseases of the joints, particularly osteoarthritis, restrain a geriatric patient from visiting the clinic

multiple times for the fabrication of complete denture in a conventional manner. The present case

describes a unique but simplified technique to fabricate a new complete denture in three appointments

using an existing prosthesis. This results in reduced number of appointments and chair-side time while

**ARTICLE INFO** 

#### ABSTRACT

Article History: Received 13<sup>th</sup> May, 2017 Received in revised form 19<sup>th</sup> June, 2017 Accepted 23<sup>rd</sup> July, 2017 Published online 31<sup>st</sup> August, 2017

#### Key words:

Complete Denture, Osteoarthritis, Geriatric Patient.

*Copyright*©2017, *Pratul Agrawal et al.* This is an open access article distributed under the Creative Commons Attribution License, which permits unrestricted use, distribution, and reproduction in any medium, provided the original work is properly cited.

keeping in mind all the basic steps of denture fabrication.

Citation: Dr. Pratul Kumar Agrawal, Dr. Surendra Kumar, G. P. and Dr. Shilpa Shetty, 2017. "Fabrication of complete denture in osteoarthritic patients in three appointments", *International Journal of Current Research*, 9, (08), 56577-56579.

### **INTRODUCTION**

Osteoarthritis is a disease of weight bearing joints which mostly affect the knees, spine, hips, the terminal joint of fingers and also temporomandibular joints (Rahn and Heartwell, 1993). These patients face great difficulty in mobility of joint so travelling to the dental office frequently is a great challenge for them. These facts emphasize the need for reduction in the number of visits to the dental clinic for fabrication of complete dentures (Vecchia *et al.*, 2014). This case report describes a simplified technique for fabrication of complete dentures in three appointments using an existing prosthesis in apatient with osteoarthritis.

#### **Case History**

An 86 years old male patient reported to the Department of Prosthodontics, Vokkaligara Sangha Dental College, and Hospital, Bangalore with the chief complaint of broken mandibular denture while having breakfast and wanted to get it replaced with new one. On examination, the mandibular denture was broken along the midline. Both the maxillary and mandibular dentures were loose and the teeth were severely attrited. The medical history revealed that the patient has been suffering from osteoarthritis from past 12 years and

\*Corresponding author:Pratul Agrawal,

Department of Prosthodontics, Vokkaligara Sangha Dental College and Hospital, Bangalore, India.

hypertension from past 5 years. Keeping in mind the medical condition of the patient and his inability to visit the dental clinic multiple times for fabrication of complete denture in a conventional manner it was decided to fabricate a new set of complete denture in 3 visits using the existing prosthesis. The two parts of the broken mandibular denture were joined together by sticky wax and Type II dental stone was poured into it after applying petroleum jelly. The cast was carefully removed once it was set and cold mold seal was applied. Grooves were made on the broken borders of denture and then it was placed back on to the cast. The denture was repaired with self-cure autopolymerizing resin using sprinkle on method. The existing maxillary and mandibular prosthesis was then evaluated for the stability and adequate coverage of denture bearing tissues (Figure 1). Borders were trimmed 2mm except in the posterior palatal seal and retromolar pad areas. Border molding was carried out using existing prosthesis in a similar manner as is performed with special travs during final impression procedure when following the conventional method. The adequate seal and retention were verified in maxillary and mandibular dentures. The maxillary and mandibular dentures were inserted in the mouth and evaluated for any need to restore occlusal vertical dimension (OVD) loss, by recording the difference between vertical dimensions at rest and occlusion, and phonetic and esthetic assessment. The amount of OVD required was estimated. Usually, there will be a need to restore the OVD lost due to attrition of teeth and settling of bases due to residual ridge resorption.

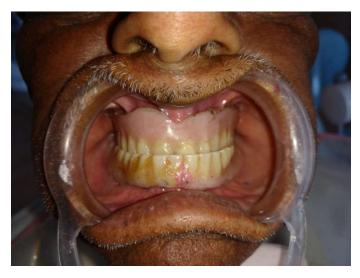

Figure 1. Pre-surgical intra-oral view with existing denture

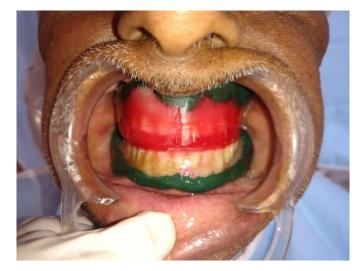

Figure 2. Jaw relation with border molded dentures



Figure 3. Mounting on the mean value articulator

The plane of occlusion on maxillary denture was established using base plate wax following esthetic, phonetic and anatomic guidelines. A layer of soft base plate wax was added on the mandibular denture, and OVD was established (Figure 2). The patient was trained to close in centric relation using bimanual palpation technique and the centric jaw relation was recorded using nick and notch method using Jetbite (Coltene/Whaledent) Polyvinyl siloxane occlusal registration material.

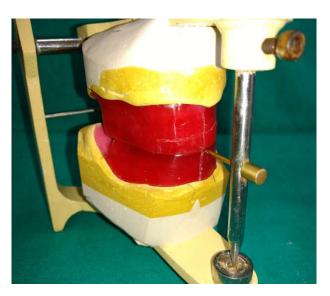

Figure 4. Fabricated occlusal rim on a new record base

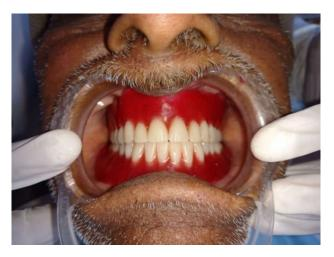

Figure 5. Try-in

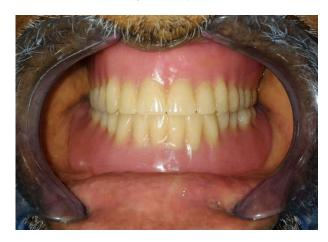

Figure 6. Post-surgical intra-oral view

Maxillary and mandibular final impressions were made with light body PVS material (Reprosil, Dentsply) using the closedmouth impression technique. With the dentures sealed in centric record, the master casts were fabricated by first pouring the maxillary denture base and subsequently mandibular denture base. The casts were mounted on the mean value articulator without separating them from the denture (Figure 3).Wax was added where nick and notch was done to reestablish the complete occlusal plane. The midline was marked on the maxillary and mandibular cast by extending it from the occlusal rim and then the overjet was measured to use

it as a reference for transferring the same to fabricate the new occlusal rim. The maxillary denture with the cast was kept in warm water to separate the old maxillary denture from the cast which was then retrieved and cleaned. A new temporary records base was fabricated using sprinkle on method and a maxillary wax rim was fabricated and the occlusal plane was established using the mandibular rim of denture base as a guide. The mandibular wax rim was fabricated in a similar manner and then the midline and overjet were transferred (Figure 4). The arrangement of teeth was carried out following established guidelines. The try-in of waxed-up dentures was done in the second appointment and extension of record bases, esthetics, and OVD was evaluated and any minor corrections required were performed (Figure 5). The denture was processed in a conventional manner and it was retrieved, finished and polished. The denture insertion was done in the third appointment and any occlusal adjustment if required was carried out and phonetics, esthetics, and OVD were evaluated (Figure 6). The recall was done after 24 hours and the required correction was made.

# DISCUSSION

Geriatric patients often suffer from many chronic systemic condition out of which osteoarthritis is a common problem affecting the weight bearing joints. Conventional complete denture fabrication requires a minimum of five appointments which makes it difficult for the patient to visit the dental clinic.Many researchers have tried to simplify the procedure of complete denture fabrication which involves a reduction in the number of impressions (single impression with irreversible hydrocolloid in stock trays), the omission of facebow record, anterior try-in, articulator programming, and balanced occlusion (Vecchia et al., 2014; Kawai et al., 2005). Few researchers have used the old denture as a custom tray for border molding and wash impression and also for vertical jaw relation recordbut it was technique sensitive and time consuming (Murthy et al., 2012; Kulkarni et al., 2017; Giusti and Pitigoi-aron, 2007). The present technique involves all the basic steps of conventional complete denture fabrication like border-molded wash impression, jaw relation, and try-in which were completed in only three visits. Thus an effective reduction in the chair side time and cost of treatment was possible, without compromising the quality of the dentures.

### Conclusion

The present technique can be a boon for geriatric patients and those suffering from chronic systemic diseases like osteoarthritis which often limits their ability to visit the dental clinic multiple times for complete denture fabrication.

# REFERENCES

- Cunha TR, Della Vecchia MP, Regis RR, Ribeiro AB, Muglia VA, Mestriner W Jr *et al.* 2013. A randomised trial on simplified and conventional methods for complete denture fabrication: masticatory performance and ability. *J Dent.*, 41: 133–42.
- Giusti L, Pitigoi-aron G. 2007. A simplified method for fabrication of new complete dentures. *California Dental Association Journal*, 35:351-4.
- Heydecke G, Vogeler M, Wolkewitz M, Turp JC, Strub JR. 2008. € Simplified versus comprehensive fabrication of complete dentures: patient ratings of denture satisfaction from a randomized crossover trial. *Quintessence Int.*, 39: 107–16.
- Kawai Y, Murakami H, Shariati B, *et al.* 2005. Do traditional techniques produce better conventional complete dentures than simplified techniques? *J Dent.*, 33:659-68.
- Kulkarni R. S. and Pawar R. S. 2017.Fabrication of complete dentures in three visits using existing prosthesis—a simplified technique for geriatric patients. *Spec Care Dentist*, 37: 99–101.
- Murthy SS, Prabhu MB, Hegde M, Murthy GS.2012. Complete denture fabrication for old denture wearer in one day. *World J Dent.*, 3:112-4.
- Nunez MC, Silva DC, Barcelos BA, Leles CR. 2015. Patient satisfaction and oral health-related quality of life after treatment with traditional and simplified protocols for complete denture construction. *Gerodontology*, 32:247-53.
- Rahn OA, Heartwell MC. 1993. Textbook of complete denture. 5<sup>th</sup> ed.p.133.
- Regis RR, Cunha TR, Della Vecchia MP, Ribeiro AB, Silva-Lovato CH, de Souza RF. 2013. A randomised trial of a simplified method for complete denture fabrication: patient perception and quality. *J Oral Rehabil.*, 40:535-45.
- Vecchia MP, Regis RR, Cunha TR, Andrade IM, Matta JC, Souza RF. 2014. A randomized trial on simplified and conventional methods for complete denture fabrication: Cost analysis. J Prosthodont., 23:182-91.

\*\*\*\*\*\*