

Available online at http://www.journalcra.com

International Journal of Current Research Vol. 8, Issue, 07, pp.34124-34126, July, 2016 INTERNATIONAL JOURNAL OF CURRENT RESEARCH

# CASE STUDY

## A CASE OF CYSTIC DEGENERATION OF OVARIAN FIBROTHECOMA

## <sup>\*,1</sup>Arjun Agarwal, <sup>2</sup>Rojaramani, P., <sup>1</sup>Sathyanarayan Shivkumaran, <sup>1</sup>Ganesh, M. S., <sup>2</sup>Cheena Garg and <sup>1</sup>Sreekanth Reddy

<sup>1</sup>Department of Surgical Oncology, Vydehi Institute Medical Sciences & Research Center, Bangalore <sup>2</sup>Department of Pathology, Vydehi Institute Medical Sciences & Research Center, Bangalore

#### ARTICLE INFO

#### ABSTRACT

Article History: Received 10<sup>th</sup> April, 2016 Received in revised form 19<sup>th</sup> May, 2016 Accepted 25<sup>th</sup> June, 2016 Published online 16<sup>th</sup> July, 2016

#### Key words:

Fibrothecoma, Cystic degeneration, Stromal.

Ovarian malignancies are on the rise worldwide. Important strategy in management is to differentiate benign from malignant lesions since for benign lesions ovariectomy is sufficient but malignant tumours require cytoreductive surgery with IV or intraperitoneal chemotherapy. Though imaging can help in diagnosis, histopathology is confirmatory. This report highlights the role of intraoperative frozen section in diagnosis of such malignancies.

*Copyright©2016, Arjun Agarwal et al.* This is an open access article distributed under the Creative Commons Attribution License, which permits unrestricted use, distribution, and reproduction in any medium, provided the original work is properly cited.

Citation: Arjun Agarwal, Rojaramani, P., Sathyanarayan Shivkumaran, Ganesh, M. S., Cheena Garg and Sreekanth Reddy, 2016. "A case of cystic degeneration of ovarian Fibrothecoma", *International Journal of Current Research*, 8, (07), 34124-34126.

## **INTRODUCTION**

The term fibrothecoma of the ovary is a term for a tumour of stromal cell origin. These tumours are rare as they only accounts for 1.2% of all ovarian cancers. (Quirk and, Natarajan, 2005) Histologically, fibromas are composed of variable amounts of collagen from entirely spindle, oval or round cells. The comas resemble theca interna cells of the ovary and are composed of lipids. There is a large histological and immunohistochemical overlap between the two that resulted in the term fibrothecoma. (Scully *et al.*, 1998) The management of this type of tumour remains surgical and has good prognosis as they usually present as stage 1 lesions. (Jung *et al.*, 2005)

### **Case presentation**

A 45 year old post menopausal female came to us with complaints of pain in the abdomen for 6 months. On examination there was a abdominopelvic mass in the left iliac and supra public region. Mass was firm, mobile and non tender. Contrast CT scan of the abdomen was suggestive of

\*Corresponding author: Arjun Agarwal,

Department of Surgical Oncology, Vydehi Institute Medical Sciences & Research Center, Bangalore.

solid to cystic lesion in the left adnexal region. Left ovary was not seen separately. Her CA 125 level was 102kU/ litre. Patient was planned for laparoscopy and proceed for cytoreduction surgery if required. On laparoscopy there was 24 x 17 x 9 cm predominantly cystic mass in the left adnexal region. Midline laparotomy was done and left adnexal mass was sent for frozen. (Figure 1) Frozen section was suggestive of benign tumour. Total abdominal hysterectomy with bilateral salpingoopherectomy was done. On gross examination (Figure 2), surface was smooth. Cut section showed multiple large cysts largest of size 250 and 300 ml. Cysts contained clear fluid. No papillary projections, calcification or haemorrhage was seen. On microscopy (Figure 3) closely packed spindle cells seen at places in storiform pattern and at others showing lipid droplets and central nuclei. Evidence of myxoid degeneration and cystic changes was present. No evidence of epithelial lining, mitosis or atypia. Postoperative period was uneventful.Patient is now on follow up without any adjuvant treatment.

### DISCUSSION

Ovarian fibrothecomas are benign tumours that come under sex cord- stromal tumour group of ovarian cancers. They composed of an admixture of fibrous and the comatous elements. (Salemis *et al.*, 2011)

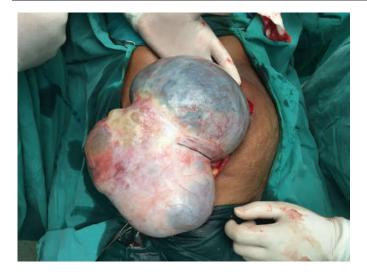

Figure 1. A 24 x 17 x 9 cm predominantly cystic mass arising from the left adnexal region

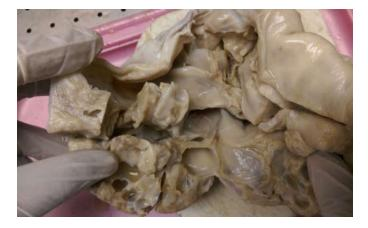

Figure 2. Cut section showing multiple cysts that largest of size 250 and 300 ml containing clear fluid. No papillary projections seen. No calcification or haemorrhage seen

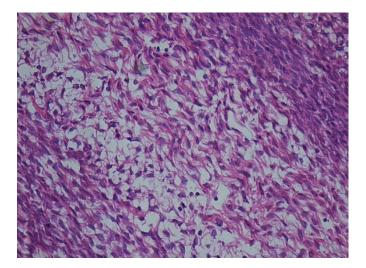

Figure 3. Closely packed spindle cells seen at places in storiform pattern and at others showing lipid droplets and central nuclei. Evidence of myxoid degeneration and cystic changes was present. No evidence of epithelial lining, mitosis or atypia

The reported incidence is between 0.4% and 8.0% of all ovarian tumors, and this wide variability can be attributed to the dif culty in differentiating fibrothecoma from ovarian fibromas or hyper- plastic stromal nodules (Stage and Grafton, 1977). They are rarely malignant and in 90% of the cases are unilateral (Salemis et al., 2011). These tumors occur generally in older menopausal females. However, some authors report 2 peaks of frequency: the first peak of onset is after menopause and the second is between 20 and 40 years. The occurrence of these tumors before the age of 20 is extremely rare (Laufer et al., 1996). The tumor is unilateral in 90 per cent of cases and with an average diameter of 6 cm. In 4.5 per cent of cases it may be more than 20 cm (Mawad and Hassanein, 1994). Fibrothecomas are usually asymptomatic and are typically found incidentally. (Sivanesaratnam et al., 1990) Patients present with nonspecific complaints like pelvic pain and metrorrhagia. The clinical examination generally finds a solid, mobile tumor with a regular surface and a variable size (Sivanesaratnam et al., 1990) Rarely, fibrothecomas present with endocrine manifestations related to hormonally active tumors. In these cases, estrogenic or even some rare androgenic manifestations are reported (Siekierska-Hellmann et al., 2006). Ovarian fibrothecomas can be associated with Meigs' syndrome, which is defined as the triad of ascites, unilateral hydrothorax, and benign ovarian tumor (Abad et al., 1999). Meigs' syndrome resolves with the removal of the benign ovarian mass. The presence of ascites, such as in Meigs' syndrome, can cause inflammation of the peritoneum and subsequently elevate the serum CA-125. However, CA-125 being a nonspecific test, can also be elevated in a number of nonmalignant conditions, including liver disease, pelvic inflammatory disease, benign fibroids, or pregnancy. CA-125 is expressed by mesothelial cells of the serosal membrane in pleura, pericardium, and peritoneum, and its production is increased with involvement of these structures (Takemori et al., 2000; Morán-Mendoza et al., 2006). In a series of 16 patients, 5 (28%) showed elevated levels of CA-125. (Yen et al., 2013) The vast majority of fibrothecomas behave in a benign fashion and malignant variants are exceedingly rare. Occasional cases of malignant fibrothecoma have been reported, but there is doubt as to whether a true malignant variant exists. (Waxman et al., 1979) On gross examination they are usually hard masses with a boss elated external surface. Edematous tumors may be soft in consistency and cyst formation is common. The cut surface is grey-white and homogeneous with a whorled pattern and occasional areas of calcification (Arya et al., 2008). Edema and cystic degeneration is common. Calcification and haemorrhage is rare. (Nikolaos et al., 2011) The histopathological varieties are the following:

- Fibromas, composed of spindly fibroblastic cells, with abundant cytoplasm, which produce collagen. Occasionally lipid laden thecal cells may be seen. The neoplasm is then called fibroth-ecoma.
- Thecomas, composed only of theca cells. These lipidcontaining cells may produce estrogens or androgens. The neoplasm can be associated with en- dometrial carcinoma in 21% of the cases.
- Cellular fibromas, composed of more cellular fibroblasts containing cytonuclear atypia and high

number of mitosis. The tumor is benign if there are less than 3 mitosis per field. (Chechia *et al.*, 2008)

Even though the definitive diagnosis of fibrothecoma is histologic, preoperative imaging can help in assessment. On sonography, presence of a homogenous echogenic pattern, with marked posterior acoustic absorption, is highly suggestive of a predominantly fibrous ovarian fibrothecoma. An echogenic pattern, with no posterior acoustic shadowing appears to be correlated to the presence of a mixed fibrothecoma, whereas, the finding of a diffusely hypoechoic mass, with no posterior echo enhancement, is characteristic of pure ovarian the comas. Sonographic findings, even though nonspecific, can provide the clinician with useful information which permits to detect these rare neoplasms preoperatively.

On computed tomography, fibrothecomas usually appear as a homogeneous solid tumor with varying degrees of enhancement. Calcification may be present and, as these tumors enlarge, myxoid or cystic degeneration may occur, resulting in a heterogeneous pattern. (Su Kon and Jin Wan Park, 2012) Differential diagnosis of fibrothecomas includes pedunculated and intraligamentous leiomyomas and other solid ovarianmasses such as Brenner tumors, granulosa cell tumors and dysgerminomas. In the presence of extensive cystic degeneration, the fibrothecoma can be easily mistaken for a malignant ovarian tumor. MRI can help differentiating. Fibrothecomas characteristically have low signal intensity on T1 and T2 images with post contrast enhancement. (Nikolaos et al., 2011) Treatment of these ovarian tumors is based on surgery. The surgical intention is always that of a complete resection of the mass, or even en bloc resection with adjacent or infiltrated organs and structures. As it is benign surgery is curative and adjuvant treatment is not required. (Su Kon and Jin Wan Park, 2012) The present case report emphasizes the varied presentation and unique gross morphology of ovarian fibroma. It also reinforces the non specificity of CA-125 as a marker of ovarian malignancy. It beckons us to re evaluate the presumption that thorough clinical examinations supported by laboratory investigations and imaging modalities are fool proof in themselves. The role of a histopathological diagnosis should not be underestimated even in cases with a strong suspicion of malignancy.

### REFERENCES

- Abad A, Cazorla E, Ruiz F, Aznar I, Asins E, Llixiona J. 1999. 'Meigs' syndrome with elevated CA125: case report and review of the literature. *European Journal of Obstetrics Gynecology and Reproductive Biology*, 82(1): 97–99.
- Arya A, Rao S, Agarwal S, Arora R, Gupta K, Dhawan I. 2008. Ovarian fibroma: An unusual morphological presentation with elevated CA-125. *Indian J Pathol Microbiol.*,51:523-4
- Chechia A, Attia L, Ben Temime R, et al. 2008. Incidence, clinical analysis, and management of ovarian fibromas and fibrothecomas. Am J Obstet Gynecol., 199:473.e1-473.e4.

- Jung SE, Rha SE, Lee JM, *et al.* 2005. CT and MRI findings of sex cord-stromal tumor of the ovary. *AJR Am J Roentgenol.*, 185(1): 207–15.
- Laufer L, Barki Y, Mordechai Y, Maor E, Mares A. 1996.Ovarian broma in a prepubertal girl. *Pediatr Radiol.*, 26:40-2.
- Mawad NM. and Hassanein OM. 1994. Ovarian fibro-thecoma in a 19 years old Sudanese girl. Gynaecological case report. *Clin Exp Obstet Gynecol.*, 21:243-5.
- Morán-Mendoza A, Alvarado-Luna G, Calderillo-Ruiz G, Serrano-Olvera A, López- Graniel MC, Gallardo-Rincón D; 2006. Elevated CA125 level associated with Meigs' syndrome: case report and review of the literature. *International Journal of Gynecological Cancer*, 16(1): 315– 318.
- Nikolaos S. Salemisa, Nikolaos Panagiotopoulosa, Vera Papamichailb. 2011. International Journal of Surgery Case Reports2, 29–31Contents lists available at Science Direct *International Journal of Surgery Case Reports*. Report Bilateral ovarian fibrothecoma. An uncommon cause of a large pelvic mass.
- Quirk JT, Natarajan N. 2005. Ovarian cancer incidence in the United States, 1992-1999. *Gynecol Oncol.*, 97(2): 519-23.
- Salemis NS, Panagiotopoulos N, Papamichail V, Kiriakopoulos K, Niakasd E. 2011. Bilateral ovarian fibrothecoma. An uncommon cause of a large pelvic mass. *Int J Surg Case Rep.*, 2(3): 29–31.
- Scully RE, Young RH, Clement PB. 1998. Tumors of the ovary, maldeveloped gonads, fallopian tube and broad ligament. In: Atlas of Tumour Pathology, 3rd Series, No 23. Washington DC: Armed Forces Institute of Pathology.
- Siekierska-Hellmann M, Sworczak K, Babińska A, Wojtylak S. 2006. Ovarian the coma with androgenic manifestations in a post-menopausal woman. *Gynecol Endocrinol.*, 22:405-8.
- Sivanesaratnam V, Dutta R, Jayalakshmi P. 1990. Ovarian fibroma: clinical and histopathological characteristics. *Int J Gynaecol Obstet.*, 33:243–247.
- Stage AH. and Grafton WD. 1977. Thecomas and granulosatheca cell tumors of the ovary: an analysis of 51 tumors. *Obstet Gynecol.*, 50:21-7.
- Su Kon and Jin Wan Park. 2012. A case of malignant fibrothecoma of the ovary, *Korean J Obstet Gynecol.*, 55(3):187-191.
- Takemori M, Nishimura R, Hasegawa K. 2000. Ovarian thecoma with ascites and high serum levels of CA125. *Archives of Gynecology and Obstetrics*, 26(1): 42–44.
- Waxman M, Vuletin JC, Urcuyo R. and Belling CG. 1979. Ovarian low- grade stromal sarcoma with thecomatous features: a critical reappraisal of the so-called "malignant thecoma". *Cancer*, 44:2206-17.
- Yen, P.; Khong, K.; Lamba, R.; Corwin, M. T.; Gerscovich, E. O. 2013. "Ovarian fibromas and fibrothecomas: Sonographic correlation with computed tomography and magnetic resonance imaging: A 5-year single-institution experience". Journal of Ultrasound in Medicine: Official Journal of the American Institute of Ultrasound in Medicine 32 (1): 13–18. PMID 23269706.

\*\*\*\*\*\*