



International Journal of Current Research Vol. 13, Issue, 06, pp.18047-18052, June, 2021

DOI: https://doi.org/10.24941/ijcr.41749.06.2021

RESEARCH ARTICLE

OPEN ACCESS

LEUKOPLAKIA- A COMPREHENSIVE CLINICO-PATHOLOGICAL REVIEW

* ¹Dr. SK.Wasim Nawaz and ²Dr. SK. Sahanawaz Alam

¹West Bengal Health University, Kolkata-64
²Assistant Professor, Microbiology Unit, Department of Botany, Garhbeta College, West bengal-721127

ARTICLE INFO

Article History: Received 29th March, 2021 Received in revised form 17th April, 2021 Accepted 24th May, 2021 Published online 30th June, 2021

Key Words:

Leukoplakia, White patch, Potentially Malignant, Disorder.

ABSTRACT

Leukoplakia, one of the most common potentially malignant disorder of the oral mucosa, usually presents whitish patch over the oral mucosa. The term 'Leukoplakia' is a clinical term only, when biopsy is taken the term leukoplakia should be replaced by the diagnosis obtained histopathologically. The malignant transformation rate varies in different parts of the world, as a result of differences in tobacco & dietary habit and genetic mutations. The management of oral leukoplakia depends on their types, varies from "wait and see" attitude and topical chemopreventive agents to complete surgical removal. In this article, we have reviewed the literature to provide comprehensive update on leukoplakia.

Copyright © 2021. Dr. SK. Wasim Nawaz and Dr. SK. Sahanawaz Alam. This is an open access article distributed under the Creative Commons Attribution License, which permits unrestricted use, distribution, and reproduction in any medium, provided the original work is properly cited.

Citation: Dr. SK. Wasim Nawaz and Dr. SK. Sahanawaz Alam. "Leukoplakia- a comprehensive clinico-pathological review", 2021. International Journal of Current Research, 13, (06), 18047-18052.

INTRODUCTION

Precancerous lesion is defined by the World Health Organization (1978) as "a morphologically altered tissue in which cancer is more likely to occur than its normal counterpart". Oral precancerous lesions are relatively common, occurring in about 2.5% of the general population and are important target for cancer prevention². At a workshop coordinated by the WHO Collaborating Centre for Oral Cancer and Precancer in the UK: The term, "potentially malignant disorders' was recommended to refer to precancer as it conveys that not all disorders described under this term may transform into cancer².

Potentially malignant disorders include

Leukoplakia
 Erythroplakia
 Oral Submucous Fibrosis
 Oral Lichen Planus.
 Palatal changes among reverse smokers.

*Corresponding author: Wasim Nawaz, West Bengal Health University, Kolkata-64 The most commonest potentially malignant disorder of the oral mucosa is Oral Leukoplakia (OL). Oral Leukoplakia was defined in 1997 by WHO as "A predominantly white lesion of the oral mucosa that cannot be characterized as any other definable lesion". Oral Leukoplakia usually affects individuals older than 40 years of age, especially males. Approximately 70% of all OL cases are found on buccal mucosa, gingiva, tongue, floor of the mouth and lip. This disease has varied clinical presentation ranging from slightly elevated gray-white plaques, with fissured, or wrinkled surface & sharply demarcated borders to grayish white plaques interspersed with erythematous areas ³.

The most common etiological factors associated with OL are

Tobacco (smoke and smokeless)
 Alcohol
 Candida albicans
 Viral antigens (HPV strains 16, 18)
 Levels of Vit A, B12, C, beta-carotene, folic acid and syphilis are associated⁴.

The incidence of this lesion varies from 1.3 to 2.1 per 1000 individuals in India but the prevalence of this lesion in India was found to be about 17 per 1000 tobacco users⁴.

Microscopically Oral Leukoplakia is characterized by hyperkeratotic surface epithelium with or without thickened spinous layer (acanthosis). The striking feature is the presence of varying degrees of epithelial dysplasia characterized by both cellular and nuclear atypia. The sub epithelial fibro vascular connective tissue usually reveals varying degrees of nonspecific inflammatory changes⁵. Genetic mutations often produce early phenotypic changes that may present as clinically apparent, recognizable lesions. An oral premalignant lesion is an area of morphologically or genetically altered tissue that is more likely to develop cancer than normal one. The reported rates of malignant transformation of leukoplakia range from less than 1% to 18%⁶. Cancer is a generic term for a large group of diseases characterized by the growth of abnormal cells beyond their usual boundaries that can then invade adjoining parts of the body and/or spread to other organs. There are about 8.8 million people worldwide who died from cancer in 2015, that is nearly 1 in 6 of all global deaths⁷. Oral Squamous Cell Carcinoma (OSCC) is the most common malignancy affecting the oral cavity and oropharynx constituting approximately 95% of all oral malignancies⁸. Despite the variation in the incidence rate in various parts of the world, the highest incidence is in the Indian subcontinent⁹. The strongest risk factors for developing this form of cancer are tobacco use (including smoking or using chewing tobacco) and heavy alcohol consumption. In addition, studies have shown that infection with certain strains of human papillomavirus (HPV) is linked to the development of this disease process¹⁰.

OSCC is predominant mostly after fourth decade of life and commonly affects the postero- lateral and ventral surface of the tongue, floor of the mouth, soft palate, gingiva, buccal mucosa¹¹. It usually presents as an ulceroproliferative, exophytic or endophytic growth associated with rolled margin & indurated borders associated with the presence of surface granularity or nodularity. Regional lymph nodes are enlarged, metastasize⁵. Microscopically, the degree differentiation is evaluated on the basis of the extent of resemblance of the lesional cells to that of normal squamous epithelium and can be divided into well differentiated, moderately differentiated and poorly differentiated squamous cell carcinoma¹². The prognosis of OSCC is assessed through biopsy followed by histopathological examinations. It is characterized by actively proliferating neoplastic epithelial cells which may invade into the sub-epithelial connective tissue. These cells show eosinophilic cytoplasm with large hyperchromatic nuclei and an increased nuclear to cytoplasmic ratio, varying degrees of cellular and nuclear pleomorphism and keratin pearl formation¹². Oral Squamous Cell Carcinoma are thought to be initiated and progress through a series of genetic alterations and several cellular signaling pathways are dysregulated through genetic & epigenetic alteration, such as those involving TP53, CDK2NA, NOTCH1¹³. The most intensely involved gene in carcinogenesis is tumor suppressor gene called p53 and it is the most commonly mutated locus in human cancer, located on the short arm of chromosome 17¹⁴. Its biological role is to protect cells from DNA damage caused by Carcinogen, radiation or other mechanisms. P53 does this either by arresting the cell cycle so that DNA repair can occur or by inducing apoptosis¹⁵. It seems clear that mutation of the p53 gene is one of the most common abnormalities in Head & Neck Squamous Cell carcinoma (HNSCC) and frequency approximately 30-70%. Tumors with mutation of p53 gene grow faster and have a worse prognosis¹⁶.

REVIEW OF LITERATURE: Literature was thoroughly reviewed in light of genetic mutations in OSCC and Oral Leukoplakia compared to normal oral mucosa along with the malignant potentiality of leukoplakic lesions.

NORMAL ORAL MUCOSA: The term mucous membrane" is used to describe the moist lining of the oral cavity, gastro-intestinal tract, nasal passages, pharynx and other body cavities that communicate with the exterior. In the oral cavity this lining is known as the "oral mucous membrane or oral mucosa" (Ten Cates oral histology 5th edition, 1998)¹⁷. The exterior of body has a dry covering, the skin, which is continuous with oral mucosa at the lips. Structurally, the oral mucosa resembles skin in some respect and similar to the mucous membrane of oesophagus, cervix, vagina but totally different from gastrointestinal tract. Despite these differences, skin and different types of mucosa all consists of two structurally different tissue components: a covering epithelium and underlying connective tissue (Christopher squier *et al* 2011)¹⁸.

ORAL LEUKOPLAKIA: Precancerous lesion is defined by the World Health Organization (1978) as "a morphologically altered tissue in which cancer is more likely to occur than its normal counterpart" (Pindborg JJ et al 1978)¹⁹. Oral leukoplakia (OL) is the most frequent potentially malignant disorder of the oral mucosa. Although OL is mentioned in clinical reviews since 1969(Sugar L et al 1969)²⁰, the first international conference on OL (1984) Malmo, Sweden, described leukoplakia as "A white patch or plaque that cannot be characterized clinically or pathologically as any other disease and is not associated with any physical or chemical causative agent except the use of tobacco (E. B. Kayalvizhi et al 2016)²¹.

In 2007 it was decided that the name of leukoplakia should be limited only to a clinical diagnosis, defined by exclusion of other white lesions such as oral lichen planus, white sponge nevus, nicotine stomatitis, leukoedema etc(Warnakulasuriya *et al.* 2007)²². In 2012 Van der Waals proposed a new definition which seems more opportune as it includes the histological confirmation "A predominantly white lesion or plaque of questionable behaviour having excluded clinically and histopathologically, any other definable white disease or disorder"(Brouns E *et al.* 2012)²³.

EPIDEMIOLOGY

The incidence and prevalence of oral leukoplakia is different in different countries depending on the ethinicity & tobacco habits. Petti S (2003) estimated the prevalence rate of oral leukoplakia in 2003 and observed that it varied between 1.7 to 2.7% in general population²⁴. According to Shafer G. *et al*, 2006, the incidence of the lesion varied from 1.3 to 2.1 per 1000 individuals in different parts of India depending on the types of tobacco habits but the prevalence of the lesion in the country was found to be 17 per 1000 tobacco users(Shafer G *et al*. 2006)²⁵.

ETIO-PATHOGENESIS

The etiology of leukoplakia is considered by most investigators to be varied one. Factors most frequently blamed have been tobacco, alcohol, oral sepsis, local irritation, syphilis, vitamin

endocrine disturbances, galvanism, deficiency, radiation and viral infection. According to review by Mehta et al.1961, pindborg et al.1967, Wahi et al 1970, Peterson et al 1972, Gupta et al 1980, Warnakulasuriya S et al in 2005, the etiology of Oral Leukoplakia is considered as multifactorial, but smoking is appreciated to be the most frequently involved factor. It is much more common among smokers than non smokers 26. Axell T et al in 1994 conducted a study and reported alcohol is thought to be an independent risk factor but definitive data are still lacking (Axéll T et al, 1994)²⁷. Trauma and chronic irritation have also been considered to be important in the etiology of leukoplakia (Shafer et al 2008)²⁸. Many studies have reported the presence of Human Papilloma Virus (HPV) DNA in oral leukoplakias. However, there is not enough evidence to prove any casual association between HPV and the development of oral leukoplakia as published by Feller et al in 2012^{29} .

CLINICAL FEATURES

Study was conducted by Mehta *et al* in 1969, Peterson & Pindborg in 1973, Bhonsle *et al* in 1976, Bancozy *et al* in 1982, Salem *et al* in 1984, Murti *et al* in 1990, Rajendran R in 2004, and they stated that the onset of leukoplakia usually takes place after the age of 30years and resulting in a peak incidence above the age of 50 years³⁰. The gender distribution varies, ranging from a strong male predominance in different parts in India, to almost 1: 1 in the western world (Mehta *et al*.1969, Roed-Peterson and Pindborg in 1973, Bhonsle *et al*.1976, Gupta *et al* 1980, Salem *et al*.1984, Rajendran R *et al*, 2004; Leu *et al*, 2010)³¹.

Various authors like Hirayama *et al* in 1966, Murti *et al* in 1990, Warnakulasuraya *et al* in 2001, Kannan S *et al* in 2005 opined that leukoplakia is commonly seen on lips, buccal mucosa, tongue and gingiva. The site varies with the form of tobacco habit; like in beedi smokers the site is anterior buccal mucosa whereas in patients who chew tobacco the lesion is seen on the posterior buccal mucosa³². Clinical manifestations of oral leukoplakia can take different forms according to the clinical pattern (homogenous or nonhomogenous), distribution or spread of the lesion (focal or disseminated) and location within the oral cavity (Smith CJ *et al*, 2006)³³.

Clinical presentation

Various authors have reported that Oral Leukoplakia has a various clinical appearance which is given below.

- Homogenous Pattern- The homogenous pattern refers to lesions with a regular, smooth, whitish surface and well-defined edges (Figure-3.2). This clinical pattern shows a low risk of long-term malignant transformation (5%) (E. B. Kayalvizhi *et al*, 2016; WHO 1980)³⁴.
- Brouns *et al.* (2013) found that 52.7% had homogeneous leukoplakia and 47.27% cases had non-homogeneous leukoplakia.
- Non homogenous Pattern- The nonhomogenous pattern includes leukoplakias that are associated with an erythematous component (erythroleukoplakia)(Figure-3.3) or a nodular(Figure-3.4), erosive, ulcerated, or verrucous leukoplakia(Figure-3.5) (Silverman *et al.* 1984; Lind P *et al.* 1987;Gupta *et al*; 1989; Reibel J.*et al.* 2003)³⁵.

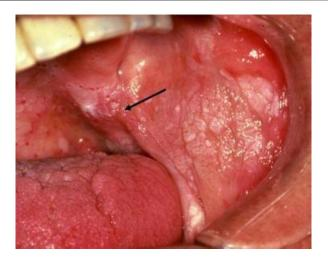

Figure 2.1: Clinical photograph showing the presence of Erythro-Leukoplakia

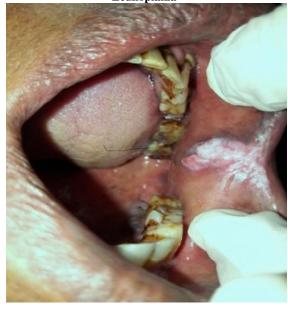

Figure 2.2: clinical photograph showing the presence of Nodular Leukoplakia

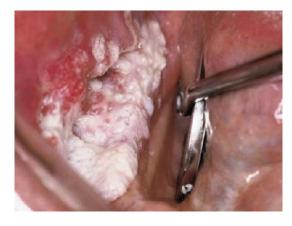

Figure 2.3: Clinical photograph showing the presence of Verrucous Leukoplakia

proliferative verrucous leukoplakia- It is currently considered as an independent entity from the set of leukoplakias which is associated with a higher risk of malignant transformation (Figure-3.6); as many as 80% may become malignant (Pindborg JJ *et al.*1989; Hansen LS *et al.* 1985)³⁶. According to Slootweg and Müller *et al.* (1983), the coexistence or subsequent development of squamous cell carcinoma or

epidermal dysplasia was detected in 63% of a series of 27 patients with proliferative verrucous leukoplakia. Those authors concluded that this variant of leukoplakia is a clear precursor of carcinoma³⁷.

Clinical classification: Others classification of leukoplakia includes³⁸:

-) Mehta *et al* 1971:Homogenous, Ulcerated and Nodular leukoplakia
- WHO in 1980: Homogeneous and Non Homogeneous
- Banoczyin1982: Leukoplakia-simplex, Leukoplakiaverrucosa, Leukoplakiaerosiva.
- WHO in 2002:

Phase I: thin, smooth leukoplakia – better prognosis. Phase II: thick, fissured leukoplakia. PhaseIII: Proliferative verrucous Leukoplakia(PVL)-higher malignant transformation rate.

Phase IV: Erythroleukoplakia- poor prognosis

HISTOPATHOLOGICAL FEATURES

Microscopically Oral leukoplakia(OL) is characterized by hyperkeratotic surface epithelium with or without thickened spinous cell layer (acanthosis). The most striking feature is the presence of varying degrees of epithelial dysplasia characterized by both cellular and nuclear atypia. The sub epithelial fibro vascular connective tissue usually reveals varying degrees of non-specific inflammatory changes. The combination of cellular and architectural changes observed in the gradual transition to malignancy is termed as "Epithelial Dysplasia"

Individual cell alterations found in epithelial dysplasia include the following:

Enlarged Prominent nucleoli
Hyperchromatic nuclei (hyperchromasia)
Nuclear pleomorphism
Altered nuclear cytoplasmic ratio
Increased mitotic activity
Abnormal mitotic index
Multinucleation of cells

Architectural alterations include combinations of the following.

Formation of bulbous rete pegsBasilar hyperplasiaHypercellularity

Altered maturation pattern of keratinocytes (Martorell–calatayud *et al*, clinical dermatology, 2007).

Degree of severity of epithelial dysplasia can be graded into three types:

- Mild epithelial dysplasia -when the architectural disturbances is limited to the lower third of the epithelium with minimal cellular atypia.
- Moderate epithelial dysplasia—when the architectural disturbances extending into the middle third of the epithelium but does not extending upper third of the epithelium in association with marked cellular changes.

Severe epithelial dysplasia – In severe degree dysplasia starts with greater than two-thirds the architectural disturbances of the epithelium associated with marked cellular atypia⁴⁰.

HISTOPATHOLOGICAL GRADING SYSTEMS

Various grading systems of dysplasia are as follows (Prabhu SR $et\ al)^{41}$

- Smith and Pindborg grading system (1969): no dysplasia, mild dysplasia, moderate dysplasia, severe dysplasia.
- Conventional grading system: mild dysplasia, moderate dysplasia, severe dysplasia and carcinoma in situ.
- Ljubljana grading system (Zoedner, 2003): simple hyperplasia, abnormal hyperplasia, atypical hyperplasia, carcinoma in situ.
- WHO system (2005): Mild, Moderate, Severe and carcinoma in situ.

CLINICAL STAGING

A proposal for a modified classification and staging system for oral leukoplakia (OL) was stated by Van der Waal *et al* 2000 in which the size of the leukoplakia and the presence or absence of epithelial dysplasia were taken into account. Altogether four stages are recognized⁴².

(L- Size of leukoplakia)

L1-size of leukoplakia is < 2cm L2 -size of leukoplakia is 2- 4 cm L3-size of leukoplakiais>4cm

Lx- size of leukoplakia is not specified.

(P -Pathology)

PO- No epithelial dysplasia

P1 -Distinct epithelial dysplasia

Px -Dysplasia not specified in pathology report

OLEP Staging System Stage I -L1 PO

Stage II -L2PO

Stage III -L3 PO or L1 L2 PI

Stage IV -L3 P 1

MALIGNANT TRANSFORMATION RATE: Various researches have reported that the rates of malignant transformation of oral leukoplakia range from 0.13 to 17.0% (Mitra S *et al.*2005)⁴³. The estimated overall (mean) malignant transformation rate amounts to 3.5% with a wide range between 0.13%- 34.0% as reported by Warnakulasuriya S *et al.* in 2015⁴⁴.

Management: The main objective in oral leukoplakia's management of care is to detect and to prevent malignant transformation arising in the lesion.. At the first, the ceasing of the risk activities such as smoking is recommended or cessation of tobacco followed by observation of the lesion. Further, the histopathological evaluation is needed in case of advance lesion. The degree of dysplasia will guide the choice of the treatment. Oral leukoplakia presenting low malignant risk (no dysplasia or simple displasia) may be either completely removed or not, and the decision should consider other factors such as location, size and, in the case of smokers, the patient's engagement in smoking cessation⁴⁵. In the presence of moderate or severe epithelial dysplasia, surgical treatment is recommended⁴⁶.

The medical treatment uses local and systemic chemopreventive agents such as vitamin A and systemic beta carotene, lycopene (a carotenoid), local bleomycin, and a mixture of tea used both topically and systemically with a reduced benefit⁴⁷. Other possible choice is an attitude of "wait and see" to keep oral leukoplakia under clinical and histological surveillance with frequent multiple visits and biopsy without other treatment. This follow-up can observe an early malignant transformation of the disease and subsequent specific treatment⁴⁸.

CONCLUSION

Most of the cancers develops from the potentially malignant disorders. It can be prevented if diagnosed at early stages. The role of dental surgeon, Oral Pathologist or general practitioner is important in the early diagnosis when leukoplakia is usually aymptomatic. The proper understanding, diagnosis & differentiating these lesion and thorough knowledge about the potentiality of malignant transformation of these lesion will ensure proper treatment & save a life of patient.

REFERENCES

- Deepa R Nair, Ritesh Pruthy, Uday Pawar, et al Oral cancer: Premalignant conditions and screening - an update; journal of cancer research and therapeutics 2012.vol-8,57-66.
- 2. Gurkan Yardimci, Zekayi Kutlubay, Burhan Engin *et al*.Precancerous lesions of oral mucosa; world j clin cases 2014; 866-872.
- 3. Murti *et al*; oral health consequences of tobacco use, International symposium 1990,90.
- 4. Lee JJ *et al.* Predicting cancer development in oral leukoplakia.10 years of transitional research. Clinical cancer Research2000; 6: 1702-1710.
- 5. Oral and Maxillofacial pathology by Neville. Damn *et al.*3rd edition 2009; 388-397.
- 6. Richard Jordan; p53 gene mutations in sequential oral epithelia dysplasias and squamous cell carcinomas; Journal of oral pathology, 2000; 417-422.
- Tanaka et al, Oral Carcinogenesis and Oral Cancer Chemoprevention: A Review, patholog Res Int. 2016; 2016: 9267585.
- 8. Anita kloss-Brandstatter, Hansi weissensteiner *et al*; validation of next-generation sequencing of entire mitochondrial genomes and the diversity of mitochondrial DNA mutations in OSCC. Plos one 10(8):e0135643.
- 9. Brad W Neville, DDS; Terry A. Day. Oral cancer and precancerous Lesions; Cancer J Clin 2002;52:195-215.
- 10. Ann Gillenwater, Vali papadimitrakopoulouand, Rebecca Richards-kortum; Oral pre- malignancy: New methods of detection and treatment. Curr Oncol Rep.2006 Mar; 8(2):146-154.
- 11. Lucas's pathology of Tumors of the oral tissues.55th edition.1998.229-239.
- 12. Marietta Tan, MD, Jeffrey N. Myers *et al.* Oral Cavity and Oropharyngeal Squamous Cell Carcinoma Genomics; Otolaryngol Clin North Amr; 2013.545-566.
- 13. Nishant *et al.* Exome Sequencing of Head and Neck Squamous Cell Carcinoma Reveals Inactivating Mutations in *NOTCH1*; Science. 2011 Aug 26; 333(6046): 1154–1157.

- 14. Levine AJ *et al.* Allele specific p53 mutation reactivation, cancer cell 2012 May 15;21(5):614-25. doi: 10.1016/j.ccr.2012.03.042.
- 15. Chakroborty B. *et al.* Relationship among tobacco habits, human papilloma virus infection, p53 polymorphism/mutation and risk of OSCC.jr. of oral pathology,2014.
- 16. Nighat ara *et al.* Frequency of p53 Gene Mutation and Protein Expression in Oral Squamous Cell Carcinoma. Jr of college of medicine and surgery 2014.
- 17. Text book of Ten Cates oral histology 5th edition, 1998; 345.
- 18. Christopher squier *et al.* text book of human oral mucosa, 2011.
- 19. University of Michigan Health-System, Learning Resource Center at http://histology.med.umich.edu/node.
- Kramer IR, Lucas RB, Pindborg JJ, et al. Definition of leukoplakia and related lesions: an aid to studies on oral precancer, Oral. Surg. Oral. Med. Oral. Pathol. 1978;46:518–39.
- 21. Sugar L, Banoczy J. Followup Studies in Oral Leukoplakia; Bull. Org. mond. Sante. 1969;41:289–293.
- 22. Kayalvizhi E. B. *et al*, oral leukoplakia review and update, Journal of Medicine, Radiology, Pathology & Surgery 2016, 2, 18–22).
- Warnakulasuriya S, Johnson NW, Van der Waal I. Nomenclature and classification of potentially malignant disorders of the oral mucosa. J Oral Pathol Med. 2007; 36:575–80.
- 24. Brouns E, Baart JA, Bloemena E, *et al.* The relevance of uniform reporting in oral leukoplakia:Definition, certainty factor and staging based on experience with 275 patients. Med Oral Patol Oral Cir Bucal. 2012:18756–18756.
- 25. Petti S. Pooled estimate of world leukoplakia prevalence: a systematic review. Oral Oncol. 2003;39:770–780.
- 26. Shafer G. et al. Benign and Malignant tumors of the oral cavity. Shafer's Text book of Oral Pathology. Edited by R. Rajendran et al. published by Elsevier; 5th ed 2006; 121-128.
- 27. Mehta *et al.*1961, pindborg *et al.*1967, Wahi *et al.* 1970, Peterson *et al.* 1972, Gupta *et al.* 1980, Warnakulasuriya S, Johnson NW, Van der Waal I. Nomenclature and classification of potentially malignant disorders of the oral mucosa. J Oral Pathol Med, 2005; 36:575–80.
- 28. Axéll T, Pindborg JJ, Smith CJ, *et al.* Oral white lesions with special reference to precancerous and tobacco- related lesions: conclusions of an international symposium held in Uppsala, Sweden, May 18-21 1994. International Collaborative Group on Oral White Lesions. J Oral Pathol Med. 1996; 25:49–54.
- 29. Shafer et al, text book of oral pathology 2008.
- 30. Feller and J. Lemmer, "Oral Leukoplakia as It Relates to HPV Infection: A Review," International Journal of Dentistry, vol. 2012, Article ID 540561, 7 pages, 2012. doi:10.1155/2012/540561.
- 31. Mehta *et al.*1969, Roed-Peterson and Pindborg in 1973, Bhonsle *et al.*1976, Gupta *et al.*1980, Salem *et al.*1984, Rajendran R *et al.* 2004;,Rajendran R *et al.* Oral leukoplakia Compilation of facts and figures. J Oral Maxillofac Pathol 2004;8:5868.
- 32. Kannan S, Expression of p53 in leukoplakia and squamous cell carcinoma of the oral mucosa: correlation with expression of Ki67 J Clin Pathol: Mol Pathol 2005.49:M170-75
- 33. Smith CJ *et al*, Oral white lesions with special reference to precancerous and tobacco related lesions: International

- Collaborative Group on Oral White Lesions. J Oral Pathol Med. 2006; 25:49-54Expression of p53 in leukoplakia and squamous cell carcinoma of the oral mucosa: correlation with expression of Ki67
- 34. Kayalvizhi B. *et al*, oral leukoplakia review and update, Journal of Medicine, Radiology, Pathology & Surgery 2016, 2, 18–22; WHO 1980.
- 35. Silverman *et al.* 1984;53:563-8.Lind PO. Malignant transformation in oral leucoplakia. Scand J Dent Res. 1987;95:449-55.,Gupta *et al*; An epidemiologic assessment of cancer risk in oral precancerous lesions in India with special reference to nodular leukoplakia. Cancer. 1989;63:2247-52, Reibel J.*et al*. Crit Rev Oral Biol Med. 2003;14:47-62).
- 36. Gupta PC, Bhonsle RB, Murti PR, Daftary DK, Mehta FS, Pindborg JJ,1989;63:2247- 52.Hansen LS, Olson JA, Silverman SJ. Proliferative verrucous leukoplakia. A long-term study of thirty patients. Oral Surg Oral Med Oral Pathol Oral Radiol Endod. 1985;60:285-98
- Slootweg P J, Müller H. Verrucous hyperplasia or verrucous carcinoma. An analysis of 27 patients. J Maxillofac Surg.1983; 11:13.
- 38. Pindborg JJ, Reichart PA, Smith CJ *et al.* Histological typing of oral mucosa. 2nd ed. Berlin. Springer.
- 39. Oral and maxillofacial pathology. 2nd ed. Missouri. Mosby Elsevier1997; 400-02.Oral and Maxillofacial Pathology by Neville.Damn *et al.* Shafer's Text book of Oral Pathology. Edited by R. Rajendran *et al*; published by Elsevier. 5thed 2006; 121- 128.Sapp, Eversole, Wysocki. 3rd edition 2009; 388-397,Shafer G. *et al.* Benign and Malignant tumors of the oral cavity).
- 40. WHO 2005; Van der wal et al, 2013.
- 41. Prabhu SR, Johnson *et al* .Oral Diseases in the Tropics.1993; pg 429-443)

- 42. Van der Waal I. Potentially malignant disorders of the oral and oropharyngeal mucosa; terminology, classification and present concepts of management. Oral oncol. 2009; 45: 317-323.
- 43. Mitra S et al., int journal of cancer, 2005.
- 44. Warnakulasuriya, S. Ariyawardana, A J Oral Pathol Med, 2015, VoL 45,Issue- 3.
- 45. Eric J *et al* 2003; pathogenesis and progression of OSCC of the Head & Neck. In "cancer of Head and Neck"; edited by Jeffery.
- 46. Napier SS, Speight PM. Natural history of potentially malignant oral lesions and conditions: an overview of the literature. *J Oral Pathol Med.* 2008;37:1–10. [PubMed] [Google Scholar].
- 47. Brouns E, Baart JA, Bloemena E, *et al*. The relevance of uniform reporting in oral leukoplakia: Definition, certainty factor and staging based on experience with 275 patients. *Med Oral Patol Oral Cir Bucal*. 2012:18756–18756. [PMC free article] [PubMed] [Google Scholar].
- 48. Lodi G, Porter S. Management of potentially malignant disorders: evidence and critique. *J Oral Pathol Med.* 2008;37:63–69.
- 49. Lodi G, Porter S. Management of potentially malignant disorders: evidence and critique. *J Oral Pathol Med*. 2008;37:63–69. [PubMed].
