



International Journal of Current Research Vol. 10, Issue, 05, pp.69486-69488, May, 2018

## **CASE STUDY**

## **RANULA - A CASE REPORT**

# \*Dr. Kalpana Sinsinbar

Dental Surgeon at Burhani Hospital Surat Gujarat.

### ARTICLE INFO

#### Article History:

Received 15<sup>th</sup> February, 2018 Received in revised form 20<sup>th</sup> March, 2018 Accepted 10<sup>th</sup> April, 2018 Published online 30<sup>th</sup> May, 2018

#### Key words:

Ranula, Mucocele, Mucous retention cyst, Mucous Extravasation, Enucleation, Marsupilization.

### **ABSTRACT**

Ranula is a non-cancerous cyst like space in mouth that contains mucus; usually caused by obstruction of a salivary gland. The term ranula is derived from Latin word "Rana" meaning frog, as the swelling may resemble a frog's translucent under belly. It occurs usually in the floor of the mouth.

### Clinical types of ranula-

- The simple ranula-it has an epithelial lining
- The plunging ranula-it is an extravastion pseudocyst.

#### \*Corresponding author:

Copyright © 2018, Kalpana Sinsinbar. This is an open access article distributed under the Creative Commons Attribution License, which permits unrestricted use, distribution, and reproduction in any medium, provided the original work is properly cited.

Citation: Dr. Kalpana Sinsinbar. 2018. "Ranula – a case report", International Journal of Current Research, 10, (05), 69486-69488.

## **INTRODUCTION**

RANULA was first described by Hippocrates. Formation of the ranula is due to rupture of the excretory duct which is followed by extravasation and salivary accumulation into surrounding tissues leading to formation of a pseudocyst that is deficient of epithelial lining. It appears as soft, dome-shaped, fluctuant swelling with varying sizes and sometimes may have a bluish hue.

### Etiology

- Trauma and ductal obstruction
- Sialolith-represents precipitation of calcium salts around the central nidus of cellular debris.

## Appearance and incidence

- Often appears as a painless and clear or bluish color growth or mass
- Sizes may vary; fluctuant ,freely movable and nontender
- They are most common in the 2<sup>nd</sup>-3<sup>rd</sup> decade of life and more often in females.

• Usually, the lesion forms to one-side of the lingual frenum; however if the lesion extends deep into the soft tissue; it can cross the midline.

## **Pathophysiology**

The pathophysiology involved in extravasation is hypertension in the duct due to obstruction leading to acinar rupture in the salivary gland and then extravasation of mucus. The initial stage is a traumatic rupture of the excretory duct and 2<sup>nd</sup> stage is extravasation and subsequent accumulation of saliva within the tissue.

## Histopathology & aspiration cytology

- Shows non-keratinising stratified squamous epithelium with a fibrous capsule having central pooling of mucin along with mucinophages following H&E Staining.
- Aspiration cytology reveals mucin with muciphages and biochemical analysis will show increase in amylase and protein content. This is diagnostic of salivary gland involvement.

### **Treatment**

• A variety of surgical procedures have been tried in numerous cases ranging from incision and

# Ranula and its resemblance with frog belly

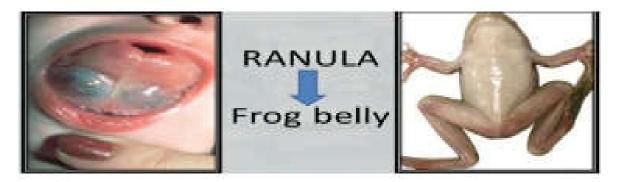

Variable factors and it's incidence of ranula and it's types

Variable	Number of patients (n=112)
Gender (%)	
Male:female	37:75 (33 <del>:6</del> 7)
Age (mean ± SD, years)	27 ± 17
Diagnosis (%)	
Simple ramula	94 (83.9)
Plunging ranula	18 (16.1)
Extent of surgery (%)	
Simple cyst excision	23 (20)
Excision of cyst with sublingual gland	89 (80)

# Pre-operative view of intraoral ranula in patient's mouth

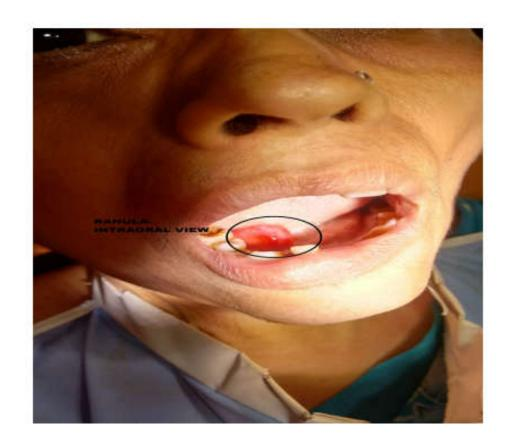

### Post operative view

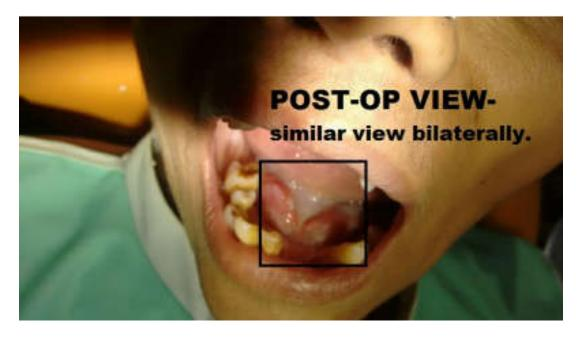

drainage,marsupilization, marsupilization with packing, excision of ranula, sclerotherapy with OK-432 {PICIBANIL} and excision of the salivary gland.

 The recurrence rate varies; according to the procedure performed.

### Case Report

A 48 years old female came to dental department, with the chief complaint of swelling in floor of the mouth since 2-3 months. History of subsiding of swelling alongwith frequent recurrence was given by the patient. On clinical examination, a diffuse swelling measuring about 1.5 cms in diameter in right submandibular triangle was evident. Swelling was nontender, soft, fluctuant, movable with no localized temperature. While swallowing swelling was moving with no discoloration of overlying mucous membrane. Oral hygiene of patient was poor with Grade II Mobile lower incisors. On aspiration, a viscous clear fluid was aspirated with similar appearance like saliva.

## Conclusion

Complete excision of salivary gland is the most effective treatment of ranula, it's a complex procedure and involves risk of injury to nerves and other anatomic entities nearby. Hence marsupilation is suitable and effective treatment of intraoral ranula. Low-level Laser Therapy is most effective for a painless and better healed tissues.

**Surgical procedure:** Under local anaesthesia, an intra-oral incision was made in the floor of the mouth on the right side; deroofing of the cystic lesion was performed with packing the entire pseudocycstic cavity with betadiene soaked gauze with pressure dressing to avoid post-op swelling. Layered closure was done using 3.0 VICRYL SILK SUTURE, to prevent any collection in the dead

## **REFERENCES**

2nd edition, Manipal manual of surgery with clinical methods for dental students, Page 235-236.

2nd edition, Textbook of Oral and Maxillofacial Surgery-Neelima Anil Malik Page -524.

Giant plunging Ranula a case report, Imaging science in dentistry published online 2013 March 11, DOI 10.5624/issue .2013.43.1.55.

Harrison JD Modern management and pathophysiology of Ranula: literature review.HeadNeck-2010; 32:1310-1320 Textbook of Oral and Maxillofacial Surgery-Balaji, page 359.

\*\*\*\*\*