

Available online at http://www.journalcra.com

International Journal of Current Research Vol. 9, Issue, 10, pp.59891-59894, October, 2017 INTERNATIONAL JOURNAL OF CURRENT RESEARCH

# **CASE STUDY**

## DESMOPLASTIC AMELOBLASTOMA

## <sup>1</sup>Dr. S. Padmashree, \*,<sup>2</sup>Dr. Jyotsna, T. R., <sup>3</sup>Dr. Shilpa Padar Shastry and <sup>4</sup>Dr. Naveen Kumar, N.

<sup>1</sup>Head of the Department, Oral Medicine & Radiology, Vydehi Institute of Dental Sciences, Nallurahalli (P.O), Whitefield, Bangalore, Pin code: 560066

<sup>2</sup>Post Graduate Student, Oral Medicine & Radiology, Vydehi Institute of Dental Sciences, Nallurahalli (P.O), Whitefield, Bangalore, Pin code: 560066

<sup>3</sup>Senior Lecturer, Oral Medicine & Radiology, Vydehi Institute of Dental Sciences, Nallurahalli (P.O), Whitefield, Bangalore, Pin code: 560066

<sup>4</sup>Lecturer, Oral Medicine & Radiology, Vydehi Institute of Dental Sciences, Nallurahalli (P.O), Whitefield, Bangalore, Pin code: 560066

ARTICLE INFO	ABSTRACT
Article History: Received 20 <sup>th</sup> July, 2017 Received in revised form 22 <sup>nd</sup> August, 2017 Accepted 08 <sup>th</sup> September, 2017 Published online 31 <sup>st</sup> October, 2017	Ameloblastoma is a benign odontogenic tumour of epithelial origin that exhibits a locally aggressive behaviour with a high level of recurrence. Among the variants of ameloblastoma, desmoplastic ameloblastoma is a rare and unique entity which is characterized by marked stromal desmoplasia. Until now only 150 cases of desmoplastic ameloblastoma have been reported worldwide. Among them only one case had been reported with multiple intraoral swellings. Hence we report a rare case of 36 year old female patient, presenting with multiple swellings in the lower jaw which was diagnosed as desmoplastic ameloblastoma by correlating the clinical, radiological and histological findings. The present case deserves a special attention because of its unfamiliar appearance & potentially aggressive behaviour.
Key words:	
Desmoplastic ameloblastoma, Honey comb appearance, Stromal desmoplasia.	

*Copyright©2017, Dr. Padmashree et al.* This is an open access article distributed under the Creative Commons Attribution License, which permits unrestricted use, distribution, and reproduction in any medium, provided the original work is properly cited.

Citation: Dr. S. Padmashree, Dr. Jyotsna, T. R., Dr. Shilpa Padar Shastry and Dr. Naveen Kumar, N. 2017. "Desmoplastic ameloblastoma", International Journal of Current Research, 9, (10), 59891-59894.

## **INTRODUCTION**

Ameloblastoma is a benign odontogenic tumour of epithelial origin that exhibits a locally aggressive behaviour and has high local infiltrative growth potential. (Figueiredo et al., 2014; 2016) al., Clinically and Imran et pathologically ameloblastoma is classified into different variants. Among that, Desmoplastic Ameloblastoma (DA) deserves a unique position as it can be addressed as the rarest variant which has an incidence of only 0.9-12.1 %. (Appaji Athota et al., 2009) Desmoplastic ameloblastoma differs strikingly from the other forms of ameloblastoma in its anatomical location, morphology and radiographic appearance. (Sheikh et al., 2011) Eversole pioneered the report on three cases of desmoplastic ameloblastoma for the first time in the English literature in 1984 and called it as an 'ameloblastoma with pronounced desmoplasia'. (Sharma Lamichhane et al., 2016) However, more studies on this unusual variant, characterized by extensive stromal dysplasia were done by Takigawa et al. and Uji et al.

\*Corresponding author: Dr. Jyotsna, T. R.

Post Graduate Student, Oral Medicine & Radiology, Vydehi Institute of Dental Sciences, Nallurahalli (P.O), Whitefield, Bangalore, Pin code: 560066.

(Appaji Athota et al., 2009) In 2005, World Health Organization (WHO) categorized it as a distinct variant of ameloblastoma and was included in the classification of odontogenic it has conspicuous tumours as clinicoradiographical and pathological features. (Joshi et al., 2014) In 2017, WHO again reclassified under pathological entity. (Wright and Vered, 2017) Desmoplastic ameloblastoma has a low occurrence rate and is characterized by marked stromal desmoplasia. (Desai et al., 2006) Clinically, the most common presenting symptom of these patients is the painless swelling of the jaw. (Savithri et al., 2013) In anatomical location Desmoplastic Ameloblastoma has revealed predilection towards the anterior region of either maxilla or mandible. (Majumdar et al., 2014) These distinctive features of desmoplastic ameloblastoma make the diagnosis variable when compared to that of conventional ameloblastoma. Till date, only 150 cases of desmoplastic ameloblastoma had been reported and among that only 1 case had been reported with multiple swellings (Acharya et al., 2011). Hence, hereby we report a rare and unique case of desmoplastic ameloblastoma, with multiple swellings of the mandible.

### Case report

A 36 year female patient came to the dental Out Patient Department of Vydehi Institute of Dental Sciences, Oral Medicine and Radiology Department, with a chief complaint of swelling in the lower front teeth region since 1 year and left back teeth region since 6 months. History of two painless swellings revealed a slow progressive nature. Both the swellings progressed to a size which caused the occlusal derangement. On general physical examination the patient was moderately built and nourished and all the vital signs were within the normal limits. On extra oral examination no abnormal findings were detected. On intraoral examination multiple swellings were seen in the lingual aspect of 31 to 36 region (Figure 1), labial aspect 34 to 42 region (Figure 2), and in the buccal aspect of 35 to 37 region (Figure 3). On palpation all the swellings were bony hard in consistency and non tender. Obliteration of lower labial vestibule, left lower buccal vestibule and lingual sulcus was present. Additionally the displacement of 33, 34, and 35 was also present. Based on the history and clinical findings, a diagnosis of multiple osteomas was given. As there is incidence of multiple swellings and the lesion crosses the midline, central giant cell granuloma was differential diagnosis. considered as the Digital orthopantomograph revealed a multilocular osteolytic lesion extending from the mesial root of 36 to 44 region (Figure 4). Predominant honey comb appearance was noted on the periapical region of 33, 34, 35, 36.Displacement of the roots of 33, 34, 35, 36 present with resorption of 34 and 35. Thinning of the inferior cortex of the mandible was also seen. Cone Beam Computed Tomography (CBCT) of mandible revealed a predominant osteolytic lesion extending from 36 to 44 region which is about 19.7mm (anteroposteriorly) and 45.8mm (mesiodistally). The expansion of buccal, labial and lingual cortical plates seen, with thinning and perforation. (Figure 5) The CBCT coronal section shows honey comb appearance in the periapical region of 34, 35 and 36. (Figure 6) The sagital section revealed the root resorption in relation to 34 and 35. The excision of the lesion was done under general anaesthesia and histopathological evaluation was carried out. Histological evaluation revealed the presence of bizarrely shaped islands of dense stroma. Compression of the islands of odontogenic epithelial cells by the surrounding dense collagen was also noted. The enormous compression of stroma caused destruction of the morphology of sellate reticulum. (Figure 7) All these findings pave the path for the final diagnosis of Desmoplastic ameloblastoma.

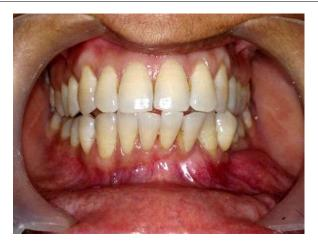

Fig.2. Swelling in the labial aspect of lower anteriors

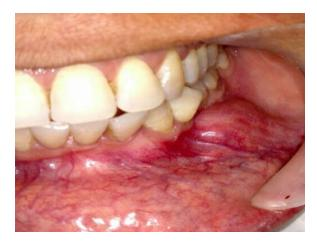

Fig.3. Swelling in the lower left buccal vestibule

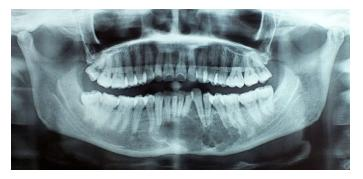

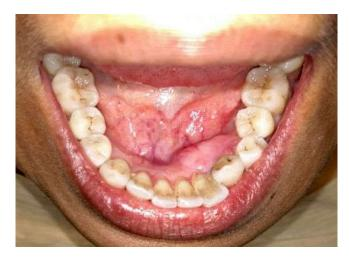

Fig.1. Swelling in the lingual aspect of lower anteriors

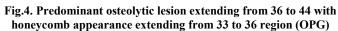

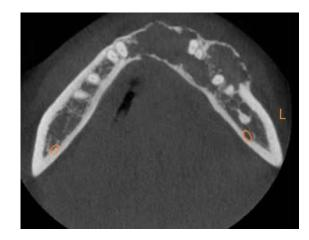

Fig.5. Expansion and perforation of buccal, labial and lingual cortical plates (CBCT axial section)

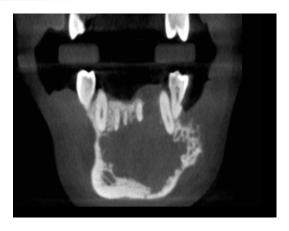

Fig.6. Honey comb appearance (CBCT coronal section)

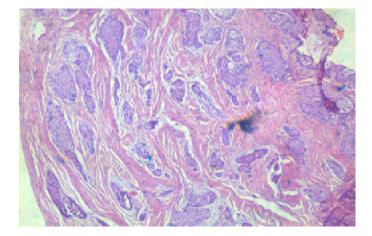

Fig.7. Bizarrely shaped islands and cords of odontogenic epithelium of varying sizes embedded in a desmoplastic connective tissue stroma

### DISCUSSION

Ameloblastomas are benign, locally aggressive, polymorphic neoplasm's which are characterised by high level of recurrence. Based on the behavioural pattern, anatomical location, histological features and radiographic appearance, Leon Barnes has categorized ameloblastoma into four types. They are solid (multicystic), unicystic, desmoplastic and peripheral varieties. (Shashikanth et al., 2007) Marked stromal desmoplasia highlights the uniqueness of desmoplastic ameloblastoma. (Kamala Rawson et al., 2010) The etiology of Desmoplastic Ameloblastoma is said to be that develops from the periodontal membrane of the related tooth. It has been also revealed that it is developed from epithelial rests of Malassez in the periodontal membrane. (Katsura et al., 2011) Unlike the other variants of ameloblastoma, Desmoplastic ameloblastoma shows strong proclivity towards the maxillary and mandibular anterior jaw region (Sharma Lamichhane et al., 2016). According to a study done by Kezler et al, there were 83% of cases in which mandible was involved and 17% cases in which maxilla were involved (Desai et al., 2006). Japanese being the most commonly affected, highest incidence is seen in 3rd and 5th decade of life. (Desai et al., 2006) The age of occurrence ranges from 17 to 70 years, with a mean of 42.3 years. Painless swelling of the jaw is the first common presenting symptom which is accompanied by the displacement of the teeth. (Sharma Lamichhane et al., 2016) Root resorption can be also appreciated in few cases. The tumour size varies between 1.0 to 8.5 cm in diameter. (Belgaumi et al., 2013) In our case, the lesion involved the anterior mandible favoured the literature,

but, the presence of another swelling posterior was an odd factor. The clinical presentation like painless swellings with the displacement of the teeth was similar. Desmoplastic ameloblastoma occurring in the maxilla is more aggressive than that of mandible because maxilla has only a thin cortical bone which forms a weak barrier that favours the dissemination of tumours. (Sharma Lamichhane et al., 2016) Hence desmoplastic ameloblastoma occurring in the maxilla spreads rapidly than that of mandible. However, according to Yoshimura et al. Desmoplastic Ameloblastomas are generally smaller than other ameloblastoma because the immense amount of collagen fibers restricts the enormous growth of the lesion. (Kato et al., 2011) The radiological manifestations of localized desmoplastic ameloblastoma are irregular multilocular radiolucency with indistinct borders, a mottled, radiopaque/radiolucent appearance with ill defined margins or a massive expansile osteolytic lesion with honeycomb, mottled or multilocular appearance. (Savithri et al., 2013) In our case, radiographs revealed the features of massive expansile lesion with honeycomb appearance which caused the resorption of the roots and displacement of the teeth.

Majority of ameloblastomas manifests as radiolucency radiologically, but in about 50% of Desmoplastic Ameloblastoma cases, a mixture of radiolucency and radiopacity is seen. (Kato et al., 2011) This is because of the fact that when desmoplastic ameloblastoma infiltrates the bone marrow spaces, original non metaplastic bone remnants remains in the tumour tissue, and contributes the formation of mixed radiographic appearance. (Imran et al., 2016) Other concept that prevails is osseous metaplasia that occurs in stroma. The usual microscopic features are extensive stromal desmoplasia with abundance of collagen, moderate amount of cellular connective tissue, bizarre islands of epithelial component, peripheral layer with cuboidal cells and occasionally hyperchromatic, whorls of spindle-shaped or squamous epithelial cells in the central region. (Sharma Lamichhane et al., 2016) Some of the positive variations that has been reported associated with the immunohistochemical studies of Desmoplastic Ameloblastoma tumour cells are variable expression of S-100 protein and desmin, increased expression of caspase-3 and Fas(cell surface receptor protein of tumour necrosis factor receptor family), increased expression of p63 and decreased expression of cytokeratin. (Savithri et al., 2013) The usual treatment of choice for the cases of desmoplastic ameloblastoma is resection with safety margin of 1 cm of bone beyond the radiographic margin. (Sharma Lamichhane et al., 2016) Sparing of 1cm of normal bone is recommended because there is absence of capsule in these tumours and the cells infiltrate between the trabeculae of the cancellous bone leaving them intact for some time. In a study with analysis of 34 mandibular ameloblastoma by Marx and others, it has been found that the tumour extended 2.3-8.0 mm beyond the radiographic margin. (Pillai et al., 2004) This is one of the reasons for inconspicuous radiographic margins and increased recurrence rate even after curettage. Providing a good treatment strategy with a good prognosis and without a recurrence should be the aim of each dental surgeon who goes through such tumours. Because of the rarity of such tumours and limited understanding in the biological behaviour, the treatment becomes a challenge for each surgeon. Lack of capsule and precise limit may be one of the reasons for the recurrence in Desmoplastic Ameloblastoma. Hence, the recommend treatment for the same is resection by sparing a safety margin of 1cm of normal bone.

#### Conclusion

Desmoplastic ameloblastoma have a unique clinicoradiographic and histological characteristic compared to the other conventional ameloblastomas. Cases with rarity will always causes diagnostic dilemma among the dental professionals. A successive diagnosis can be made by having a thorough knowledge about such rare variants and utilising the exact advanced radiographic imaging technique like CBCT. As desmoplastic ameloblastoma have high recurrence rate, more consideration has to be given during its surgical phase also.

#### REFERENCES

- Acharya S, Koneru A, Channappa NK, Krishnapillai R. 2011. Diverse growth patterns in an intraosseous ameloblastoma: a case report. *Chin J Dent Res.*, 14(1): 67-70
- Appaji Athota, V. Nagalaxmi, D. B. Gandhi Babu, D. Nagabhushana, Shaik Mohd Asif, 2009. Desmoplastic ameloblastoma in the anterior mandible crossing the midline: A rare variant. *Journal of Indian Academy of Oral Medicine and Radiology*, 21(3):134-138
- Belgaumi UI, Sundaresh KJ, Varma S, Mallikarjuna R. 2013. Desmoplastic ameloblastoma: a rare odontogenic neoplasm with unusual radiographic and histomorphological presentation. *BMJ Case Rep.*, 2(10):2013–009079.
- Desai H, Sood R, Shah R, Cawda J, Pandya H. 2006. Desmoplastic ameloblastoma : Report of a unique case and review of literature. *Indian J Dent Res.*, 17:45-9
- Figueiredo NR, Dinkar AD, Meena M, Satoskar S, Khorate M. 2014. Ameloblastoma: A clinicoradiographic and histopathologic correlation of 11 cases seen in Goa during 2008-2012. Contemporary Clinical Dentistry, 5(2):160-165.
- Imran A, Kumar SA, Sriram and Kumar SM. 2016. "Desmoplastic ameloblastoma". CHRISMED J Health Res., 3:79-82.
- Joshi PS, Golgire S, Majati S. 2014. Hybrid desmoplastic ameloblastoma: A case report of rare entity and review of literature. J Dent Allied Sci., 3:47-52.

- Kamala Rawson. TS Bastian, Siva B, Mamta Sharma, 2010. A case of desmoplastic ameloblastoma of anterior maxilla. *Journal of Indian Academy of Oral Medicine and Radiology*, 22(1):60-62
- Kato H, Nomura J, Matsumura Y, Tagawa T. 2011. A case of desmoplastic ameloblastoma occupying maxillary sinus. *Contemporary Clinical Dentistry*, 2(3):234-236.
- Katsura K, Maruyama S, Suzuki M, Saku T, Takagi R, Hayashi T. 2011. A case of desmoplastic ameloblastoma arising in the maxillary alveolus: the origin and time-course changes in the early stage of tumour development observed on dental radiographs. *Dentomaxillofacial Radiology*, 40(2):126-129.
- Majumdar S, Uppala D, Kotina S, Veera SK, Boddepalli R. 2014. Desmoplastic ameloblastoma. *Int J Appl Basic Med Res.*, 4(Suppl 1):S53–S55.
- Pillai, Ongole, Ahsan, Radhakrishnan, Pai. 2004 Recurrent Desmoplastic Ameloblastoma of the Maxilla: A Case Report. J Can Dent Assoc., 70(2):100–4
- Savithri V, Janardhanan M, Suresh R, Kumar, R.V. 2013. Desmoplastic ameloblastoma with osteoplasia: Review of literature with a case report. Journal of Oral and Maxillofacial Pathology : JOMFP, 17(2):298-301.
- Sharma Lamichhane N, Liu Q, Sun H, Zhang W. 2016. A case report on desmoplastic ameloblastoma of anterior mandible. *BMC Research Notes*, 9:171.
- Shashikanth MC, Neetha MC, Ali IM, Shambulingappa P. 2007. Desmoplastic ameloblastoma in the maxilla: A case report and review of literature. *IndianJDentRes.*, 18:214-7.
- Sheikh S, Pallagatti S, Singla I, Kalucha A. 2011. Desmoplastic Ameloblastoma: A Case Report. Journal of Dental Research, Dental Clinics, Dental Prospects, 5(1):27-32.
- Wright JM. and Vered M. 2017. Update from the 4<sup>th</sup> edition of the World Health Organisation Classification of head and neck tumours:odontogenic and maxillofacialbone tumours. *Head Neck Pathol.*, 11:68-77.

\*\*\*\*\*\*