

Available online at http://www.journalcra.com

International Journal of Current Research Vol. 8, Issue, 12, pp.43739-43742, December, 2016 INTERNATIONAL JOURNAL OF CURRENT RESEARCH

CASE STUDY

DESMOPLASTIC (HYBRID) AMELOBLASTOMA- AN ENIGMA

^{*,1}Dr. Sarika Kapila, ²Dr. Tejinder Kaur, ²Dr. Yashmeet Kaur, ²Dr. Ramandeep Singh Bhullar and ²Dr. Amit Dhawan

¹Department of Oral Surgery, Sri Guru Ram Das Inst of Dental Sciences, Amritsar ²Sri Guru Ram Das Inst of Dental Sciences, Amritsar

ARTICLE INFO

ABSTRACT

Article History: Received 15th September, 2016 Received in revised form 10th October, 2016 Accepted 29th November, 2016 Published online 30th December, 2016

Key words:

Desmoplastic Ameloblastoma, Conservative Management, Collison Tumour. Ameloblastoma is the most commonly encountered clinically significant odontogenic tumour and its incidence appears to equal or exceed the combined incidence of all other odontogenic tumours exclusive of odontomas. Various histopathologic subtypes of ameloblastomas are recognised: follicular, acanthomatous, granular cell, basal cell, desmoplastic, plexiform and unicystic 1. Most tumours are found to be composed purely of one histopathologic subtype but sometimes mixtures of different patterns can be observed. The desmoplastic variety was first observed as a distinct variant of ameloblastoma by Eversole *et al* in 1984 with a marked predilection to occur in the anterior-premolar region, distinctive histologic features and radiologic characters mimicking benign fibro-osseous lesions 2. We report a unique case of a hybrid ameloblastoma containing both desmoplastic and plexiform histology with unusual clinical and radiological presentation.

Copyright©2016, Sarika Kapila et al. This is an open access article distributed under the Creative Commons Attribution License, which permits unrestricted use, distribution, and reproduction in any medium, provided the original work is properly cited.

Citation: Dr. Sarika Kapila, Dr. Tejinder Kaur, Dr. Yashmeet Kaur, Dr. Ramandeep Singh Bhullar and Dr. Amit Dhawan, 2016. "Desmoplastic (Hybrid) ameloblastoma- An enigma", *International Journal of Current Research*, 8, (12), 43739-43742.

INTRODUCTION

Ameloblastoma is the most commonly encountered clinically significant odontogenic tumour and its incidence appears to equal or exceed the combined incidence of all other odontogenic tumours exclusive of odontomas. Various histopathologic subtypes of ameloblastomas are recognised: follicular, acanthomatous, granular cell, basal cell, desmoplastic, plexiform and unicystic (Waldron et al., 1987). Most tumours are found to be composed purely of one histopathologic subtype but sometimes mixtures of different patterns can be observed. The desmoplastic variety was first observed as a distinct variant of ameloblastoma by Eversole et al in 1984 with a marked predilection to occur in the anteriorpremolar region, distinctive histologic features and radiologic characters mimicking benign fibro-osseous lesions (Eversole et al., 1984). We report a unique case of a hybrid ameloblastoma containing both desmoplastic and plexiform histology with unusual clinical and radiological presentation.

Case report

A male patient aged 23 years reported to the Department of Oral and Maxillofacial Surgery with a history of progressive

*Corresponding author: Dr. Sarika Kapila,

Department of Oral Surgery, Sri Guru Ram Das Inst of Dental Sciences, Amritsar

swelling and mild associated pain on the right side of the face since 6 months. The swelling measured around 4x3 cms, obliterated the right lower vestibule and extended from right lower canine to the distal of 2^{nd} molar. The swelling was firm and mildly tender on palpation. The overlying mucosa was normal in colour and consistency. There was mobility and mild displacement of the right lower premolars and second molar. There was no paresthesia present on the right side of the mandible. On radiographic examination, the orthopantomogram revealed a mixed radiopaque-radiolucent lesion present in the region of the right first and second molars which gradually merged with a well circumscribed unilocular radiolucency present in the premolar region. Root resorption was evident in the premolars. The lower border of the mandible was intact. Computed tomography demonstrated an expansile multiloculated lesion in the right body region of the mandible measuring approximately 4cms x2.8cmsx1.5cms. Aspiration from the anterior part of the lesion yielded a turbid brown fluid whereas no fluid was aspirated from the posterior aspect of the lesion, which led to the tentative diagnosis of benign tumour with cyst formation. Incisional biopsy from the lesion provided the provisional diagnosis of plexiform ameloblastoma. All laboratory investigations were carried out and were found to be within normal limits before the surgical procedure. The patient refused to give his consent for resection as is the accepted treatment, hence it was decided to follow a conservative treatment option. Taking into consideration the

young age of the patient and the fact that the patient was explained the need for long follow up and second surgery in case of recurrence, complete surgical excision of the lesion was done followed by peripheral ostectomy to obtain healthy bony margins. Lingual plate was intact and bony curettage was carried out for it. Chemical cauterization was done with Carnoy's solution as an additional measure to prevent recurrence. The associated premolars and second molar were also extracted. Surgical wound was packed with Iodoform gauze subsequently till the wound healing was complete.

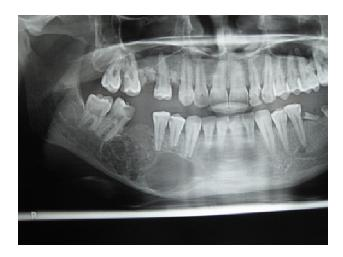

Fig.1. Orthopantomogram showing the extent of the ameloblastoma

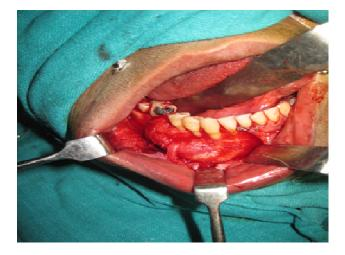

Fig.2. Intraoperative picture showing clinical extent of the lesion

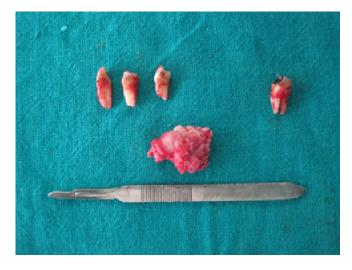

Fig.4. Tumour mass and resorption of roots of involved posteriors

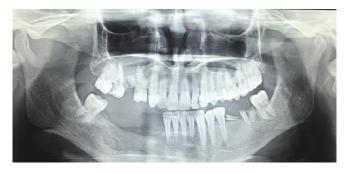

Fig.5. 3 yrs post op OPG showing excellent healing on the right side of the mandible

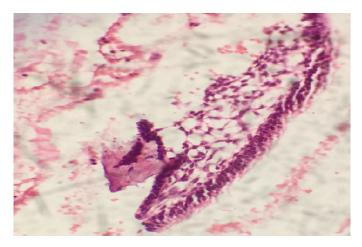

Fig. 6. Magnification 40x- showing tall columnar ameloblasts and stellate reticulum

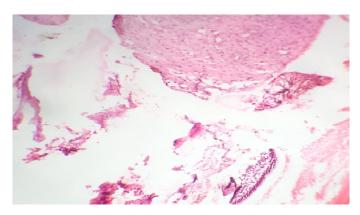

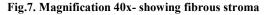

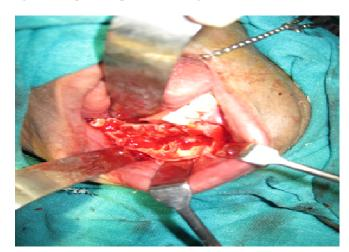

Fig.3. Excision of tumour with lingual plate intact

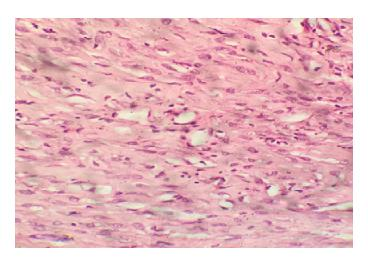

Fig.8. Desmoplastic component

Follow up at the end of one year demonstrated uneventful healing and no signs of recurrence were seen till 4years postoperatively.

Microscopic examination: The sections processed for examination showed hybrid morphology. At one end were cystic spaces in which were projecting nodes of ameloblastoma arising from the cystic lining into the lumen of the cyst completely filling it, suggestive of plexiform ameloblastoma. Separated from these cystic areas of ameloblastic epithelia were areas of dense mature collagenised stroma containing variable islands and cords of ameloblastic epithelium suggestive of desmoplastic ameloblastoma. Hence the histopathological findings seem to be those of desmoplastic pattern of ameloblastoma with intraluminal type of plexiform pattern ameloblastoma at the periphery.

DISCUSSION

Eversole et al. were the 1st to describe the desmoplastic ameloblastoma in the English literature as a separate entity having characteristic features of extensive stromal desmoplasia with small nests, cords and strands of odontogenic epithelium². This variant was included in WHO histopathological typing of odontogenic tumours (1992) and has been reported to occur mainly in the anterior region of the jaws and appears radiographically as a diffuse, mixed radiolucent-radioopaque lesion mimicking a benign fibro-osseous lesion (Wakoh et al., 2002; Philipsen et al., 2001) These lesions may occur as diffuse mixed radiolucent-radiopaque lesions or as ill-defined radiolucencies with indistinct borders and containing scattered radiopacities. Waldron and El-Mofty described in their review of 116 cases of ameloblastoma, five cases of hybrid lesions showing features of desmoplastic variant together with typical areas of follicular or plexiform ameloblastoma (Waldron et al., 1987). Till date 19 cases of hybrid desmoplastic ameloblastoma have been reported, only few cases have been reported in the posterior mandible, whereas others have shown a predilection for anterior maxilla/ mandible (Waldron et al., 1987; Wakoh et al., 2002; Philipsen et al., 2001; Sivapathasundharam et al., 2007; Hirota et al., 2005; Yazdi et al., 2009; Ashman et al., 1993). Ashman et al documented a large DA alongwith follicular, plexiform, acanthomatous and granular histology. (Ashman et al., 1993) Desmoplastic ameloblastoma with mucous cell differentiation or cyst formation have also been reported. Very similar to the present case, KawaiT reported a

case of DA in the posterior mandible with cyst formation in the posterior portion of the lesion (Kawai et al., 1999). The authors suggested that the cyst was formed by the cystic degeneration of tumour epithelial islands, nests or even microcyst phenomenan seen in this variant as well as other variants of ameloblastoma. Wakoh *et al* also reported a case of follicular/desmoplastic hybrid ameloblastoma with radiographic features of comcomitant fibro-osseous and solitary cystic lesion in the canine- premolar region (Wakoh et al., 2002). Another reported case in literature on desmoplastic ameloblastoma with cystic findings accounting for half of the lesion brings the total number of such reported cases to 4 including our case (Yoshimura and Saito, 1990). The presence of intraluminal plexiform ameloblastoma with DA (as in our case) in accordance with Philipsen and colleagues could be either due to DA arising from plexiform ameloblastoma or vice -versa, hence should be termed as collision tumour. (Philipsen et al., 2001) The radiographic appearance of the lesion has been described by many authors as honeycomb or multilocular radiolucency with floccular radioopacities but the vast majority of cases have been described radiographically as mixed radioopaque-radiolucent lesions which have to be differentially diagnosed from benign fibroosseous lesions, odontogenic fibroma or ossifying fibroma (Beckley et al., 2002). This radiographic feature has been attributed to the osteoplasia in addition to desmoplasia in these tumours. Also the infiltrative behaviour of DA may explain the characteristic feature of the tumour, the ill defined border (Philipsen et al., 1992). Yazdi et al have reported a marked immunoexpression of TGF- β in areas of stromal desmoplasia but was very less in areas of follicular ameloblastoma within the same lesion. (Yazdi et al., 2009) Kawai et al demonstrated the presence of oxytalan fibres in the stromal tissue of the tumour which suggested that the tumour arose from the epithelial rests of Malassez in the periodontal membrane of the related tooth (Kawai et al., 1999). Immunohistochemical analysis by Santos et al postulated that extracellular matrix molecules like tenascin demonstable in the stroma of follicular part of hybrid lesion and type I collagen and fibronectin seen throughout the lesion may participate in tumoral modulation of hybrid DA. (Santos et al., 2006) Also the TGF-B produced DA tumour cells plays a part in prominent matrix formation. Hence the biological behaviour of DA including recurrence rate still cannot be fully appreciated due to relatively few reported cases with sufficiently long follow up periods (Philipsen et al., 2001). The atypical histopathology, marked stromal desmoplasia, unusual radiographic appearance and striking difference in anatomic predilection in comparison with other solid /multicystic ameloblastomas warrant a separate consideration for this tumour in terms of treatment and followup as they comprise a unique clinicopathologic entity.

Ethical Standards-	approved	by	the	institutional	ethics
	committee/ institutional review board.				
Conflict of interest-	nil				
Source of funding –	none				
Informed Consent-	obtained				

REFERENCES

- Ashman SG, Corio RL, Eisele DW, Murphy MT. Desmoplastic Ameloblastoma- A case report and literature review. Oral Surg Oral Med Oral Pathol., 1993;75:479-82.
- Beckley ML, Farhood V, Helfend LK, Alijanian A. Desmoplastic ameloblastoma of the mandible: A Case

Report and Review of literature. J Oral Maxillofac Surg., 2002;60:194-198.

- Desai H, Sood R, Shah R, Cawda J, Pandya H. Desmoplastic ameloblastoma: report of a unique case and review of literature. *Indian J Dent Res.*, 2006;17(1):45-49
- Eversole LR, Leider AS, Hansan LS. Ameloblastomas with pronounced desmoplasia. J Oral MaxillofacSurg., 1984;42: 735-40.
- Hirota M, Aobi S, Kawabe R, Fujita K. Desmoplastic ameloblastoma featuring basal cell ameloblastoma: A case report. Oral Surg Oral Med Oral Pathol Oral Radiol Endod., 2005; 99: 160-4.
- Kawai T, Kishino M, Hiranuma H, Sasai T, IshidaT. A unique case of desmoplastic ameloblastoma of the mandible. Report of a case and brief review of English language literature. Oral Surg Oral Med Oral Pathol., 1999;87: 258-263.
- Ng KH, Siar CH.Desmoplastic variant of ameloblastoma in Malaysians. Br J Oral Maxillofac Surg., 1993;31:299-303.
- Philipsen HP, Orniston W, Reichert PA. The desmo and osteoplastic ameloblastoma. Histologic variant or clinicopathologic entity. J Oral Maxillofac Surg., 1992; 21:352-357.
- Philipsen HP, Reichert PA, Takata T. Desmoplastic ameloblastoma(including hybrid lesion of ameloblastoma). Biological profile based on 100 cases from literature and own files. *Oral Oncology*, 2001;37:455-460.

- Pillai RS, Ongole R, Ahsan A, Radhakrishnan RA, Pai KM. Recurrent Desmoplastic Ameloblastoma of the maxilla: A Case Report. J Can Dent Assoc., 2004; 70(2):100-4.
- Santos TNd, DeSouza VF, Azevedo RA, Sermento VA, Souza LB. "Hybrid" lesion of desmoplastic and conventional ameloblastoma: immunohistochemical aspects. *Revista Brasileria de Otorrinolaringologia*, 2006;72(5).
- Sivapathasundharam B, Einstein A, Syed RI. Desmoplastic ameloblastoma in Indians: Report of five cases and review of literature. *Indian J Dent Res.*, 2007; 18(4):218-221.
- Wakoh M, Harada T, Inoe T. Follicular/desmoplastic hybrid ameloblastoma with radiographic features of concomitant fibro-osseous and solitary cystic lesions. Oral Surg Oral Med Oral Pathol Oral Radiol Endod., 2002; 94: 774-80.
- Waldron CA, El-Mofty SK. Histopathologic study of 116 ameloblastomas with special reference to the desmoplastic variant. Oral Surg Oral Med Oral Pathol., 1987;63:441-51.
- Yazdi I, Seyedmajidi M, Foroughi R. Desmoplastic ameloblastoma (a hybrid variant):Report of a case and review of the literature. *Arch Iranian Med.*, 2009; 12(3):304-308.
- Yoshimura Y, Saito H. Desmoplastic variant of ameloblastoma. Report of a case and review of the literature. J Oral Maxillofac Surg., 1990;48: 1231-1235.
