

Available online at http://www.journalcra.com

International Journal of Current Research Vol. 8, Issue, 08, pp.37220-37222, August, 2016 INTERNATIONAL JOURNAL OF CURRENT RESEARCH

CASE STUDY

IDIOPATHIC GRANULOMATOUS MASTITIS MIMICKING CARCINOMA BREAST- A CASE REPORT

^{*1}Dr. Abhishek Verma, ²Dr. Somya Sinha and ³Dr. Arun Kumar Verma

¹Department of Laboratory Medicine, Rajendra Institute of Medical Sciences, Ranchi-834002, ²Department of Obstetric and Gynaecology, Seth GS Medical College and KEM Hospital, Mumbai ³Department of Pathology, Rajendra Institute of Medical Sciences, Ranchi

ARTICLE INFO

ABSTRACT

Article History: Received 22nd May, 2016 Received in revised form 09th June, 2016 Accepted 10th July, 2016 Published online 31st August, 2016

Key words:

Mastitis, Granulomatous. Idiopathic granulomatous mastitis is rare entity of breast simulating carcinoma clinically and its aetiology being unclear. We report this case as how idiopathic granulomatous mastitis can mimic other breast disease, correct diagnosis, treatment may prevent recurrence and avoid various iatrogenic complications.

Copyright©2016, Dr. Abhishek Verma et al. This is an open access article distributed under the Creative Commons Attribution License, which permits unrestricted use, distribution, and reproduction in any medium, provided the original work is properly cited.

Citation: Dr. Abhishek Verma, Dr. Somya Sinha and Dr. Arun Kumar Verma. 2016. "Idiopathic granulomatous mastitis mimicking carcinoma breast-A case Report", International Journal of Current Research, 8, (08), 37220-37222.

INTRODUCTION

Idiopathic granulomatous mastitis (IGM) is rare breast disease often mistaken for carcinoma clinically. The diagnosis once made helps in proper management of patient. The etiology being not well understood, but a immune mediated response has been implicated. The final diagnosis is established by histopathology. We report a case of IGM with clinical presentation, diagnosis and treatment outcome of this overdiagnosed breast lesion.

Case report

A 28 years presented to surgical oncology outdoor department with complains of lump in left breast where she was examined and was referred to cytopathology for fine needle aspiration. On getting further information the patient was operated for the same 2 years back but no histopathological report was available with her. On examination a lump 3x2 cms on left breast was noted, firm in consistency and was tender just below the nipple area. A scar mark was seen in inner upper quadrant.

*Corresponding author: Dr. Abhishek Verma Department of Laborator Medicine, Rajendra Institute of Medical Sciences, Ranchi-834002, giant cells (Figure 1). Diagnosis of inflammatory pathology was offered. Patient was given fifteen days of antibiotic course and was asked to visit the outdoor after fifteen days. Meanwhile, taking the medicine she presented just five days after FNAC procedure with complaints of increased unbearable pain in same breast. She was posted for lumpectomy after pre-anaesthetic check up. Lumpectomy specimen was received which was measuring 4x3x2 cms. vellow-white areas were seen. Various sections were taken and was subjected to H& E staining with special stains grocott stain. Histopathology like ZN and showed numerous, discrete non-caseating granuloma composed of epitheloid cells and Langhan's type of giant cells centered on lobular units. Lymphocytes and polymorphs were also seen at places. Few of the ducts were damaged and atrophied. (Figure 2 and 3) AFB and Grocott stains were noncontributory. So diagnosis of idiopathic granulomatous mastitis after ruling out other conditions of granulomatous granulomatosis, sarcoidosis, Wegner's mastitis like tuberculosis, foreign body reaction, syphilis, parasite and mycotic infection. The patient was put on sterioid for six months and henceforth after one year she has no similar complains.

FNAC was performed which revealed neutrophils, histiocytes, plasma cells admixed with epithelioid cells and multinucleated

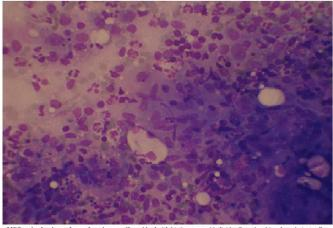

MGG stain showing polymorphs, plasma cells amidzed with histiocytes, epithelioid cells and multinucleated giant cells (40 x)

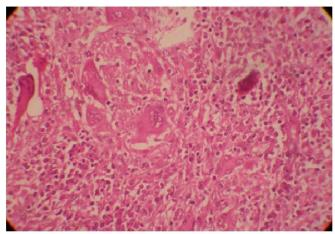

 $\rm H\&E$ showing non-case ating granuloma composed of epitheloid cells and langhan type of giant cell centered on lobular units a midst of polymorphs and lymphocyte. (40 x)

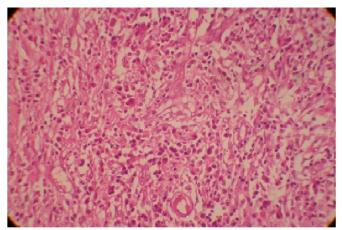

H&E showing Few of the ducts were damaged and atrophied with inflammatory cells. (40 x)

DISCUSSION

IGM is immunologically mediated chronic inflammatory disease and requires expertise in diagnosis.¹ This type of condition was described first by Kessler and Wollock in 1972 but later in 1987 was known as granular lobular mastitis by Going et al based on histological findings.^{2,3} IGM being chronic inflammatory condition the etiology remains unclear but oral contraceptive pills reaction, infection with pathogens unidentified.⁴⁻⁵ Conditions such as breast feeding, pregnancy, breast trauma, hyperprolactinemia and alpha-1-antitrypsin

deficiency have been implicated with increased risk for IGM. ⁶⁻⁸ The presentation being a firm mass with tenderness involving one breast but in 25% cases both breasts may be involved.⁹ Frequently IGM is seen in premenopausal women, but the age of presentation may vary. Diagnostic investigation like mammography, fine needle aspiration, trucut biopsy along with contrast-enhanced MRI are helpful. A truecut biopsy is suggested in case of doubt¹⁰. Other condition should be excluded like exclusion of conditions like sarcoidosis, Wegner's granulomatosis, tuberculosis, foreign body reaction, syphilis, parasite and mycotic infection which was done in our case too. The IGM is a mimicker of carcinoma breast, so proper histopathological assessment is necessary which shows numerous, discrete non-caseating granuloma composed of epithelioid cells and Langhan's type of giant cell centered on lobular units with inflammatory cells a long with damaged and atrophied ducts. As patients with IGM the initial presentation leads to the use of antibiotics as was seen our case patient developed symptoms suggestive of infective mastitis or abscess. The condition of patient worsened, so she was subjected to lumpectomy. The treatment for IGM initially is antibiotics, anti-inflammatory conservative. Systemic medications, immunosupressors like methotrexate, colchicine, local infiltrations are also helpful. In our case, patient was put on sterioid with tapering dozes for six months and henceforth year later she has no similar complains.

Conclusions

Idiopathic granulomatous mastitis is a rare entity. Pathological assessment is required for its diagnosis and management. During the process it is important to rule out carcinoma and other granulomatous conditions. Optimal care and expertise needs to be drawn on different aspect of this disease and prognosis.

REFERENCES

- Brown, K.L., Tang, P.H. 1979. Postlactational tumoral granulomatous mastitis: A localized immune phenomenon. *Am J Surg*. 138:326–329. doi: 10.1016/0002-9610(79)90397-0.
- Kessler E, Wolloch Y: Granulomatous mastitis: a lesion clinically simulating carcinoma. *Am J Clin Pathol.* 1972, 58: 642-646.
- Going JJ, Anderson TJ, Wilkinson S, Chetty U: Granulomatous lobular mastitis. *J Clin Pathol*. 1987, 40: 535-540. 10.1136/jcp.40.5.
- Imoto S, Kitaya T, Kodama T, Hasebe T, Mukai K. Idiopathic granulomatous mastitis: Case report and review of the literature. *Jpn J Clin Oncol.* 1997;27:274–277. doi: 10.1093/jjco/27.4.274.
- Bani-Hani KE, Yaghan RJ, Matalka II, Shatnawi NJ. Idiopathic granulomatous mastitis: Time to avoid unnecessary mastectomies. *Breast J.*, 2004; 10:318–322. doi: 10.1111/j.1075-122X.2004.21336.
- Sakurai T, Oura S, Tanino H, et al. A case of granulomatous mastitis mimicking breast carcinoma. *Breast Cancer*. 2002; 9:265–268. doi:10.1007/ BF02967601.

- Taylor GB, Paviour SD, Musaad S, Jones WO, Holland DJ. A clinicopathological review of 34 cases of inflammatory breast disease showing an association between corynebacteria infection and granulomatous mastitis. *Pathology*. 2003; 35:109–119. doi: 10.1080/00313 02031000082197.
- Al-Khaffaf, B., Knox F, Bundred NJ. Idiopathic granulomatous mastitis: A 25-year experience. *J Am Coll Surg.*, 2008; 206:269–273. doi: 10.1016/ j.jam coll surg. 2007.07.041.
- Erozgen, F, Ersoy, Y.E., Akaydin, M., Memmi, N., Celik, A.S., Celebi, F., Guzey, D., Kaplan, R: Corticosteroid treatment and timing of surgery in idiopathic granulomatous mastitis confusing with breast carcinoma. *Breast Cancer Res treat*. 2010, 123: 447-452. 10.1007/s10549-010-1041-6.
- 10. Lai, E.C.H., Chan, W.C.H, Ma, T.K.F, Tang, A. P.Y, Poon CSP, Leong HT: The role of conservative treatment in idiopathic granulomaotus mastitis. *Breast J.* 2005, 6: 454-456
