

Available online at http://www.journalcra.com

International Journal of Current Research Vol. 8, Issue, 07, pp.34312-34314, July, 2016 INTERNATIONAL JOURNAL OF CURRENT RESEARCH

RESEARCH ARTICLE

ACUTE MYOCARDIAL INFARCTION & PULMONARY TUBERCULOSIS IN A 18 YEAR OLD FEMALE PATIENT

*Dr. Abhay Uppe, Dr. Abhijit Ahuja and Dr. Girija Nair

DY Patil University School of Medicine, Sector - 5, Nerul, Navi Mumbai, Maharashtra, India

pulmonary tuberculosis developing myocardial infarction.

Myocardial infarction in a young female without any known genetic or family history of heart disease

nor any history of hyperlipidemia is rarely seen. We document a case of an 18 year old female with

ARTICLE INFO	
--------------	--

ABSTRACT

Article History: Received 05th April, 2016 Received in revised form 07th May, 2016 Accepted 07th June, 2016 Published online 16th July, 2016

Key words:

Pulmonary Tuberculosis, Tuberculous coronary arteritis, Myocardial Infarction.

Copyright©2016, Dr. Abhay Uppe et al. This is an open access article distributed under the Creative Commons Attribution License, which permits unrestricted use, distribution, and reproduction in any medium, provided the original work is properly cited.

Citation: Dr. Abhay Uppe, Dr. Abhijit Ahuja and Dr. Girija Nair, 2016. "Acute myocardial infarction & pulmonary tuberculosis in a 18 year old female patient", *International Journal of Current Research*, 8, (07), 34312-34314.

INTRODUCTION

Tuberculous involvement of coronary arteries is very rare, although mycobacterium tuberculosis, as some other infectious agents, may also act in the coronary vessels by activating the inflammatory mechanism of atherosclerosis.

Case Presentation

We present here a case of a young 18 year old female who presented to us with complains of cough & fever since 15 days getting treatment from local general practitioner. There was no family history of ischaemic heart disease or any sudden unexplained deaths. On admission the chest x-ray done showed right sided consolidation with cavitation and left lower lobe consolidation with pleural effusion. (Fig.1) On examination, she had left sided bronchial breathing & bilateral coarse crepts. Saturation was 89% on room air, increased to 95% after giving nebulisation with bronchodilators. Hb was 8 gm %, WBC counts of 4000, ECG was within normal limits (Fig 2) and HIV, Hbsag were negative. Our impression was pulmonary tuberculosis with secondary bacterial / viral pneumonia. She was started on anti tuberculous treatment in view of chest x-ray findings. Her sputum AFB smear of 3 samples came negative.

On day 1 the patient complained of breathlessness with SPo2 of 89 % on room air. On day 2 she became more breathless early morning as SPo2 60 % on room air. On day 3 she was shifted to ICU and NIV trial was given, but intubated after 3 hours. A differential diagnosis of Impending ARDS, H1N1 suspect was made. Blood transfusion was given as her Hb dropped to 7.8 gm%. H1N1, Malaria, Dengue, Leptospirosis were negative. Day 4 Bronchoscopy was done and Bronchoalveolar lavage sent for AFB & Bactec culture. She was maintaining with 90% FiO2, her heart rate remained around 120/min. Blood culture, gram stain for sputum & BAL was negative, however BAL came positive for AFB smear. Antibiotics were upgraded to iv piperacillin tazobactum, linezolid & amikacin Day 5 Her condition remained stable. In the night patient had acute increase in breathlessness. ST elevation in leads $V_1 - V_5$ on ECG (Fig 3) & elevated cardiac Patient collapsed & could not be revived nor markers. thrombolysed.

DISCUSSION

Epicardial coronary arteritis is a rare event in which the coronary injury may lead to myocardial ischaemia/infarction with or without associated coronary artery thrombosis. Various microorganisms cause vasculitis in vessels of any size and involve the vessel by extension of the acute or chronic infective process from an adjacent tissue or organ or from the lumen by hematogenous spread.

^{*}Corresponding author: Dr. Abhay Uppe,

DY Patil University School of Medicine, Sector – 5, Nerul, Navi Mumbai, Maharashtra, India.

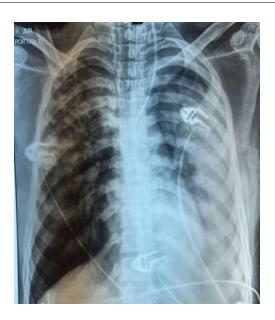

Figure 1. Chest Xray PA view showing right sided consolidation with caviation and left lower lobe consolidation with pleural effusion

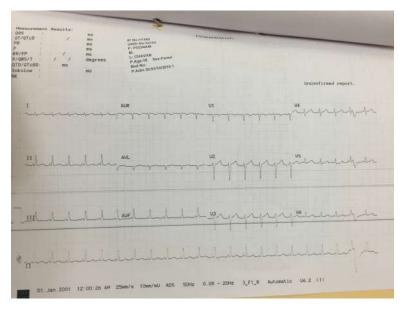

Figure 2. ECG showing sinus rhythm

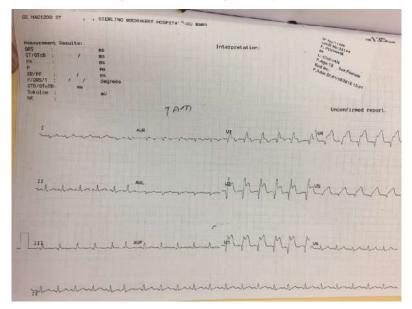

Figure 3. ECG showing ST elevation in leads $V_{1}\text{-}~V_{5}$

The inflammatory response produces variable reactions including granulomatous response as seen in tuberculosis, syphilis, leprosy, suppurative inflammation bacteria. proliferative response as seen in typhoid. The most important angitic infections affecting the coronary arteries are tuberculosis and syphilitic arteritis. (Lie, 1987) Tuberculous granuloma may involve the advnetitia intima or the entire wall. Tb coronary arteritis can occur in myocardial and pericardial tuberculosis. (Rose, 1987) A study by Kazachkov EL. holds responsible coronaritis caused by tuberculosis as a cause of myocardial infarction (Kazachkov, 2001). Ditiatkov et al. reported the prevalence of coronary heart disease, in relation to age and gender, among patients with pulmonary tuberculosis. Coronary artery disease was found in 41 of 491 patients that they studied and it was more frequent among women and older age groups (Ditiatkov et al., 2006). Kinare et al., on the other hand, reported a case of a 19 year old male who ended fatally due to a large ventricular aneurysm obtained from myocardial infarction caused by tuberculous coronaritis of the left anterior descending branch (Rota et al., 2005). Although there are numerous cases of patients with acute myocardial infarction that are free of classic risk factors, we believe that the case we presented draws attention due to our patient's young age and female gender. Myocardial infarction is an uncommon condition in younger women in the absence of coronary risk factors (Kinare and Bhatia, 1971).

Conclusion

As the patient did not have any other known coronary artery disease, risk factors, we held responsible mycobacterium tuberculosis for causing coronary arteritis & occurrence of acute myocardial infarction in this young girl.

Vasculitis in tuberculosis is rare. We believe that the presentation of this rare case of myocardial infarction in a patient with active pulmonary tuberculosis should encourage researchers to investigate the potential role of mycobacterium tuberculosis in pathogenesis of coronary heart disease.

REFERENCES

- Ditiatkov AE, Radzevich AE, Sitnikova NA, Tikhonov VA. 2006. The specific features of coronary heart disease in patients with pulmonary tuberculosis. *Probl Tuberk Bolezn Legk.*, 1:42-4
- Kazachkov EL. 2001. Tuberculous coronaritis as a cause of myocardial infarct. *Probl Tuberk*, 6:434.
- Kinare S. and Bhatia B. 1971. Tuberculous coronary arteritis with aneurysm of the ventricular septum. *Chest*, 60:613-6.
- Lie JT. 1987. Coronary Vasculitis: A review in the current scheme of classification of vasculitis. *Arch Pathol Lab Med.*, 111:224-233
- Rose AG. 1987. Cardiac tuberculosis. A study of 19 patients. *Arch Pathol Lab Med.*, 111:422-426.
- Rota S, Tuncer S, Rota S, Kanat O. 2005. Mycobacterium tuberculosis complex DNA does not exist in atheromatous plaques. *New Microbiol.*, 28(2):165-9.