

Available online at http://www.journalcra.com

International Journal of Current Research Vol. 8, Issue, 07, pp.34109-34119, July, 2016 INTERNATIONAL JOURNAL OF CURRENT RESEARCH

RESEARCH ARTICLE

HELICOBACTER PYLORI AS A RISK INDICATOR OF ORAL SQUAMOUS CELL CARCINOMA – A PCR BASED STUDY

¹Dr. Archana A. Gupta, ¹Dr Supriya Kheur, ¹Dr. Mamatha, G. S., ^{*,2}Dr. Lakshmi Shetty and ³Dr. Mohit Kheur

¹Department of Oral Pathology and Microbiology, Dr D. Y. Patil Vidyapeeth, Dr. DY Patil Dental College and Hopsital, Pune

²Department of Oral and Maxillofacial Surgery, Dr. D.Y.Patil Vidyapeeth, Dr.D.Y.Patil Dental College and Hospital, Pune, India

³Department of Maxillofacial Prosthetics and Rehabilitation, Rangoonwala College of Dental Sciences, Pune, India

ARTICLE INFO	ABSTRACT		
Article History: Received 10 th April, 2016 Received in revised form 29 th May, 2016 Accepted 25 th June, 2016 Published online 16 th July, 2016	 Traditionally oral cancer has always been associated with tobacco and areca nut chewing habit. An emerging concept is that tumor development and progression is also largely dependent on the cross - talk between immune system and tumor cells. Amongst internal agents, tumor associated macrophages and fibroblasts, play a pivotal role. Cytokines released by fibroblasts crucially affect the carcinoma cell behaviour and the role of chronic inflammation in tumor progression has now widely accepted. Amongst external agents causing infections like, fungal agents (candidiasis) and viruses (HPV and EBV), with oral cancer have already been discussed by many researchers. It is the bacterial 		
Key words:	population (H. pylori) in microenvironment, which is now continuously increasing the concern of the		
Gastric, Pancreatic and Hepatocellular cancers.	scientists towards itself. H. pylori association has already been established with gastric, pancreatic and hepatocellular cancers. It is present in oral cavity with GCF and plaque as its ecological niche and is shown to release inflammatory mediators like cytokines, when associated with chronic gingivitis and periodontitis. These inflammatory mediators when accumulate in the microenvironment of tissues for prolonged periods of time have the capacity to induce cell proliferation and to promote prolonged cell survival through activation of oncogenes and inactivation of tumor suppressor genes. This results in genetic instability with increased risk of oral cancer. Association of H. pylori is still a grey area of study as not many studies have been done in respect to the same. Hence, this study is done to outline the association between H. pylori, its role in chronic inflammation and finally the progression of the disease towards oral cancer.		

Copyright©2016, Dr. Archana A. Gupta et al. This is an open access article distributed under the Creative Commons Attribution License, which permits unrestricted use, distribution, and reproduction in any medium, provided the original work is properly cited.

Citation: Dr. Archana A. Gupta, Dr Supriya Kheur, Dr. Mamatha, G. S., Dr. Lakshmi Shetty and Dr. Mohit Kheur, 2016. "Helicobacter pylori as a risk indicator of oral Squamous cell carcinoma – A PCR based study", *International Journal of Current Research*, 8, (07), 34109-34119.

INTRODUCTION

Head and neck cancer is one of the ten most common types of cancer worldwide, afflicting >500,000 individuals each year(1). Squamous cell carcinomas present the predominant histological type among malignant tumors of the head and neck. Oral squamous cell carcinoma (OSCC) represents 95% of all forms of head and neck cancer, and during the past

*Corresponding author: Dr. Lakshmi Shetty,

Department of Oral and Maxillofacial Surgery, Dr. D.Y.Patil Vidyapeeth, Dr.D.Y.Patil Dental College and Hospital, Pune, India.

decade its incidence has increased by 50% (2,3). Snuff and alcohol consumption are associated with 90% of patients that exhibit oral cancer (1) and the two factors appear to have a synergistic effect (4).Whole upper aerodigestive tract, including oral cavity, oropharynx, hypopharynx, and larynx are affected by carcinomas caused by alcohol and tobacco use. Other possiblerisk factors reported for OSCCinclude viral infections (5,6), infection with Candida species (7), periodontitis (8, 9), poor oral hygiene (10), poor dental status (11) and chronic bacterial infections and inflammation (12). Several mechanisms for possible bacterial associationin carcinogenesis may include chronic infection by evasion of immune system and immune suppression (13), or induction of chronic inflammation (14), or direct or indirect interference with eukaryotic cell cycle and signalling pathways (5), or via metabolism of potential carcinogenic substances (15). Diversified microflora(11) that colonize host tissues and coaggregate with one another (16) harbors the oral cavity. Any loss in integrity of oral epithelial barrier exposes the underlying tissues to various aerobic and anaerobic microflora of oral cavity (17). The signalling pathways of cell proliferation and survival are affected by microbial endotoxins (lipopolysaccharides), enzymes (proteases, collagenases, fibrinolysin and phospholipase) and their metabolic byproducts (hydrogen sulfide, ammonia and fatty acids) that may directly induce mutations in tumor suppressor genes and protooncogenes (5, 15). Reactive species (hydrogen peroxide and oxygenradicals), reactive nitrogen species (nitric oxides), reactive lipids and metabolites (malondialdehyde and 4hydroxy-2 -nonenal) and matrix metalloproteases are generated when microorganisms and their products activate neutrophils, macrophages, monocytes, lymphocytes, fibroblasts and epithelial cells. These compounds lead to nuclear translocation of the transcription factor NF-kB and cytokines production directly affect tumor growth by activating tumor cell toll-like receptors (TLR) and can induce DNA damage in epithelial cells. (18, 19, 20). These cytokines, produced in dysregulated fashion, have roles in cell growth, invasion and interruption of tumor suppression, immune status and even survival (21). However, it is unclear whether these mediators are critical for the development and/or growth of tumors and/or whether they constitute a permissive environment for the progression of malignancies (22). Serum, saliva, and tissue specimens of patients with oral cancer show elevated levels of certain proinflammatory, proangiogenic NF-kBdependent cytokines TNF-α, IL-1, IL-6, IL-8, GM-CSF and VEGF (23, 24).

Helicobacter pylori have been classically associated with bacterial infection and cancer. Several clinic entities such as atrophic gastritis, gastric and duodenal ulcers, gastric MALT lymphoma, and gastric cancer have been related to Helicobacter pylori (H. pylori)infection(25). Interest in the possible relationships between bacteria and the different stages of cancer development has been increased since the classification by the World Health Organization of Helicobacter pylori as a definite (class 1) carcinogen. Various authors reported H. pyloripresence in oral cavity could be the source for stomach infection and re-infection even after an eradication therapy (26, 27). Conditions such as gastroesophagealreflux and poor hygienecan facilitate the oral colonization by *H. pylori*, (28). At the same time, some authors found cultural and living conditions also to be responsible in the development of infection by this bacterium (26). However, a confirmed relationship between gastric symptoms andthe presence of H. pylori in the oral cavity has not been yet established. There are conflicting results reported in the literature on the isolation of H. pylori from dental plaque. Several studies indicate a low prevalence of H. pylori in the oral cavity of their patients and consider that it is not a significant environment for this bacterium (29). Some studies suggest that *H. pylori* has only a transient presence in the oral cavity and also demonstrate the antagonist effects of some oral bacteria to H. pylori, which could inhibit colonization by this organism in the oral cavity (30). On the other hand, authors

who found this bacterium in almost all of their study population consider that the oral cavity may act as a reservoir for re-infection of the stomach and that*H. pylori* is part of the normal micro biota in the mouth (31).

Therefore, the aim of the present study is to access the presence of *H.pylori*in patients suffering from oral cancer. Different samples including dental plaque which is considered as the ecological niche of the bacteria, taken from the site adjacent to cancer lesion and excised tissue samples have been taken. Samples were subjected to molecular method of Polymerized Chain Reaction (PCR) to access the association of H. pylori with Oral carcinogenesis.

MATERIALS AND METHODS

A written informed consent was taken from the patients clinically and histopathologically diagnosed with Oral Squamous Cell Carcinoma.

The patients were divided according to convenient sampling method into two subgroups.

- Group A: n = 40, Patients clinically and histopathologically diagnosed with Oral Squamous Cell Carcinoma
- Group B: n = 10, Normal healthy individuals with gingivitis and periodontitis, who chew betel nut, will form the control group of our study.

The demographic data of patients describing the division of patients according to age, sex, site of involvement, staging and grading of tumoris recorded (Table 1)

The inclusion and exclusion criteria decided for the study is described as follows:

Inclusion Criteria:

- 1. Patients with mild to moderate gingivitis and periodontitis
- 2. Patients who are clinically and histopathologically diagnosed with Oral Squamous Cell Carcinoma who are willing to participate in the study.

Exclusion Criteria:

- 1. Patients receiving treatment with H2-receptor antagonist, proton pump inhibitors or antibiotics within the preceding six months.
- 2. Patients suffering from any other major immunocompromised state.
- 3. Patients who are not willing to participate.

The study was conducted on the lesional tissue samples of the patients who were undergoing surgery in the Department of Oral and Maxillofacial Surgery in Dr. D. Y. Patil Dental College and Hospital. (Fig1). Part of the sample was processed for routine H/E procedure and part of the specimen was dropped in the transport medium and sent for PCR analysis to correlate the association of H. pylori with Oral Squamous Cell

Carcinoma in Microbiology Department of Maratha Mandal Dental College, Belgaum. The DNA extraction was done by Modified Proteinase-K Method. Collected sample in TE buffer was centrifuged at 5,000 rpm for 5 min. Supernatant was discarded. 500µl fresh T.E. buffer was added and centrifuged for 3-4 minutes. The above procedure was repeated for 2-3 times with fresh T.E. buffer. Supernatant was discarded, and 50 µl lysis buffer I was added, it was Vortexed and kept for 5 min. After that 50 µl Lysis buffer II and 5 µl Proteinase – K(100ug/ml) was added and vortexed vigorously. It was kept in water bath for 2 hrs and then kept in boiling water bath for 10 minutes to deactivate the enzyme. The tubes were centrifuged at 5000rpm for 3 min. Supernatant containing DNA was taken in fresh tube and the DNA was stored at -20°C until PCR. (Fig.2)

Procedure of PCR

The DNA samples obtained were subjected to a realtime PCR, performed in an iCycler IQ (Bio-Rad, Hercules, CA, USA), data acquisition and analysis were carried out using the Real-Time Detection System Software (Bio-Rad). The RT-PCR was targeted at the 26 KDa Helicobacter species-specific antigen (SSA) gene (O'Toole *et al.*, 1991) and a double-stranded DNA-specific dye SYBR Green I was used. The 50 µL reaction mixture was composed of follows: 25 µL of iQ SYBR® Green Supermix (Bio-Rad), 50 nM of each primer

- (forward: 5'-TGGCG TGTCTATTGACAGCGAGC-3',
- reverse: 5'-CCTGCTG GGCATACTTCACCATG-3')
 (32)

1 μ L of extracted DNA (200 ng). The reaction was cycled with preliminary denaturation for 5 min at 95 °C, followed by 45 cycles of denaturation at 95 °C for 30 s, annealing at 65 °C for 30 s and primer extension at 72 °C for 30 s. This was followed by melting point analysis of the double-stranded amplicons consisting of 40 cycles of 1 °C decrement (45 s each) beginning at 95 °C. Positive controls consisted of genomic DNA extracted from H. pylori reference strains 26695 and J99, kindly provided by dr. Johannes G. Kusters (Erasmus Medical Center, Rotterdam, The Netherlands) and negative controls were provided by DNA isolated from blood samples and gastric mucosa of uninfected mice (strain C57BL/6,CEMIB/ UNICAMP, Campinas, SP, Brazil). Products obtained were analyzed on 2% agarose gel electrophoresis performed in Trisacetate-EDTA buffer. Gel was stained with 0.5 µg/ml ethidium bromide and visualized on an ultraviolet transilluminator. The expected product after amplification was 300 base pairs in length.

The armamentarium used for the study includes

- For H/E staining
 - $\circ Histological \ Slides$
 - \circ Hematoxylin and Eosin staining solutions
 - Coupling jars
 - $\circ Coverslips$
 - \circ DPX as mountant
- For Molecular analysis • Tweezer

- \circ BP handle with blade
- Transport medium in Eppendorf tubes,
- Primers for molecular analysis

C – Reactive protein analysis

The RapidTex CRP Test is based on the latex-agglutination method introduced by Singer et al in 1957(100). The principle of this test is based on the immunological reaction between CRP as an antigen and the corresponding antibody coated on the surface of biologically inert latex particles. All reagents, controls and serum samples are brought to room temperature. CRP latex reagent was shaken gently before use. A drop of reagent was delivered to the test circle. Using the disposable pipettes, one drop of the undiluted patient serum was added onto the same circle and both were mixed together with the paddle end of the pipette. Positive and negative controls should be run with each series of test serums in the same way as in Step 2. Slide is rotated back and forth for 2 minutes and results are read under an indirect oblique light source. Positive reaction is indicated by agglutination. And no agglutination is interpreted as a negative result. (Fig.3,4)

Measuring Lymphocyte density

Excised tissue samples sent for routine histopathological procedure were stained and examined for lymphocytes density under image analyser. The chronic inflammatory cells, lymphocytes were counted in five representative areas of the sample. An average of the lymphocyte density calculated in five areas of the sample was taken and the results were recorded. (Fig. 5,6)

RESULTS

According to the demographic analysis of the study, amongst 40 patients, histopathologically diagnosed as Oral Squamous Cell Carcinoma, 28 were males and 12 females. The number of cases were being divided depending on the age group of patients where maximum number of cases (19) fall between 50 to 60 years of age. Maximum number of patients has the habit of tobacco and guthka chewing, tobacco smoking and alcohol drinking. Only one patient diagnosed with oral squamous cell carcinoma did not harbour any of these habits. Amongst the site evaluation, 30 cases were found to be on the gingivobuccal complex which is known to be the most common site for occurrence of oral squamous cell carcinoma in Indian Subcontinent, followed by tongue and buccal mucosa. According to the TNM staging, 29 cases belong to the stage IV and 11 cases belong to stage III of oral squamous cell carcinoma. According to histopathological grading of tumor, 22 cases belong to well differentiated, 16cases belong to moderately differentiated and 2 cases belong topoorly differentiated oral squamous cell carcinoma. The demographic analysis of the study has been represented in tabular form and graphically below. (Fig. 7 - 12) Preoperatively, C reactive protein levels of the patients were determined following the above described procedure. However, only 25% of the cases showed agglutination after reacting with the reagent. Initially, a pilot study was planned on first 10 Gingival Crevicular Fluid samples of oral squamous cell carcinoma.

S. No.	Gender	Habit	Site	Staging	Grade
			Gingival Crevicular Fluid		
1	М	Y	Gingivobuccal complex (GB)	3	Well
2	F	Y	GB	4	Well
3	М	Y	Alveolus	4	Moderate
4	М	Y	GB	4	Moderate
5	М	Y	Palate	4	Well
6	М	Y	Tongue	3	Well
7	F	Y	GB	4	Well
8	F	Y	Alveolis	4	Well
9	F	Ŷ	GB	4	Well
10	M	Ŷ	GB	3	Well
10			Excised OSCC tissue sample	5	
11	М	Y	GB	4	Well
12	M	Ŷ	GB	3	Moderate
13	M	Ŷ	GB + Palate	4	Well
13	M	Ŷ	Tongue	3	Well
15	M	Y	Buccal Mucosa	4	Moderate
16	M	Y	GB	4	Well
17	F	Ŷ	Retromolar	3	Well
18	F	Ŷ	GB	4	Moderate
19	M	Y	GB	3	Moderate
20	M	Y	Tongue	4	Well
20	M	Y	GB	4	Moderate
21	F	Y	Buccal Mucosa + Floor of Mouth	4	Well
22	F	Y	GB	4	Moderate
23 24	F	Y	Labial Mucosa	3 4	Well
	F	Y	GB	4	Well
25	F			-	
26	-	N	Buccal Mucosa	3	Well
27	M	Y	GB	4	Well
28	F	Y	GB	4	Moderate
29	M	Y	Palate	4	Well
30	Μ	Y	Buccal Mucosa	3	Well
31	Μ	Y	GB	4	Moderate
32	М	Y	Labial Mucosa	4	Well
33	М	Y	Tongue	4	Poor
34	F	Y	GB	4	Well
35	Μ	Y	Floor of Mouth	4	Moderate
36	М	Y	Tongue	4	Moderate
37	М	Y	GB	4	Well
38	М	Y	Buccal Mucosa	3	Well
39	М	Y	Tongue	4	Well
40	М	Y	GB	3	Well
41	М	Y	Palate	4	Moderate
42	М	Y	GB	4	Poor
43	F	Y	Tongue	4	Well
44	М	Y	Retromolar	4	Moderate
45	М	Y	GB	3	Moderate
46	М	Y	Labial Mucosa	4	Well
47	F	Y	Buccal Mucosa + Floor of Mouth	4	Moderate
48	М	Y	GB	3	Well
49	М	Y	Buccal Mucosa + Floor of Mouth	4	Moderate
50	F	Y	GB	4	Moderate

Table 1. Demographic data of study

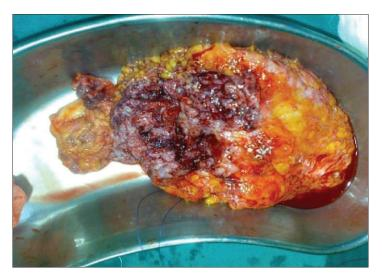

GCF samples were collected in transport medium and sent for molecular analysis. However, none of the sample revealed H. pylori in Gingival Crevicular Fluid. Probably the sample size may be too small that it might have been got diluted in the transporting medium (Fig. 13, 14). Hence, we changed the course of our study and we started taking excised tissue samples of Oral Squamous Cell Carcinoma patients undergoing surgery. Forty excised tissue samples were taken before putting it into formalin and were stored in the transport medium to send it for molecular analysis. Out of forty cases five cases showed presence of H. pylori in the study. Also, 10 samples of normal gingival tissue of the pateints undergoing gingivectomy for orthodontic or other similar causes have been taken as control, where only one sample showed positive results for the presence of H. pylori.Below are the photographs representing the presence and absence of bands corresponding to H. pylori compared to the controls. (Photographs 1 - 3) Histopathological evaluation of the slides for lymphocytes density was done with image analyser. The lymphocytes density of the samples ranged between $135 - 170/\text{mm}^2$. However, no significant differences were recorded amongst the samples regarding lymphocytes density.



Fig.2.

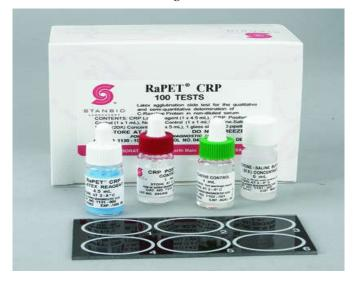





Fig.5.

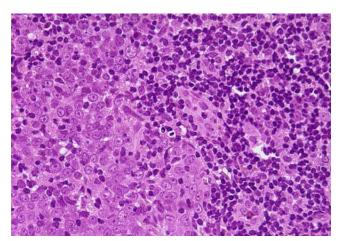



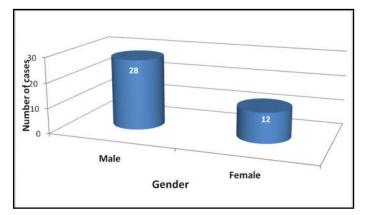

Fig.3.

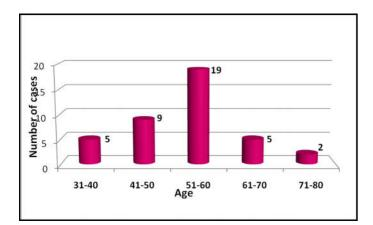

Fig.8.

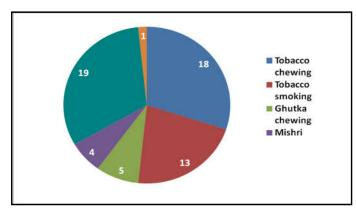

Fig.9.

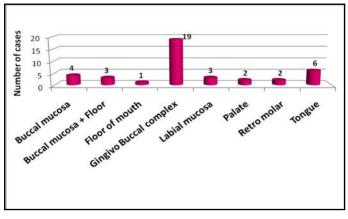

Fig.10.

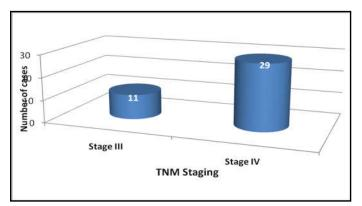

Fig.11.

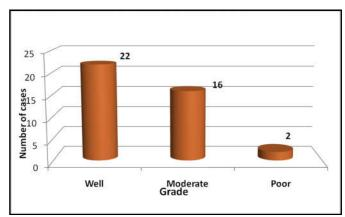



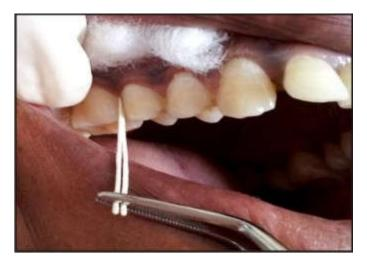

Fig.13.

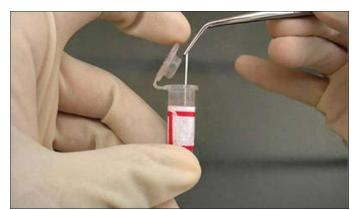

Fig.14.

DISCUSSION

The established risk factors for Oral Squamous Cell Carcinoma include tobacco, alcohol and areca nut. (33 - 38) However, the never decreasing mortality rate of the cancer. (39) prompted the scientists to search for the less explored etiological factors. These factors include the infectious agents, inflammation and chronic trauma. Amongst infectious agents decent amount of studies are available on virus and candida serving as potential causes of Oral Cancer. (40 - 51)

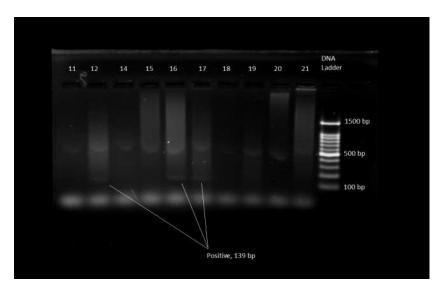

Photograph 1:PCR analysis representing Lanes 12, 16 and 17 show positive samples and Lanes 11, 14, 15, 18, 19, 20 and 21 show negative samples against the DNA ladder

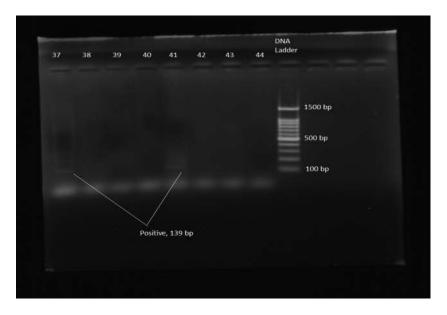

Photograph 2: PCR analysis representing Lanes 37 and 41 shows positive samples and Lanes 38, 39, 40, 42, 43, 44 show negative samples against the DNA ladder



Photograph 3: PCR analysis representing All Lanes showing negative samples against the DNA ladder

A fair amount of discussion is available on chronic trauma and inflammation resulting from chronic trauma which also came to be known as the potential causes of Oral Squamous Cell Carcinoma.(52 - 57) The Gingivocrevicular Fluid is the ecological niche for various microrganisms present as commensals in the oral cavity due to which the role of persistent inflammation as a cause of oral cancer came into play. Amongst the infectious causes the least discussed factor is the bacterial cause of oral carcinogenesis. H. pylori have been persistently present in the oral cavity in gingivocrevicular fluid as a commensal. The role of H. pylori in gastric inflammation leading to gastric cancer has been discussed in a good amount of studies.(58 - 61) Association of H. pylori has also been established in periodontitis. Keeping these facts in view, the possible role of H. pylori in oral carcinogenesis followed by chronic periodontitis has been hypothesized. Hence, the present study has been planned to study the association of H. pylori with Oral Squamous Cell Carcinoma.

The demographic data of the study revealed the predominance of old age and male predilection in the cases reported. The data is in accordance with earlier studies which also reported the same predominance regarding age and sex of the individuals suffering from Oral Squamous Cell Carcinoma. (62 - 64) Maximum percentage of cases in the study revealed the involvement Gingivobuccal complex as the most common site due to the tobacco chewing habit of the individuals in the Indian subcontinent. The cancer of Gingivobuccal complex has also been reported as the Indian Cancer by Kumar V. et al in 2013 (65) However, in other studies reported by Hirota S K et al (66)and Pires F R et al (62), floor of the mouth and ventral surface of the tongue were considered the most commonly involved sites for oral cancer. The cases reported to us for study were mostly in the stage III and stage IV of the tumor. The reason for the same is because most individuals in Indian subcontinent presenting with the disease report very late to the doctor in hospital. Similar is the case with grading of tumor where most of the cases reported presented with well differentiated Oral Squamous Cell Carcinoma followed by moderate and poorly differentiated ones. Panahiet al, in 2011 indicated the presence of H. pylori in dental plaque. However, the number of organisms is very low in individual samples. Also, the numbers appear to vary from one site to anotherwithin the mouth. The presence of this organism inplaque may be the resultof gastroesophageal reflux. The presence of H. pylori in dental plaque showed the male predominance as reported in our study also. (67)

Fernando *et al.*, in 2009 reviewed that people with gum disease are more likely to test positive for *H.pylori*. They also concluded with their study on SriLankan population that betel chewing may predispose to colonization with *H. pylori* in digestive tract through swallowing the quid or during betel chewing. (68) These studies made us to start our study from collecting the GCF samples of the patients. However the absence of the bacteria in our samples made us hypothesize that tobacco chewing by the individuals reported might have altered the ecological niche i.e. GCF of the bacteria resulting in its absence from the same. The negative results of pilot study made us to change the course of our study from taking the GCF samples to excised tissue samples obtained after the surgical treatment of the patients in which 23% of cases revealed the positive results. Possible association of H. pylori with oral cancer hasbeen suggested by Dayamaet al., in 2011 who carried out a hospital-based, case-control pilot study of 20 patients with newly diagnosed oral cancer and 20 healthy controls without any cancer to evaluate associations between H. pylori infection and oral cancer using culture and 16sRNA polymerase chain reaction (PCR) technique for bacterial identification. They could find the positive results in only about 3% of cases. The male predominance and the mean age of around 48 years correspond well with the present study. However, the habit predisposition, differentiation and staging of the tumorhas not been reported in the study and additional studies in larger populations were recommended to confirm and to quantify this possible association more accurately. (69) Gupta AAet al, in 2014 also published a short review article stating the possible role of H. pylori in oral cancer (70)

The possible mechanism of action of H. pylori promoting Oral Carcinogenesis has been discussed as follows:

Cytotoxin-associated antigen A (CagA), cag-pathogenicity island (cagPAI), vacuolatingcytotoxin (VacA), and outer membrane proteins (OMPs) are the four major virulence factors identified fromH. pylori. These virulence factors activate multiple intracellular pathways in epithelial cells, such as mitogen-activated protein kinases (MAPK), NF-KB, activator protein (AP)-1, Wnt/β-catenin, signal transducer and activator of transcription 3 (STAT3) and phosphatidylinositol 3-kinase (PI3K). Activated NF-kB mediates the expression of interleukin (IL)-6, -8. Epigenetic changes like DNA methylation and histone modifications caused in epithelial cells also indicate H. pylori infection(71). These expressions lead to increased inflammatory cytokine production, immune cell infiltration, affecting host cell apoptosis, proliferation and differentiation, finally resulting inepithelial cell oncogenic transformation (72)

Preoperative CRP levels and Prognosis of OSCC

A positive association between CRP levels and periodontitis has already been discussed by Anitha G. *et al* in 2013. (73). Also, Kumar AC *et al* in 2011 and Wang CS *et al* has discussed the association of the protein with precancerous and malignant conditions respectively. (74, 75) Hence, the possible mechanisms to explain such association in oral squamous cell carcinoma are as follows:

- a) Tumor growth can cause tissue inflammation and hence increase CRP levels
- b) CRP acts as an indicator of immune response to tumor antigens
- c) Evidence of cancer cells increasing the production of inflammatory proteins
- d) Some cancerous cells cell lines secrete Interleukin-6 (IL-6) and IL-8, which in turn induce the production of CRP.

However, the present study showed contradictory results where a strong positive association of CRP with oral cancer could not be found.

Summary and Conclusion

Through the above reported study following points can be concluded:

- 1. Though GCF is the ecological niche of the H. pylori which is the reported commensal of oral cavity. Its role in promoting oral carcinogenesis cannot be established through the present study. The reason for which can be the alteration of the ecological niche of the bacteria due to tobacco chewing habit.
- 2. However, the role of bacteria in promoting oral carcinogenesis can be established through excised tissue samples where 23% of reported cases showed the positive results.
- 3. The present study showed a male predominance of Oral Squamous Cell Cacrcinoma
- 4. The mean age of occurrence of Oral Squamous Cell Carcinoma according to the present study came out to be about 54 years.
- 5. Most commonly involved site of Oral Squamous Cell Carcinoma in the present study is the Gingivobuccal complex followed by buccal mucosa and floor of the mouth.
- 6. Most of the cases reported in present study belong to Stage III of the Oral Squamous Cell Carcinoma.
- Maximum amount of cases reported in the present study were well differentiated cases of Oral Squamous Cell Carcinoma.
- 8. No correlation was found between the histopathological (lymphocytes density) and the haematological (CRP) parameters with the H. pylori as the etiological factor in Oral Squamous Cell Carcinoma.

However, more studies with higher range of samples are recommended to further evaluate the exact role of the species in promoting oral carcinogenesis. Further studies should also segregate the groups according to the habits associated oral cancer and non habit induced oral cancer.

REFERENCES

- 1. Dissanayaka WL, Pitiyage G, Kumarasiri PV, Liyanage RL, Dias KD and Tilakaratne WM: Clinical and histopathologic parameters in survival of oral squamous cell carcinoma. *Oral Surg Oral Med Oral Pathol Oral Radiol.*, 113: 518-525, 2012.
- Bray F, Sankila R, Ferlay J and Parkin DM: Estimates of cancer incidence and mortality in Europe in 1995. *Eur J Cancer*, 38: 99-166, 2002.
- 3. Parkin D, Bray F, Ferlay J and Pisani P: Global cancer statistics, 2002. *CA Cancer J Clin.*, 55: 74-108, 2005.
- Koontongkaew S: The tumor microenvironment contribution to development, growth, invasion and metastasis of head and necksquamous cell carcinomas. J Cancer, 4: 66-83, 2013.
- 5. Lax AJ, Thomas W: How bacteria could cause cancer: one step at a time. *Trends Microbiol.*, 2002, 10(6):293–299.
- 6. Pujol FH, Devesa M: Genotypic variability of hepatitis viruses associated with chronic infection and the

development of hepatocellular carcinoma. J ClinGastroentero., 2005, 39(7):611–618.

- Nagy KN, Sonkodi I, Szoke I, Nagy E, Newman HN: The microflora associated with human oral carcinomas. *Oral Oncol.*, 1998, 34(4):304–308.
- Sharma MohitBairy I, Pai K, Satyamoorthy K, Prasad S, Berkovitz B, Radhakrishnan R: Salivary IL-6 levels in oral leukoplakia with dysplasia and its clinical relevance to tobacco habits and periodontitis. *Clin Oral Invest*, 2010, 15(5):705–714.
- Tezal M, Sullivan MA, Hyland A, Marshall JR, Stoler D, Reid ME, Loree TR, Rigual NR, Merzianu M, Hauck L, *et al*: Chronic periodontitis and the incidence of head and neck squamous cell carcinoma. *Cancer Epidemiol Biomarkers Prev.*, 2009, 18(9):2406–2412.
- 10. Lissowska J, Pilarska A, Pilarski P, Samolczyk-Wanyura D, Piekarczyk J, Bardin-Mikollajczak A, Zatonski W, Herrero R, Munoz N, *et al.* Smoking, alcohol, diet, dentition and sexual practices in the epidemiology of oral cancer in Poland. *Eur J Cancer Prev.*, 2003, 12(1):25–33.
- 11. Hooper SJ, Wilson MJ, Crean SJ: Exploring the link between microorganisms and oral cancer: a systematic review of the literature. *Head Neck*, 2009, 31(9):1228–1239.
- 12. Lax AJ: Opinion: bacterial toxins and cancer-a case to answer? *Nat Rev Microbiol.*, 2005, 3(4):343–349.
- Kuper H, Adami HO, Trichopoulos D: Infections as a major preventable cause of human cancer. *J Int Med.*, 2000, 248:171–183.
- 14. Coussens LM, Werb Z: Inflammation and cancer. *Nature*, 2002, 420(6917):860–867.
- Tsantoulis PK, Kastrinakis NG, Tourvas AD, Laskaris G, Gorgoulis VG:Advances in the biology of oral cancer. Oral Oncol 2007, 43(6):523–534.
- 16. Kroes I, Lepp PW, Relman DA: Bacterial diversity within the human subgingival crevice. *PNAS*, 1999, 96(25):14547–14552.
- Nagy K, Szoke I, Sonkodi I, Nagy E, Mari A, Szolnoky G, Newman HN: Inhibition of microflora associated with oral malignancy. *Oral Oncol.*, 2000, 36(1):32–36
- Vogelmann R, Amieva MR: The role of bacterial pathogens in cancer. *CurrOpinMicrobiol.*, 2007, 10(1):76– 81.
- 19. Eskan MA, Hajishengallis G, Kinane DF: Differential activation of human gingival epithelial cells and monocytes by Porphyromonasgingivalis fimbriae. *Infect Immun.*, 2007, 75(2):892–898.
- 20. Fukata M, Hernandez Y, Conduah D, Cohen J, Chen A, Breglio K, Goo T, Hsu D, Xu R, Abreu MT: Innate immune signaling by Toll-like receptor-4 (TLR4) shapes the inflammatory microenvironment in colitis-associated tumors. *Inflamm Bowel Dis.*, 2009, 15(7):997–1006
- 21. Califano J, van der Riet P, Westra W, Nawroz H, Clayman G, Piantadosi S, Corio R, Lee D, Greenberg B, Koch W, *et al*: Genetic progression model for head and neck cancer: implications for field cancerization. *Cancer Res.*, 1996, 56(11):2488–2492.
- 22. Chen Z, Malhotra PS, Thomas GR, Ondrey FG, Duffey DC, Smith CW, Enamorado I, Yeh NT, Kroog GS, Rudy S, *et al*: Expression of proinflammatory and proangiogenic

cytokines in human head and neck cancer patients. *Head Neck*, 1998, 20:450.

- 23. De Schutter H, Landuyt W, Verbeken E, Goethals L, Hermans R, Nuyts S: The prognostic value of the hypoxia markers CA IX and GLUT 1 and the cytokines VEGF and IL 6 in head and neck squamous cell carcinoma treated by radiotherapy ± chemotherapy. *BMC Cancer*, 2005, 5:42.
- 24. Rhodus NL, Ho V, Miller CS, Myers S, Ondrey F: NFkappaB dependent cytokine levels in saliva of patients with oral preneoplastic lesions and oral squamous cell carcinoma. *Cancer Detect Prev.*, 2005, 29(1):42–45.
- 25. Correa P. *Helicobacter pylori* as a pathogen and carcinogen. *J PhysiolPharmacol.*, 1997;48Suppl 4:19-24.
- 26. Berroteran A, Perrone M, Correnti M, Cavazza ME, Tombazzi C, Goncalvez R, *et al.* Detection of *Helicobacter pylori* DNA in the oral cavity and gastroduodenal system of a Venezuelan population. *J Med Microbiol.*, 2002;51:764-70.
- Cave DR. Epidemiology and transmission of *Helicobacter* pylori infection. How is *Helicobacter* pylori transmitted? *Gastroenterology*, 1997;113:9-13.
- Gardner JD, Perdomo C, Sloan S, Hahne WF, Barth JA, Rodriguez- Stanley S, *et al.* Integrated acidity and rabeprazole pharmacology. *Aliment PharmacolTher.*, 2002;16:455-64.
- 29. Oliver BJ, Bond RP, van Zyl WB, Delport M, Slavik T, Ziady C, TerhaarSiveDroste JS, Lastovica A, Merwe SW van der: Absence of *Helicobacter pylori* within the oral cavities of members of a healthy South African Community. *J ClinMicrobiol.*, 2006, 44:635-636.
- Ishihara K, Miura T, Kimizuka R, Ebihara Y, Mizuno Y, Okuda K: Oral bacteria inhibit *Helicobacter pylori* growth. *FEMS MicrobiolLett*, 1997, 152:355-361.
- 31. Umeda M, Kobayashi H, Takeuchi Y, Hayashi J, Morotome-Hayashi Y, Yano K, Aoki A, Ohkusa T, Ishikawa I: High prevalence of *Helicobacter pylori* detected by PCR in the oral cavities of periodontitis patients. *J Periodontol.*, 2003, 74:129-134.
- 32. Mikula M, Dzwonek A, Jagusztyn-Krynicka K and Ostrowski J. Quantitative detection for low levels of *Helicobacterpylori* infection in experimentally infected mice by real-time PCR. J Microbiol Methods, 2003; 55: 351-359.
- 33. Varoni E M, Lodi G and Iriti M. Ethanol versus Phytochemicals in Wine: Oral Cancer Risk in a Light Drinking Perspective. *Int. J. Mol. Sci.*, 2015; 16: 17029-17047.
- 34. Ji WT, Chuang YC, Chen HP, Lee CC, Chen JYF, Yang SR, Chen JH, Wang CJ, Chen HR. Areca nut extracts exert different effects in oral cancer cells depending onserum concentration: A clue to the various oral alterations in betel quid chewers. *Toxicolcogy Reports*, 2014; 1: 1087 – 1095.
- Aniket A and Madhusnata De. Toxic Effects of Betel Quid. Int J Hum Genet., 2013; 13(1): 7-14.
- 36. Bassiony M A., Aqil M, Khalili M, Radosevich J A, Elsabaa H M. TobaccoConsumption and Oral, Pharyngeal and Lung Cancers. *The Open Cancer Journal*, 2015; 8: 1-11
- Currie S, Farah CS. Alcohol-containing mouthwash and oral cancer risk: a review of current evidence. *OA Alcohol*, 2014; 10; 2(1): 4 – 12.

- Shah G, Chaturvedi P, Vaishampayan S. Arecanut as an emerging etiology of oralcancers in India. *Indian Journal* of Medical and Paediatric Oncology, 2012; 33 (2): 71–79.
- Coelho KR. Challenges of the Oral Cancer Burden in India. Journal of Cancer Epidemiology, 2012; 1 – 17.
- 40. Amelia Acha-Sagredo 1, Maria-Teresa Ruesga 1, Jose-Ignacio Aguirregaviria 2, Jose-Manuel Aguirre. HPV infection and oral carcinogenesis. *Med Oral Patol Oral CirBucal.*, 2010 Jan 1;15 (1):e1-2.
- Chocolatewala NM, Chaturvedi P. Role of human papilloma virus in the oralcarcinogenesis: An Indian perspective. J Cancer Res Ther., 2009; 5(2): 71 – 77.
- 42. SeemaSikka and PranavSikka. Association of Human Papilloma Virus 16 Infectionand p53 Polymorphism among Tobacco using Oral Leukoplakia Patients: AClinicopathologic and Genotypic Study. *Int J Prev Med.*, 2014; 5 (4): 430 – 438.
- 43. Hou J, Gu Y, Hou W, Wu S, Lou Y, Yang W, Zhu L, Hu Y, Sun M and Xue H. P53codon 72 polymorphism, humanpapillomavirus infection, and their interaction to oralcarcinoma susceptibility. *BMC Genetics*, 2015; 16:72 80.
- 44. Tsao SW, Tsang CM, To KF and Lo KW. The role of Epstein–Barr virus in epithelialmalignancies. J Pathol., 2015; 235: 323–333.
- 45. Tsang CM, Tsao SW. The role of Epstein Barr virus infection in the pathogenesis ofnasopharyngeal carcinoma. *VirologicaSinica*, 2015; 30(2): 3592 3595.
- 46. Whittington A, Neil AR, Hube GB. From Commensal to Pathogen: Candida albicans. Springer-Verlag Berlin Heidelberg 2014. Human Fungal Pathogens, 2nd Edition
- 47. Saigal S, Bhargava A, Mehra SK, Dakwala F. Identification of Candida albicans by using different culture medias and its association in potentially malignant andmalignant lesions. Contemporary Clinical Dentistry 2011; 2(3): 188 – 193.
- 48. Delsing CE, Bleeker-Rovers CP, van deVeerdonk FL, Tol J, van der Meer JWM,Kullberg BJ, Netea MG. Association of esophageal candidiasis and squamous cellcarcinoma. *Medical Mycology Case Reports*, 2012; 1: 5–8.
- 49. Singh SK, Gupta A, Rajan SY, Padmavathi BN, Mamatha GP, Mathur H,Bhuvaneshwari S, Soundarya S. Correlation of presence of Candida and epithelialdysplasia in oral mucosal lesions. *J ClinDiagn Res.*, 2014; 8 (10): 31 35.
- Sarkar R, Rathod GP. Clinicopathological assessment of Candida colonization of oralleukoplakia. *Indian J DermatolVenereolLeprol.*, 2014; 80 (5): 413 – 418.
- 51. Sanjaya PR, Gokul S, Patil BG, Raju R. Candida in oral pre-cancer and oral cancer. *Medical Hypotheses*, 2011; 77: 1125–1128.
- Kumar M, Singh P P, Saxena D, Singla N. Chronic Trauma As Precipitating Factor of Squamous Cell Carcinoma Of Tongue - 3 Case Reports. *Indian Journal of DentalSciences.*, 2014; 4 (6): 29 – 31.
- 53. Piemonte ED, L J P, Brunotto M. Relationship between chronic trauma of the oralmucosa, oral potentially malignant disorders and oral cancer. *J Oral Pathol Med.*, 2010; 39: 513–517
- 54. Keibel A, Singh V, Sharma MC. Inflammation, microenvironment, and the immunesystem in cancer progression. *Curr Pharm Des.*, 2009; 15: 1949–55.

- 55. Balkwill F, Mantovani A. Inflammation and cancer: back to Virchow? *Lancet*, 2001;357: 539-45.
- Landskron G, F M D, Thuwajit P, Thuwajit C, Hermoso M A. Chronic Inflammationand Cytokines in the Tumor Microenvironment. *Journal of Immunology Research*, 2014: 1 – 19.
- Morrison W B. Inflammation and Cancer: A Comparative View. J Vet Intern Med., 2012; 26: 18–31.
- Graham D Y. History of Helicobacter pylori, duodenal ulcer, gastric ulcer and gastriccancer. World J Gastroenterol., 2014; 20(18): 5191-5204.
- Wang F, Meng WB, Wang B, Qiao L. Helicobacter pyloriinduced gastricinflammation and gastric cancer. *Cancer Letters*, 2013; 345 (2): 1 – 9.
- Ding SZ, Goldberg JB, Hatakeyama M: Helicobacter pylori infection, oncogenicpathways and epigenetic mechanisms in gastric carcinogenesis. *Future Oncol.*, 2010,6:851–862.
- 61. Keisuke Matsusaka, SayakaFunata, Masashi Fukayama, Atsushi Kaneda. DNA methylation in gastric cancer, related to Helicobacter pylori and Epstein-Barr virus. *World J Gastroenterol.*, 2014 April 14; 20(14): 3916-3926
- 62. Pires F R, Ramos A B, Oliveira J B C, Tavares A S, LuzP S R, Santos T C R B. Oral squamous cell carcinoma: clinicopathologicalfeatures from 346 cases from a single OralPathology service during an 8-year period. *J Appl Oral Sci.*, 2013;21(5):460-7
- 63. NutanTyagi and Rishi Tyagi. Squamous cell carcinoma (well differentiated): A case report. *Journal of Dentistry and Oral Hygiene*, 2013; 5(4): 31-34.
- 64. MarocchioL S, Lima J, SperandioF F, CorrêaL and de Sousa S O M. Oral squamous cell carcinoma: an analysis of 1,564 casesshowing advances in early detection. *Journal* of Oral Science, 2010; 52 (2): 267-273.
- 65. Kumar V, Sindhu VA, Rathanaswamy S, *et al.* Cancers of upper gingivobuccal sulcus, hard palate and maxilla: A tertiary care centre study in North India. *National Journal of Maxillofacial Surgery*, 2013; 4(2): 202-205.

- 66. HirotaS K, Braga F P F, Penha S S, Sugaya N N, Migliari D A. Risk factors for oral squamous cell carcinoma in young and older Brazilian patients: A comparative analysis. *Med Oral Patol Oral Cir Bucal.*, 2008; 13(4):E227-31.
- 67. Panahi O, Rezaei S, Marzi M, Asghari FS. Helicobacter pylori and oral cavity inflammation. *JPCS*, 2011;2:13-5.
- 68. Fernando N, Jayakumar G, Perera N, Amarasingha I, Meedin F, Holton J. Presence of Helicobacter pylori in betel chewers and non betel chewers with and without oral cancers. *BMC Oral Health*, 2009;9:23.
- 69. Dayama A, Srivastava V, Shukla M, Singh R, Pandey M. Helicobacter pylori and oral cancer: Possible association in apreliminary case control study. *Asian Pac J Cancer Prev.*, 2011;12:1333-6.
- 70. Archana A Gupta, Supriya M Kheur, MohitKheur, Shraddha R Saner. Helicobacter pylori-possible role as biomarker for oral cancer. *Dental Hypothesis*, 2014; 5 (1): 3-6.
- 71. Ding SZ, Goldberg JB, Hatakeyama M: Helicobacter pylori infection, oncogenic pathways and epigenetic mechanisms in gastriccarcinogenesis. *Future Oncol.*, 2010, 6:851–862.
- 72. Ernst PB, Peura DA, Crowe SE: The translation of Helicobacter pylori basic research to patient care. *Gastroenterology*, 2006, 130:188–206. quiz 212–3.
- 73. Anitha G., Nagaraj M., Jayashree. Comparative Evaluation of levels of C – reactive protein and PMN in periodontitis patients related to cardiovascular disease. *JISP*, 2013, 17(3): 330 – 332
- Kumar A. C., Bhateja S. Altered CRP levels in serum of oral precancer patients in comparison with healthy controls. Int. J Oral and Max. *Pathology*, 2011, 2(4): 16 – 19.
- 75. Wang C.S., Sun C.F. C reactive Protein and Malignancy: Clinicopathological Association and Therapeutic Implication. *Chang Gung Med J.*, 2009, 32(5): 471 – 481. Conflict of Interest Statement-None Declared.
