

Available online at http://www.journalcra.com

International Journal of Current Research Vol. 7, Issue, 09, pp.20719-20725, September, 2015 INTERNATIONAL JOURNAL OF CURRENT RESEARCH

RESEARCH ARTICLE

PLATELET CONCENTRATE APPLICATION IN COMBINATION WITH BONE GRAFT IN ODONTOGENIC CYST

*Vikas Kumar, Sheela Kumar and Sameekshya Acharya

Department of Periodontology, JSS Dental College and Hospital, Mysore, Karnataka, India

ARTICLE INFO	ABSTRACT
Article History: Received 22 nd June, 2015 Received in revised form 04 th July, 2015 Accepted 25 th August, 2015 Published online 30 th September, 2015	The use of platelet concentrate in dentistry is contemporary and revolutionary for the tissue regeneration. Platelet concentrate carries cells, growth factors and some cytokines which is becoming a valuable adjunct to promote natural healing in many procedures in periodontal surgery. This is the goal in periodontal regenerative surgery that is to achieve complete wound healing and regeneration of the periodontal unit. Platelet concentrate in the form of Platelet Rich Plasma (PRP) was first to be introduced and being extensively used for regeneration. Recent development of Platelet Rich Fibrin (PRF) by Choukroun revolutionaries its use in surgical procedure because of ease of preparation and
Key words:	increase amount of platelet with active growth factors available is more than PRP. It remains
Platelet Rich Plasma (PRP), Platelet Rich Fibrin (PRF).	controversial because of its duration of growth factor release. Within last 2-3 years there are research being attempted to increase the amount of platelets in fibrin mesh by Shahram Ghannati <i>et al.</i> and increasing the fibrin polymerization to incorporate platelet for more duration by Mustafa Tunali <i>et al.</i> This article is being attempted to review past and present development of platelet concentrate and its effect in odontogenic cyst with bone graft.

Copyright © 2015 Vikas Kumar et al. This is an open access article distributed under the Creative Commons Attribution License, which permits unrestricted use, distribution, and reproduction in any medium, provided the original work is properly cited.

Citation: Vikas Kumar, Sheela Kumar and Sameekshya Acharya, 2015. "Platelet concentrate application in combination with bone graft in Odontogenic cyst", *International Journal of Current Research*, 7, (9), 20719-20725.

INTRODUCTION

There has always been a search for new materials and technologies to enhance regenerative process of human body. Utilizing the patient's own blood is a unique concept in dentistry. The healing of hard and soft tissue is mediated by a wide range of intra and extracellular events that are regulated by signaling proteins. So using those proteins or cells which releases these proteins will be ideal for regeneration and platelet is one of them. The platelet was discovered and termed by James Wright in 1880¹. It was seen that the platelets not only had haemostasis property but also had a part to play in the wound healing process. This mainly is due to the growth factors released from the platelets²⁻⁵. Growth factors are the biologically active substance that is involved in tissue repair mechanism such as chemotaxis, proliferation, angiogenesis, extracellular matrix deposition and remodelling. Alpha granules are storage units within platelets which contain prepackaged growth factors in an inactive form. The main growth factors are Platelet- derived growth factor (PDGF), vascular endothelial growth factor (VEGF), insulin like growth factors (ILGF), transforming growth factor β (TNF- β), fibroblast growth factor (FGF) and epidermal growth factor (EGF) ^{6,7}.

(Table 1) This led to the use of platelet concentrate in regenerative medicine and dentistry. Platelet concentrate are defined as autogenous products prepared through centrifugation of blood sample of the patient. Numerous techniques of autologous platelet concentrates have been developed¹⁷. The first generation incorporates the platelet rich plasma which was introduced by Marx *et al.*¹⁹ in 1998 while the second generation involves platelet rich fibrin which was discovered by Choukroun²⁰. Thus, platelet rich concentrate has been used as a method of introducing concentrate growth factors to the surgical site thereby enhancing the natural blood clot to hasten wound healing and stimulate bone regeneration.

Platelet Rich Plasma

Platelet Rich Plasma (PRP) is considered 1st generation platelet concentrate. A PRP blood clot would contain 4 percent RBC, 95 percent platelet and 1 percent WBCs compared to blood clot containing 95 percent RBC, 5 percent platelet and less than 1 percent WBCs²¹. The basic PRP protocol requires collection of blood with anticoagulant, centrifugation (either one spin or two spin) with CaCl₂ and bovine thrombin to induce polymerization of fibrin¹⁹. There are multiple variations on the major techniques used to concentrate autologous platelets from whole blood¹⁷. Even though, all involve centrifuging whole blood to concentrate platelets. These preparations varies on the basis of

^{*}Corresponding author: Vikas Kumar

Department of Periodontology, JSS Dental College and Hospital, Mysore, Karnataka, India.

- 1. Number and speed of centrifuge spin
- 2. Amount of blood required
- 3. Collection of platelets with or without leukocyte
- 4. Means of platelet activation
- 5. Type of instrument required
- 6. Use of purchased kit

methods of PRP preparation along with their advantage and disadvantage.

Thus, Dohan Ehrenfest *et al.* ³⁰ have classified these preparations into four main families of preparations depending on their cell content and fibrin architecture.

Cell	Cytokines	Function
Platelets	Platelet- derived growth factor (PDGF)	• Migration, proliferation and survival of mesenchymal cells in each stage of wound healing ⁸⁻¹⁰
		 Stimulate macrophages to synthesize and secrete TNF-α & β¹¹
		• Helps in angiogenesis ^{8,9}
	Vascular endothelial growth factor (VEGF)	• Initiate angiogenesis ^{11,12}
	Insulin like growth factors (ILGF)	• Have chemotactic effect towards osteoblasts and its proliferation ¹³
		• Enhance wound healing ¹⁴⁻¹⁶
	Transforming growth factor β (TNF- β)	• Act as paracrine growth factor and stimulate preosteoblast and formation of woven bone. ¹³
		Also stimulates angiogenesis
	Fibroblast growth factor (FGF)	Stimulates osteoblasts proliferation ¹⁵
		• Enhance wound healing with VEGF ¹⁷
	Epidermal growth factor (EGF)	• Stimulates cell proliferation (increases tensile strength of the wound) and extracellular matrix turnover ^{11,18}
		Chemotactic effect on fibroblast cells ¹¹

Table 2. Different methods of Platelet Concentrates and their method of preparation

Types	Method	Advantage/ Disadvantage
A. Cell separator ¹⁷	Used in blood banks to separate	 Separated by large complicated and expensive automated machine Large amount of blood is required (~120ml) Loss of large amount of activated platelets
B. Classical PRP	• 2 spin method	Complicated method
(Harvest smart PReP, ²⁵ Curasan, ²⁴ Ace systems, ²² Friadent-Schitze, ²⁶ Reyen, ²⁷ Plateltex ²⁸)	 Only PPP suspension is taken in 2nd spin In Curasan 2400rpm for 10 min in 1st spin and 3600rpm for 15 min in 2nd spin. 	• Provide leukocyte rich, platelet rich plasma
C. Platelet Rich in Growth Factor (PRGF) (Anitua, ²³ Nahita ²²)	• Slow speed Single spin (2000 rpmfor 7 min)	 Technically easy to prepare Leukocyte poor and platelet poor concentrate preparation
D. Platelet Rich Fibrin Matrix (PRFM) (Fibrinet PRFM ²⁵)	 2 spin method 2nd spin use CaCl₂ to form fibrin matrix 2400rpm for 10 min in 1st spin and 3600rpm for 15 min in 2nd spin 	 Lower platelet yield because of loss of platelet due to longer time of 2nd spin
E. Simplified Buffy Coat -PRP Simplified BC- PRP (Rutkowski 2008 ²⁹)	 Single high spin Use of PRP and buffy zone of platelet concentrate PRP only 3mm above and 2mm bellow the buffy coat 	 Consist of buffy zone which contains maximum leukocyte PRP zone consist of maximum amount of active platelet.

Cell	Cytokines	Function
	Serine ³³	• Primary role is to phagocytize debris, microbes and necrotic tissue to clean wound and prevent infection ³²
		Platelet and lymphocytes activation
		Antimicrobial action
	MMPs ^{33,37,38}	Cytokines activation and inactivation
		Formation of fibrin- platelet plug
		• Degrade fibrin- platelet clot and remodel the extracellular matrix which helps in release of growth factors
		Controls inflammatory response
		• Helps in PMNs migration angiogenesis, re-epithelization and tissue remodelling. ^{37,38}

The variations in PRP preparations result in compounds with significantly dissimilar growth factor and platelet concentration as well as biomechanical properties of the matrix. Specific protocols and automated systems for preparing PRP have been developed and commercialized. These include Ace,²² Anitua,²³ Nahita,²² Curasan,²⁴ PCCS,²⁵ Harvest Smart PReP,²⁵ Vivostat,²⁵Friadent-Schitze,²⁶ Reyen,²⁷ Fibrinet PRFM,²⁵ Plateltex²⁸ and they all give products which are slightly differs histologically. Thus the Table 2 summarizes the different

- 1. Pure platelet-rich plasma (P-PRP)
- 2. Leukocyte and platelet-rich plasma (L-PRP)
- 3. Pure platelet-rich fibrin (P-PRF)
- 4. Leukocyte and platelet-rich fibrin (L-PRF)

These are liquid platelet concentrate suspensions (before activation), whereas, solid platelet with strong fibrin architecture are termed Platelet Rich Fibrin (PRF). Presence of leukocyte was considered important to classify platelet concentrate because it have key role in wound healing.³¹⁻³⁶ The

PMNs are first to migrate towards wound site and have important role in clearing wound. It also releases some proteinases, such as Serine and Metalloproteinase (MMP),³³ which have critical role in wound healing (Table 3).

Platelet Rich Fibrin

PRF is considered 2nd generation platelet concentrate developed in France by Choukroun *et al.*^{8,20} in 2001. It consists of platelets, cytokines and fibrin matrix. Unlike PRP this technique does not require anticoagulants, bovine thrombin and other gelifying agent. The PRF clot is yielded by a natural polymerization process during centrifugation and its natural fibrin structure seems responsible for a slow release of growth factor, matrix glycoproteins during \geq 7 days.³⁹ The fibrin meshwork in PRF is flexible, elastic and very strong. Whereas in PRP there are bilateral junctions that doesn't honor the cytokine enmeshment and cellular migration. This is an advantage over PRP where active growth factor secretion is initiated as soon as clotting process begins. Within 10 minutes after clotting more than 95 percent of presynthesized growth factors are released within 1 hour.⁴⁰ That's why it is considered to use these preparations within 10 minutes of clot initiation in both PRP and PRF. PRF has many other advantages over PRP like there is no use of bovine thrombin and anticoagulant hence no antibody reaction which may result in life threatening coagulopathies in some individuals. It is simplified because there is no biochemical handling required and doesn't require specific instrumentation as that in PRP, so it is cost effective. More efficient cell migration and proliferation is seen in PRF because of its fibrin mesh⁴¹.

PRF is prepared by drawing 10 ml blood and placing it into the test tube, then centrifuged immediately for 12 min at 2700 rpm (Some authors have used 3000 rpm for 10 min).⁸ Platelet coming in contact with glass test tube will activate fibrin polymerization. Later it was found that it incorporates some leukocytes with platelets and considered L-PRF according to Dohan et al. classification.³⁰ Recently, advances in L-PRF method of preparation resulted in Titanium- Platelet Rich Fibrin (T-PRF), Advanced- Platelet Rich Fibrin (A-PRF) and Injectable- Platelet Rich Fibrin (I-PRF). Mustafa Tunali et al. (2013) used titanium coated glass test tube instead of glass test tube. Centrifugation cycle and duration was similar to the L-PRF and he found fibrin formed was more tightly woven than L-PRF. He postulated that the T-PRF may last longer and release growth factors slowly.⁴² Shahram Ghannati et al. (2014) and used 1500 rpm for 14 min instead of 2700 rpm for 12 min and he found even distribution of platelet in fibrin clot with excess of leukocyte in comparison to L-PRF. He termed it Advanced PRF.43 Recently, Choukroun and Antoine Blomart (2014) introduced I-PRF similar to injectable PRP and being marketed by Process For PRF®. They used 700 rpm for 3 min and it allows polymerization of fibrin after centrifugation, so it can be easily mixed with bone graft (form fibrin matrix incorporated with bone graft). This will help in carrying the bone graft to defect site.

Clinical Application of L-PRF

L-PRF are applicable in accelerating the healing in sinus lift procedures, socket preservation, ridge augmentation, infrabony

or osseous defect, jaw reconstruction and soft tissue procedures like root coverage procedure, gingival graft and subepithelial graft. Many studies have been done to reconstruct osseous defect with L-PRF, without bone graft.⁴⁴⁻⁴⁶ Kleinheinz et al.⁴⁷ (2003) compared the effects of Platelet concentrate on osteoblasts and endothelial cells and found out that the activation of endothelial cells leads to increased angiogenesis and thus indirectly to increased osteogenesis. It is questionable, in large osseous defect like cystic defect, socket preservation and sinus lift, that if an increased concentration of thrombocyte-associated factors will eventually lead to improved bone regeneration or shorten the healing period.⁴⁸ So, in these conditions bone graft can be added. Many previous studies have shown clinical success in bone formation with the use of L-PRF and bone grafts material separately. So, the use of L-PRF with bone graft can give added effect of both. In present case report an innovative idea of combination of L-PRF membrane with beta-tricalcium phosphate (β -TCP) was used.

Case Report

A 25 year old male visited the Department of Prosthodontics, JSS Dental College and Hospital with the chief complaint of broken fixed partial denture since 6 month. He had history of using fixed partial denture for 8 years. No relevant medical history was noted. On clinical examination maxillary right central incisor 11 was missing with history of trauma 8 years back. Maxillary left central incisor 21 was root canal treated with fractured crown. Duration of fractured crown was 6 month. On routine radiographic examination, a round radiolucency with radiopaque margin was seen in relation to 21 (Fig.1). Provisional diagnosis of residual periapical cyst was made and referred to Department of Conservative Dentistry. Re-endodontic therapy was planned. After re-endodontic treatment patient was referred to Department of Periodontology for surgery.

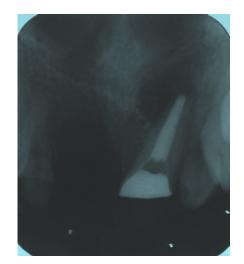

Fig. 1. Note the radiolucent area at the apices with a diameter of larger than 0.8 cm

After phase I therapy and complete blood examination patient was prepared for surgical treatment. Infra-orbital Nerve and Nasopalatine Nerve block was given with 2% Lidocaine with 1:80000 adrenaline local anesthesia (0.9ml and 0.5ml respectively). Full thickness flap was raised with two vertical

relieving incisions from right lateral incisor to left canine. On reflection it was seen that 0.5 to 0.8 mm cystic defect was present at the mesial surface of apical third of 21, suggestive of a lateral periodontal cyst. The area was thoroughly debrided and curettage done. Defect was filled with β -TCP bone graft (Septodont RTR cone®) and L-PRF membrane was placed over it. Flap was approximated with interrupted non-resorbable 4-0 silk suture and post-operative instructions were given. Patient was prescribed amoxicillin 500mg + clavulanic acid 125mg prophylactic antibiotic bid for 5 days and diclofenac sodium analgesic for 5 days. Patient was recalled after 1 week for suture removal and surgical healing was found to be satisfactory. Case was followed up at 6 (Fig.2) and 9 month (Fig.3) which showed adequate bone fill in intra oral periapical radiograph.

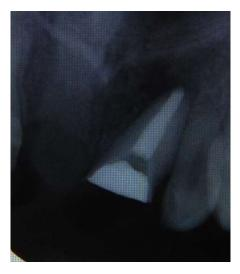

Fig. 2. After 6 month

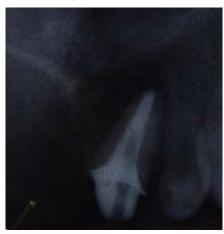

Fig. 3. After 9 month

DISCUSSION

Lateral periodontal cyst is an uncommon lesion of the oral cavity. It is an intraosseous (central) cyst, associated generally with root of vital tooth but the history of endodontic treatment in present case restricted to assess vitality. The lateral periodontal cyst occurs particularly between 5th through 7th decades, with an average of 54 years and it is uncommon in 2nd decade. Clinically it presents with no signs or symptoms as was in this case.^{49,50} Correct diagnosis is of paramount importance,

since misdiagnosis may lead to extraction of teeth. Recent year's use of PRF in dentistry sifted from repair to regenerative potential. Chang *et al* found out that PRF enhances the expression phosphorylated extracellular signal- regulated protein kinase (p-ERK), osteoprotegerin (OPG) and alkaline phosphate (ALP), which may enhances the expression of periodontal bone regeneration.^{51,52} He also found beneficial effect of PRF in infrabony pocket on clinical and radiographic evaluation which was similar to the result obtained by Pradeep *et al.*⁴⁶

Lee *et al.* compared autogenous grafts with autogenous grafts plus PRF for sinus lifting operations. In the histomorphometric examination, the amount of the bone in autogenous graft /PRF combination group was more than in the group treated with autogenous bone grafts alone. In this situation author found that PRF activates the protein structure in the autogenous grafts and osteoblasts tended to adhere on to the bone graft which indicates its own osteoinductive effect.⁵³ So if used with the bone graft substitutes will provide beneficial results. A clinical study was done by Pradeep *et al.* with Hydroxyapatite bone graft substitute and PRF in angular bone defect and found good result.⁵⁴

Tricalcium phosphate as a bone graft substitute has been evaluated at length in many studies.⁵⁵ It binds to bone by means of mechanical anchorage with no formation of intermediate apatite layer. B-TCP material is slowly resorbed and replaced by natural bone which is facilitated by its porous structure. Bioresorption of β -TCP granules occurs due to chemical dissolution in biological fluids and cellular degradation.56 Solubilization is induced by mesenchymal cells, which are also actively involved in the degradation process. Studies have shown the capability of osteoblastic cells, fibroblasts, and osteoclasts degrade β-TCP ceramic material. to Monocyte/macrophage participation is also well documented in vivo as well as in vitro.³

Histologic studies by Artzi Z *et al* have shown that β -TCP particles are resorbed in 12-24 months and replaced with the newly generated bone within 36 months.⁵⁸ This shows markedly slow resorption as required for the alloplast but it has $1/20^{\text{th}}$ compressive strength of the cortical bone, so little swift transition to bone will be ideal with this bone graft. Similarly Wiltfang *et al.* compared the graft materials with Platelet concentrate in pigs and they observed β -TCP particles remained in the bone defects at 12th week in the prepared cavities with β -TCP alone but not in β -TCP with platelet concentrate.⁵⁹ It is thought that PRF accelerates the healing effect by keeping the particles of β -TCP together via its adhesive property and fastening the resorption process of graft substitute by cytokine like action on fibroblast and other cells.⁵⁹ As a result, it can be stated that PRF increases the transformation of β -TCP particles into bone.

Similarly Yazawa *et al.* studied Platelet concentrate, β – TCP and fibrin adhesive in rabbits and they concluded that the use of Platelet concentrate with synthetic graft materials is successful.⁶⁰ Kim *et al* found more rapid healing of PRF mixed with β –TCP in sinus lift and bone defect of study model than recombinant human bone morphogenic protein 2 mixed with

 β -TCP or β -TCP alone.⁶¹ Similar result was found by Jaylakshmi *et al* when same combination was used in periapical bone defect. Del Fabbro *et al*. concluded from their study that the combined use of PRF with graft materials in bone defects contributes to wound healing.⁶³

Conclusion

Adding PRF to β -TCP was considered to reduce the time required to promote graft consolidation, maturation, and improved trabecular bone density. So, combined use of PRF and β -TCP for bone healing is a potential treatment alternative for faster healing than using these biomaterials alone. In future the use of injectable PRF with bone graft would facilitate a better alternative for carrying of bone graft and hasten wound healing procedure.

REFERENCES

- 1. Kuter DJ. The physiology of platelet production. *Stem Cells*, 1996; 14 Suppl 1:88-101.
- Wagner DD, Burger PC. Platelets in inflammation and thrombosis. Arterioscler Thromb Vasc Biol., 2003; 23:2131–2137.
- Movat HZ, Weiser WJ, Glynn MF, Mustard JF. Platelet phagocytosis and aggregation. J Cell Biol., 1965; 27:531– 543.
- Weyrich AS, Zimmerman GA. Platelets: signaling cells in the immune continuum. *Trends Immunol.*, 2004;25:489– 495
- Diacovo TG, Puri KD, Warnock RA, Springer TA, von Andrian UH. Platelet-mediated lymphocyte delivery to high endothelial venules. *Science*, 1996;273:252–255.
- Parise LV, Smyth SS, Shet AS, Coller BS. Platelet morphology, bicohemistry and function. In: Lichtman MA, Beutler E, Kipps TJ, Seilgsohn U, Kaushansky K, Prchal JT, eds. Williams Hematology. 7th ed. New York: McGraw-Hill; 2006: 843–846.
- Harrison P, Cramer EM. Platelet alpha-granules. Blood Rev. 1993;7:52–62
- Dohan DM, Choukroun J, Diss A, *et al.* Platelet-rich fibrin (PRF): a second-generation platelet concentrate. Part I and II: plateletrelated biologic features. *Oral Surg Oral Med Oral Pathol Oral Radiol Endod.*, 2006;101:e37–50.
- Rosenkranz S, Kazlauskas A. Evidence for distinct signaling properties and biological responses induced by the PDGF receptor alpha and beta subtypes. Growth Factors. 1999;16:201–216
- 10. Lucarelli E, Beccheroni A, Donati D, *et al.* Plateletderivedgrowth factors enhance proliferation of human stromal stem cells. *Biomaterials*, 2003;24:3095–3100.
- 11. Barrientos S, Stojadinovic O, Golinko MS, Brem H, Tomic- Canic M. Growth factors and cytokines in wound healing. *Wound Repair Regen.*, 2008;16:585–601.
- Bao P, Kodra A, Tomic-Canic M, Golinko MS, Ehrlich HP, Brem H. The role of vascular endothelial growth factor in wound healing. *J Surg Res.*, 2009;153:347–358.
- 13. Intini G. The use of platelet-rich plasma in bone reconstruction therapy. *Biomaterials*, 2009; 30:4956–4966.
- 14. Schmidmaier G, Wildemann B, Ostapowicz D, et al. Longterm effects of local growth factor (IGF-I and TGF-

beta 1) treatment on fracture healing. A safety study for using growth factors. *J Orthop Res.*, 2004;22:514–519.

- 15. Kobayashi K, Agrawal K, Jackson IT, Vega JB. The effect of insulin-like growth factor 1 on craniofacial bone healing. *Plast Reconstr Surg.*, 1996;97:1129–1135.
- 16. Meinel L, Zoidis E, Zapf J, *et al.* Localized insulin-like growth factor I delivery to enhance new bone formation. *Bone*, 2003;33: 660–672
- 17. Vicki L. Davis, Alaeddin B. Abukabda, Nicholas M. Radio, Paula A. Witt-Enderby, William P. Clafshenkel, J. Vito Cairone, James L. Rutkowski. Platelet-Rich Preparations to Improve Healing. Part I and II: Workable Options for Every Size Practice. J Oral Implantol., 2014: 40(4);500-521
- Berlanga-Acosta J, Gavilondo-Cowley J, Lopez-Saura P, et al. Epidermal growth factor in clinical practice - a review of its biological actions, clinical indications and safety implications. Int Wound J., 2009;6:331–346.
- 19. Marx RE, Carlson ER, Eichstaedt RM, Schimmele SR, Strauss JE, Georgeff KR. Platelet-rich plasma: Growth factor enhancement for bone grafts. *Oral Surg Oral Med Oral Pathol Oral Radiol Endod.*, 1998;85:638-46.
- 20. Choukroun J, Adda F, Schoeffler C, Vervelle A. Une opportunité en paro-implantologie: Le PRF. Implantodontie 2001;42:55-62.
- 21. Nevins M, Giannobile WV, McGuire MK, Kao RT, Mellonig JT, Hinrichs JE, *et al.* Platelet-derived growth factor stimulates bone fill and rate of attachment level gain: Results of a large multicenter randomized controlled trial. *J Periodontal*, 2005;76:2205-15.
- 22. Tamimi FM, Montalvo S, Tresguerres I, Blanco Jerez L. A comparative study of 2 methods for obtaining platelet-rich plasma. J Oral Maxillofac Surg., 2007;65:1084–1093
- 23. Anitua E. The use of plasma-rich growth factors (PRGF) in oral surgery. *Pract Proced Aesthet Dent*, 2001;13:487–493.
- 24. Weibrich G, Kleis WKG, Hafner G, Hitzler WE, Wagner W. Comparison of platelet, leukocyte, and growth factor levels in point-of-care platelet-enriched plasma, prepared using a modified Curasan kit, with preparations received from a local blood bank. *Clin Oral Implants Res.*, 2003; 14:357–362.
- 25. Leitner GC, Gruber R, Neumuller J, *et al.* Platelet content and growth factor release in platelet-rich plasma: A comparison of four different systems. *Vox Sang.*, 2006; 91:135–139
- 26. Weibrich G, Kleis WKG, Buch R, Hitzler WE, Hafner G. The Harvest Smart PRePTM system versus the Friadent-Schutze plateletrich plasma kit. *Clin Oral Implants Res.*, 2003;14:233–239.
- 27. Mazzucco L, Balbo V, Cattana E, Guaschino R, Borzini P. Not every PRP-gel is born equal. Evaluation of growth factor availability for tissues through four PRP-gel preparations: Fibrinet, RegenPRP-Kit, Plateltex and one manual procedure. *Vox Sang.*, 2009;97(2):110-8.
- 28. Mazzucco L, Balbo V, Cattana E, Borzini P. Platelet-rich plasma and platelet gel preparation using Plateltex. *Vox Sang.*, 2008; 94:202–208.
- 29. Rutkowski JL, Thomas JM, Bering CL, *et al.* Analysis of a rapid, simple, and inexpensive technique used to obtain plateletrich plasma for use in clinical practice. *J Oral Implantol.*, 2008;34:25–33.

- 30. David M. Dohan Ehrenfest, Gilberto Sammartino, Jamil Awad Shibli, Hom-Lay Wang, De-Rong Zou, Jean-Pierre Bernard. Guidelines for the publication of articles related to platelet concentrates (Platelet-Rich Plasma - PRP, or Platelet-Rich Fibrin - PRF): the international classification of the POSEIDO. POSEIDO. 2013;1(1):17-27
- Martin P, Leibovich SJ. Inflammatory cells during wound repair: the good, the bad and the ugly. *Trends Cell Biol.*, 2005;15: 599–607.
- Tsirogianni AK, Moutsopoulos NM, Moutsopoulos HM. Wound healing: immunological aspects. *Injury*, 2006; 37(suppl 1): S5–12.
- Barrick B, Campbell EJ, Owen CA. Leukocyte proteinases in wound healing: roles in physiologic and pathologic processes. Wound Repair Regen., 1999;7:410–422
- Lingen MW. Role of leukocytes and endothelial cells in the development of angiogenesis in inflammation and wound healing. *Arch Pathol Lab Med.*, 2001;125:67–71
- 35. Adamson R. Role of macrophages in normal wound healing: an overview. *J Wound Care*, 2009;18:349–351.
- Eming SA, Hammerschmidt M, Krieg T, Roers A. Interrelation of immunity and tissue repair or regeneration. *Semin Cell Dev Biol.*, 2009;20:517–527
- Schultz GS, Wysocki A. Interactions between extracellular matrix and growth factors in wound healing. *Wound Repair Regen.*, 2009;17:153–162.
- Pape H-C, Marcucio R, Humphrey C, Colnot C, Knobe M, Harvey EJ. Trauma-induced inflammation and fracture healing. *J Orthop Trauma.*, 2010;24:522–525.
- Lindeboom JA, Mathura KR, Aartman IH, Kroon FH, Milstein DM, Ince C. Influence of the application of platelet-enriched plasma in oral mucosal wound healing. *Clin Oral Implants Res.*, 2007;18(1):133-9.
- Palwinder Kaur, Puneet, Varun Dahiya. Platelet-Rich Plasma: A Novel Bioengineering Concept. Trends Biomater. Artif. Organs., 2011; 25(2), 86-90
- 41. Toffler M, Toscano N, Holtzclaw D, Corso MD, Dohan Ehrenfest DM. Introducing Choukroun's platelet rich fibrin (PRF) to the reconstructive surgery milieu. J Implant Adv Clin Dent 2009;1:21-30.
- 42. Tunalı M, Özdemir H, Küçükodacı Z, Akman S, Fıratlı E. In vivo evaluation of titanium-prepared platelet-rich fibrin (T-PRF): a new platelet concentrate. *Br J Oral Maxillofac Surg.*, 2013 Jul;51(5):438-43
- 43. Shahram Ghanaati, Patrick Booms, Anna Orlowska, Alica Kubesch Jonas Lorenz, Jim Rutkowski, Constantin Landes, Robert Sader, CJ Kirkpatrick, Joseph Choukroun. Advanced Platelet-Rich Fibrin: A New Concept for Cell-Based Tissue Engineering by Means of Inflammatory Cells. J Oral Implantol., 2014; 40(6):679-689
- Cieslik-Bielecka A, Bielecki T, Gazdzik TS, Cieslik T, Szczepanski T. Improved treatment of mandibular odontogenic cysts with platelet-rich gel. Oral Surg Oral Med Oral Pathol Oral Radiol Endod., 2008;105:423–429.
- 45. Rutkowski JL, Fennell JW, Kern JC, Madison DE, Johnson DA. Inhibition of alveolar osteitis in mandibular tooth extraction sites using platelet-rich plasma. *J Oral Implantol.*, 2007;33:116–121.
- 46. Pradeep AR, Rao NS, Agarwal E, Bajaj P, Kumari M, Naik SB. Comparative evaluation of autologous platelet-rich fibrin and platelet-rich plasma in the treatment of 3-wall

intrabony defects in chronic periodontitis: A randomized controlled clinical trial. *J Periodontol.*, 2012;83:1499-507.

- 47. Kleinheinz J, Nabbe B, Wiesmann HP, Joos U (2003) Vergleichende Analyse zur Auswirkung von PRP auf Osteoblasten und Endothelzellen
- 48. Kitoh H, Kitakoji T, Tsuchiya H, *et al.* Transplantation of marrow-derived mesenchymal stem cells and platelet-rich plasma during distraction osteogenesis–a preliminary result of three cases. *Bone*, 2004;35:892–898.
- 49. Kerezoudis NP, Donta-Bakoyianni C, Siskos G. The lateral periodontal cyst: aetiology, clinical significance and diagnosis. *Endod Dent Traumatol.*, 2000 Aug;16(4):144-50.
- Suleyman Emre Meseli, Omer Birkan Agrali, Onder Peker, Leyla Kuru. Treatment of lateral periodontal cyst with guided tissue regeneration. *Eur J Dent*, 2014 Jul-Sep; 8(3): 419–423.
- 51. Chang YC, Zhao JH. Effects of platelet-rich fibrin on human periodontal ligament fibroblasts and application for periodontal infrabony defects. *Aust Dent J.*, 2011;56:365-71.
- 52. Chang IC, Tsai CH, Chang YC. Platelet-rich fibrin modulates the expression of extracellular signal-regulated protein kinase and osteoprotegerin in human osteoblasts. *J Biomed Mater Res.*, A 2010;95:327-32.
- 53. Lee HJ, Choi BH, Jung JH, Zhu SJ, Lee SH, Huh JY, You TM, Li J. Maxillary sinus floor augmentation using autogenous bone grafts and platelet-enriched fibrin glue with simultaneous implant placement. *Oral Surg Oral Med Oral Pathol Oral Radiol Endod.*, 2007;103(3):329-33.
- 54. Pradeep AR, Bajaj P, Rao NS, Agarwal E, Naik SB. Platelet-Rich Fibrin combined with a porous hydroxyapatite graft for the treatment of three-wall intrabony defects in chronic periodontitis: A randomized controlled clinical trial. *J Periodontol.*, 2012: DOI: 10.1902/jop.2012.110722
- 55. Chawla K, Lamba AK, Faraz F, Tandon S. Evaluation of βtricalcium phosphate in human infrabony periodontal osseous defects: a clinical study. *Quintessence Int.*, 2011 Apr;42(4):291-300.
- 56. Giannoudis PV, Dinopoulos H, Tsiridis E. Bone substitutes: an update. *Injury*, 2005; 36(3):20-7.
- 57. Walsh WR, Langdown AJ, Auld JW, Stephens P, Yu Y, Vizesi F, Bruce WJ, Pounder N. Effect of low intensity pulsed ultrasound on healing of an ulna defect filled with a bone graft substitute. *J Biomed Mater Res B Appl Biomater.*, 2008;86(1):74-81.
- 58. Artzi Z, Weinreb M, Givol N, Rohrer MD, Nemcovsky CE, Prasad HS, Tal H. Biomaterial resorption rate and healing site morphology of inorganic bovine bone and betatricalcium phosphate in the canine: a 24-month longitudinal histologic study and morphometric analysis. *Int J Oral Maxillofac Implants*, 2004;19(3):357-68.
- 59. Wiltfang J, Kloss FR, Kessler P, Nkenke E, Schulze-Mosgau S, Zimmermann R, Schlegel KA. Effects of platelet-rich plasma on bone healing in combination with autogenous bone and bone substitutes in critical-size defects. *Clin Oral Implants Res.*, 2004;15(2):187-93
- 60. Yazawa M, Ogata H, Kimura A, Nakajima T, Mori T, Watanabe N. Basic studies on the bone formation ability by

platelet rich plasma in rabbits. J. Craniofac Surg., 2004;15(3):439-46.

- 61. Kim BJ, Kwon TK, Baek HS, Hwang DS, Kim CH, Chung IK, et al. A comparative study of the effectiveness of sinus bone grafting with recombinant human bone morphogenetic protein 2-coated tricalcium phosphate and platelet-rich fibrin-mixed tricalcium phosphate in rabbits. Oral Surg Oral Med Oral Pathol Oral Radiol Endod., 2012;113:583–592.
- 62. Jayalakshmi KB, Agarwal S, Singh MP, Vishwanath BT, Krishna A, Agrawal R. Platelet Rich Fibrin with Beta-Tricalcium Phosphate-A noval approach for bone augmentation in chronic periapical lesion: A case report. *Case Rep Dent*, 2012;2012:902858.
- 63. Del Fabbro M, Bortolin M, Taschieri S, Weinstein R. Is platelet concentrate advantageous for the surgical treatment of periodontal diseases? A systematic review and meta-analysis. *J Periodontol.*, 2011;82(8):1100-11.
